

Original article

^{177}Lu -DOTATATE Peptide Receptor Radionuclide Therapy in Metastatic or Advanced and Inoperable Primary Neuroendocrine Tumors of Rare Sites

Pradeep Thapa, Rahul Parghane, Sandip Basu

Radiation Medicine Centre, Bhabha Atomic Research Centre, Tata Memorial Hospital Annexe, Mumbai, Maharashtra, India

Abstract

The present study aimed at exploring the patient and imaging characteristics of primary neuroendocrine tumors (NETs) of rare sites who presented with metastatic and/or advanced inoperable stages and therefore was considered for peptide receptor radionuclide therapy (PRRT) with ^{177}Lu -DOTATATE. A retrospective analysis was undertaken of these patients focusing on the aforementioned aspects. All patients underwent dual-tracer molecular functional imaging with somatostatin receptor (SSTR)-based imaging (with either $^{99\text{m}}\text{Tc}$ -HYNIC-TOC or ^{68}Ga -DOTATATE) and ^{18}F fluorine fludeoxyglucose positron emission tomography-computed tomography as the pretherapy assessment. Based on the qualitative uptake of tracer in SSTR imaging, the lesions were divided into four categories Grade 0–III. The response was assessed post-PRRT by three parameters: (i) symptomatic response, (ii) biochemical response (serum tumor marker), and (iii) objective imaging response. The response profiles under each of these scales were assessed utilizing predefined criteria (detailed in methods). The overall response classification into partial response, stable disease, and progressive disease was done based on documentation of similar scale/category of at least two parameters among the triple parametric assessment. A total of nine patients (7 males, 2 females; age range: 33–59 years) with rare site primary NET were found: The primary sites included ureter ($n = 1$), sacrococcygeal ($n = 1$), esophagus ($n = 1$), thymus ($n = 3$), and mediastinum ($n = 3$). Treatment response assessment was undertaken in eight patients who received more than 2 cycles of PRRT with ^{177}Lu -DOTATATE. In this response assessment group ($n = 8$), the patients received 2–5 cycles and follow-up duration ranged from 5 to 48 months. Symptomatic responses and better quality of life were observed in 4/8 (50%) patients, stable symptomatic disease in 3/8 (37.5%), and progression in 1/8 patients (12.5%). Biochemically, partial response was seen in 3/8 (37.5%), stable values was seen in 3/8 (37.5%), and progression of tumor marker was seen in 2/8 (25%) patients. Morphologically, partial response was seen in 2/8 (25%), stable disease in 5/8 (62.5%), and progressive disease in 1/8 (12.5%) patients. On overall assessment, 2/8 patients (25%) demonstrated partial response, 4/8 stable disease (50%), and 2/8 progressive disease (25%) at the time of assessment. As per the RECIST 1.1, seven patients had stable disease and one patient had progressive disease. No specific correlation could be obtained between dual-tracer molecular imaging features and the response likely due to small population of the study group. Overall, there was evidence of excellent disease stabilization, and symptom palliation with ^{177}Lu -DOTATATE PRRT was documented in these advanced or metastatic NETs of various rare sites.

Keywords: ^{177}Lu -DOTATATE, neuroendocrine tumor, peptide receptor radionuclide therapy

Introduction

Neuroendocrine tumors (NETs) are a heterogeneous group of malignancies and include different terminologies

This is an open access article distributed under the terms of the Creative Commons Attribution-NonCommercial-ShareAlike 3.0 License, which allows others to remix, tweak, and build upon the work non-commercially, as long as the author is credited and the new creations are licensed under the identical terms.

For reprints contact: reprints@medknow.com

How to cite this article: Thapa P, Parghane R, Basu S. ^{177}Lu -DOTATATE peptide receptor radionuclide therapy in metastatic or advanced and inoperable primary neuroendocrine tumors of rare sites. *World J Nucl Med* 2017;16:223-8.

Address for correspondence:

Dr. Sandip Basu, Radiation Medicine Centre, Bhabha Atomic Research Centre, Tata Memorial Hospital Annexe, Jeebai Wadia Road, Parel, Mumbai - 400 012, Maharashtra, India.
E-mail: drsanb@yahoo.com

Access this article online

Quick Response Code:



Website:
www.wjnm.org

DOI:
10.4103/1450-1147.207283

such as carcinoid tumors, noncarcinoid tumors, gastroenteropancreatic (GEP) tumors, vasoactive intestinal peptide-producing tumors, ganglioneuromas, small-cell lung cancers, and Merkel cell tumors.^[1,2] These tumors either may present with functional or nonfunctional or may be familial associated with other tumors or neoplasms of endocrine system or sporadic.^[1,2] The diagnoses of NETs are usually difficult and late due to nonspecificity of symptoms (such as abdominal pain and diarrhea), slow growth of tumor, and various anatomical locations of primary. The therapeutic options depend on site, size, and stage of the disease, with surgery being the treatment of choice, when it is feasible. Depending on the histopathological subtypes, sites of disease involvement, molecular imaging parameters, there have been attempts toward the development of personalized model and decision-making.^[3-6] Tumors with high fludeoxyglucose (FDG) uptake tend to be more clinically aggressive. NETs when show strong affinity for FDG, the corresponding level of uptake in somatostatin receptor (SSTR)-based imaging tends to be low or absent, and conversely, when uptake is high with a radiolabeled SSTR imaging, FDG activity in the tumor tends to be low or absent.^[7-10] Most of our clinical experience of peptide receptor radionuclide therapy (PRRT) has mostly been employed in NETs of the pancreas and gastrointestinal tract (GEP-NET) and lung. In this study, we analyzed the characteristics, imaging parameters, and response profile of patients with NET of uncommon sites, who have undergone PRRT at our center.

Materials and Methods

This was a retrospective audit of patients with histologically proven primary NET of rare sites and was treated with ¹⁷⁷Lu-DOTATATE. Inclusion criteria for the study were patients with histopathologically confirmed NET and inoperable or metastatic tumors referred for PRRT with ¹⁷⁷Lu-DOTATATE and were positive on SSTR imaging.

Based on the qualitative uptake of tracer in SSTR imaging (with either ^{99m}Tc-HYNIC-TOC or ⁶⁸Ga-DOTATATE), the lesions were divided into four categories: Grade 0: No uptake, Grade I: Uptake less than liver but more than background, Grade II: Uptake equal to liver, Grade III: Uptake more than liver [Table 1a].

The patients also underwent positron emission tomography-computed tomography (PET-CT) imaging with ¹⁸fluorine-FDG (¹⁸F-FDG) for characterization of lesions in comparison with SSTR imaging as to whether the lesions are concordant (positive in both imaging) and discordant (positive on SSTR imaging and negative on

¹⁸F-FDG PET-CT) and whether these divisions had any impact in response outcome.

The PRRT with ¹⁷⁷Lu-DOTATATE was delivered following standardized protocol (150–200 mCi per cycle) at 3 monthly intervals up to 5 cycles.

Response evaluation

Response was assessed post-PRRT (minimum post 2 and maximum post 5 cycles of PRRT) under three headings – clinical/symptomatic response (subjective response), radiological/objective imaging response (¹⁸F-FDG PET and SSTR imaging), and biochemical response (tumor marker). The time elapsed at the time of analysis ranged from 5 to 48 months following first PRRT cycle.

Scales or parameters of assessment and definition of categories in each individual parameter

For symptomatic response, complete response was defined as those where there was complete resolution of symptoms, partial symptomatic response when there was more than 25% resolution of symptoms compared to the baseline, stable symptomatic disease was defined as similar or <25% resolution of the symptoms and no new symptoms (for asymptomatic patient, this was defined as maintenance of asymptomatic status), and progressive symptomatic disease was defined as any appearance of new symptoms.

For biochemical response, partial biochemical response was defined as reduction of serum tumor marker more than 25% compared to baseline, stable disease as similar or any change of marker level within 25% of the baseline, and progressive disease as more than 25% increase in serum tumor marker level compared to the baseline.

For scan/imaging response, partial scan response was defined as more than 25% decrease in tracer uptake and/or reduction in number of lesions, stable disease as similar or any change within 25% of the baseline study, and progressive disease as more than 25% increase in either tracer uptake and/or increase in number of lesions. The uptake/activity was estimated using maximum standardized uptake value (SUVmax) and change in SUVmax expressed as percentage wherever available.

Overall response categories

Based on the aforementioned response category documentation in three individual parameters, the overall response was classified into partial response, stable disease, and progressive disease based on whether

there was documentation of similar scale/category in at least two parameters among the three (i.e., symptomatic, biochemical, and imaging response).

Observations and Results

The study population included nine patients (7 males, 2 females) with age ranging from 33 to 59 years [Table 1a], referred to our institute for PRRT. On the basis of site of primary lesions: 3 had thymic NET, 3 had mediastinal NET, and 1 each had ureteric, esophageal, and sacral NET, respectively [Table 1a and b]. Treatment response assessment was undertaken in eight patients who received more than 2 cycles of PRRT with ¹⁷⁷Lu-DOTATATE [Figures 1-4]. The imaging characteristics and the response in each individual patient are tabulated in Table 2. At the time of analysis, the patients received 1–5 cycles (5 cycles: 1 patient, 4 cycles: 3 patients, 3 and 2 cycles: 2 patients in each category, and 1 cycle: 1 patient) and follow-up duration ranged from 9 to 48 months (except for one patient with single cycle, who had received the same around 1 month before and was not included in the response assessment).

Symptomatic responses and better quality of life (complete response in two patients and partial response in two patients) were observed in 4 out of 8 (50%) patients, and stable symptomatic disease was observed in 3 out of 8 (37.5%) patients. Symptomatic progression was noted in 1 of 8 patients (12.5%) [Table 3].

Biochemically, partial response was seen in 3 of 8 (37.5%) patients, stable values was in 3 of 8 (37.5%), and progression of tumor marker was seen in 2 of 8 patients (25%) [Table 3].

Morphologically, partial response was seen in 2 of 8 (25%), stable disease in 5 of 8 (62.5%), and progressive disease in 1 of 8 (12.5%) [Table 3].

On overall assessment by the predefined criteria as assessed by each individual parameter, 2 of

Table 1a: Patient and lesion characteristics

| Characteristics | Values |
|-------------------------------|--------|
| Age distribution (years) | 33-59 |
| Sex | |
| Male:female | 7:2 |
| Site of primary | |
| Thymus | 3 |
| Mediastinum | 3 |
| Ureter | 1 |
| Esophagus | 1 |
| Sacral NET | 1 |
| Grade of HYNIC/gallium uptake | |
| Grade 0 (no uptake) | 0 |
| Grade I (less than liver) | 0 |
| Grade II (equal to liver) | 5 |
| Grade III (more than liver) | 5 |

NET: Neuroendocrine tumor

Table 1b: Patient and lesion specific histopathological characteristics

| Patient | Site | Histopathological characteristics |
|-----------|-------------|-------------------------------------|
| Case I | Ureter | Neuroendocrine carcinoma Mib1: 1.5% |
| Case II | Esophagus | Intermediate grade NET Mib1: 7% |
| Case III | Mediastinum | Atypical carcinoid |
| Case IV | Thymus | Thymic carcinoid |
| Case V | Sacrum | NET |
| Case VI | Thymus | Atypical carcinoid |
| Case VII | Thymus | Typical carcinoid |
| Case VIII | Mediastinum | NET |
| Case IX | Mediastinum | NET (Mib1: 8-10%) |

NET: Neuroendocrine tumor

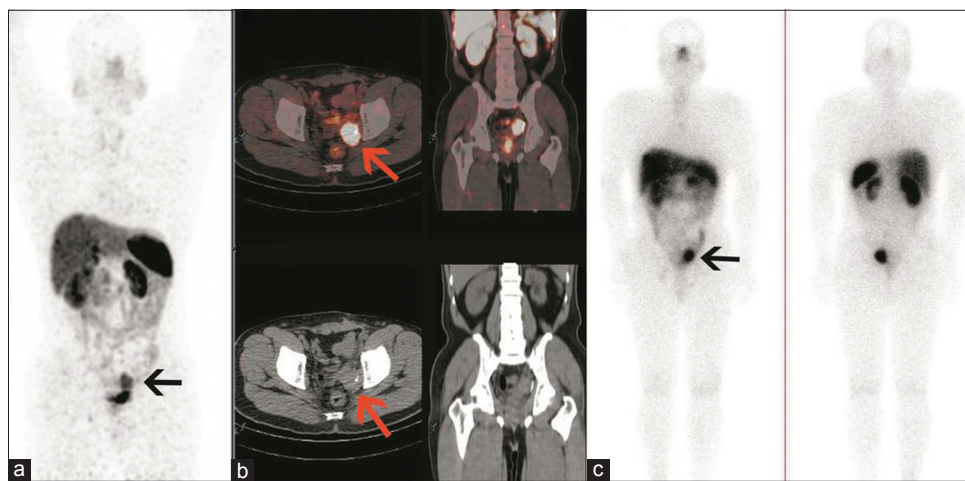

Figure 1: A known case of left ureteric neuroendocrine tumor. (a and b) ⁶⁸Ga-DOTATATE positron emission tomography-computed tomography (a and b) showing tracer avid soft tissue lesion pelvic region involving the left ureter. Posttherapy whole-body scan following ¹⁷⁷Lu-DOTATATE therapy (c) demonstrates adequate tracer uptake in left ureteric lesion. At 24 months, the patient had stable disease scanwise and biochemically and was asymptomatic

Table 2: Dual-tracer imaging characteristics along with response categorization in 3 individual scales

| Case number | ⁶⁸ Ga-DOTATATE/ ^{99m} Tc-HYNIC-TOC | FDG PET/CT | Treatment response in each of three parameters |
|-------------|--|---|--|
| Case I | Tracer avid left ureteric lesion | Non-FDG avid left ureteric lesion | Symptomatic: Complete response (100% improvement on symptom scale) Biochemical: Stable disease Scan: Stable disease |
| Case II | Tracer avid supraclavicular nodal, left adrenal lesion | FDG avid supraclavicular nodal, left adrenal lesion | Symptomatic: Complete response (100% improvement in symptoms) Biochemical: Stable disease Scan: Partial response |
| Case III | Tracer avid mediastinal lesion | FDG avid mediastinal lesion | Symptomatic: Progressive disease (symptom persists) Biochemical: Progressive disease Scan: Stable disease (visual analysis) |
| Case IV | Tracer avid pleural lesions, mediastinal lesion | FDG avid pleural lesions, mediastinal lesion | Symptomatic: Stable disease (20% improvement) Biochemical: Stable disease Scan: Stable disease |
| Case V | Tracer avid sacral lesion | FDG avid sacral lesion | Symptomatic: Partial response (30% improvement after 2 cycles) Biochemical: Stable disease Scan: Stable disease |
| Case VI | Tracer avid thymic lesion and pancreatic lesion | Non-FDG avid thymic lesion and pancreatic lesion | Symptomatic: Stable disease (asymptomatic) Biochemical: Partial response (25% decrease in CgA level) Scan: Partial response |
| Case VII | Tracer avid orbital, thymic, and mediastinal lesion | Non-FDG avid right orbital, thymic, and mediastinal lesions | Symptomatic: Partial response (80% improvement during initial 2 cycles followed by progressive disease thereafter) Biochemical: Partial response: After 2 cycles: 80% decrease in value Scan: Progressive disease (new lesion) |
| Case VIII | Tracer avid mediastinal lesion and pleural lesion | FDG avid mediastinal lesion and pleural lesion | First cycle 1 month before: Treatment response not undertaken |
| Case IX | Tracer avid mediastinal and skeletal lesion | None to faintly FDG avid mediastinal and skeletal lesion | Symptomatic: Stable disease: 20% improvement Biochemical: Partial response (~50% decrease in CgA level) Scan: Stable disease |

FDG: Fludeoxyglucose; PET: Positron emission tomography; CT: Computed tomography; CgA: Chromogranin A

Table 3: Response categorization as per the three different scales assessed individually

| Response | Symptomatic | Biochemical | Functional scan | RECIST 1.1 (anatomical imaging) |
|----------|-------------|-------------|-----------------|---------------------------------|
| CR | 2 | 0 | 0 | 0 |
| PR | 2 | 3 | 2 | 0 |
| SD | 3 | 3 | 5 | 7 |
| PD | 1 | 2 | 1 | 1 |

CR: Complete response; PR: Partial response; SD: Stable disease; PD: Progressive disease

8 patients (25%) showed partial response, 4 of 8 (50%) demonstrated stable disease, and 2 of 8 (25%) showed progressive disease [Table 4].

Discussion

NETs generally overexpress SSTR, which have been targeted and successfully exploited for their treatment with PRRT. The guidelines for PRRT recommend unresectability of the lesion, metastatic disease, and demonstrating adequate tracer avidity on SSTR-based imaging such as ⁶⁸Ga-DOTATOC/NOC/TATE PET or ^{99m}Tc-HYNIC-TOC/¹¹¹In-DTPA-octreotide scintigraphy. In the present study, we have analyzed

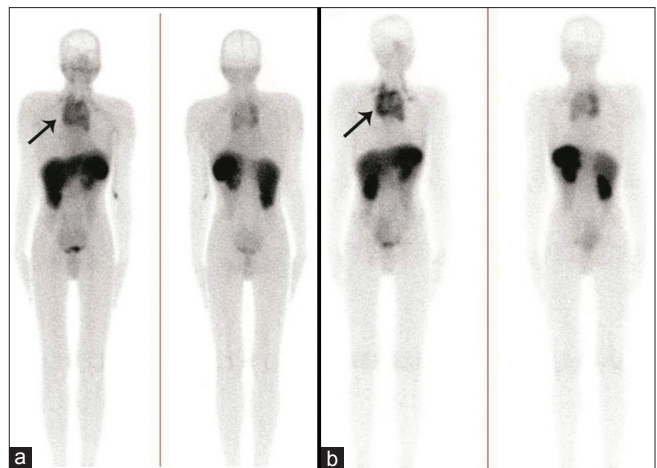

Figure 2: A 37-year-old male patient, a known case of atypical mediastinal carcinoid. ^{99m}Tc-HYNIC-TOC scan (a) showing tracer uptake in large mediastinal lesion and post-¹⁷⁷Lu-DOTATATE therapy scan (b) demonstrates analogous uptake of the therapeutic agent in the mediastinal lesion. The patient demonstrated progressive disease at 9 months while being worked up for the 3rd cycle peptide receptor radionuclide therapy and was considered for chemotherapy.

the patients with NETs of uncommon sites which were inoperable or metastatic and focused on the imaging

characteristics on dual-tracer imaging and efficacy of treatment with PRRT. All patients (except Case VIII who received 1 cycle of therapy ¹⁷⁷Lu-DOTATATE) received at least 2 cycles of therapy with ¹⁷⁷Lu-DOTATATE.

Table 4: Overall response categorization

| Category | Number of patients | Percentage |
|---------------------|--------------------|------------|
| Responder | 2/8 | 25 |
| Stable disease | 4/8 | 50 |
| Progressive disease | 2/8 | 25 |

In our study, we observed symptomatic response in a substantial fraction of symptomatic patients (with only one patient demonstrating symptomatic progression). The patient with progressive symptomatic disease, however, showed morphologically that the disease was stable with reduction in tumor marker profile. On overall assessment (combining three parameters), 50% of patients showed stable disease and 25% demonstrated partial response; taken together, disease control was observed in 75% of patients.

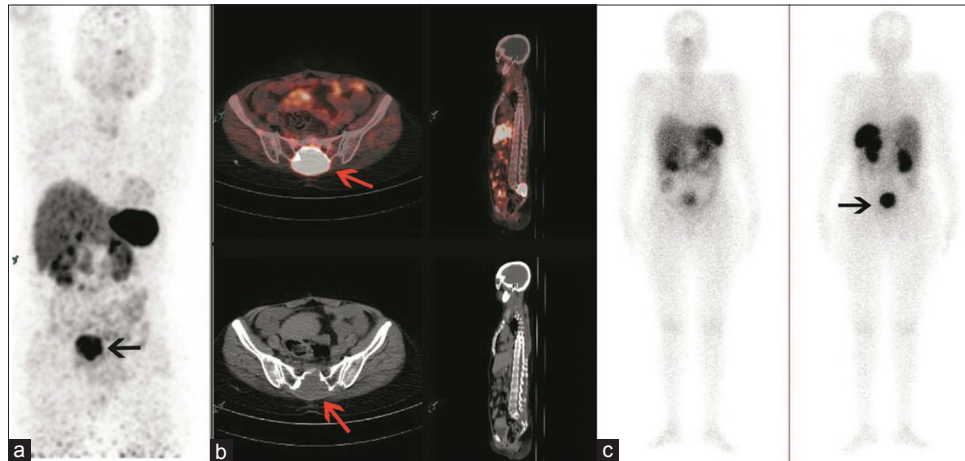

Figure 3: A female patient a known case of neuroendocrine tumors of sacrococcygeal region. ⁶⁸Ga-DOTATATE positron emission tomography-computed tomography (a and b) demonstrating tracer uptake in sacral primary lesion with lytic with soft-tissue component. The post-peptide receptor radionuclide therapy scan (c) showing adequate tracer uptake in the inoperable primary. At the time of the 3rd cycle workup, the patient had 30% improvement symptomatically, scanwise and biochemically stable disease. Following the 3rd cycle, she was considered for addition of local external radiotherapy in view of persistence of symptoms

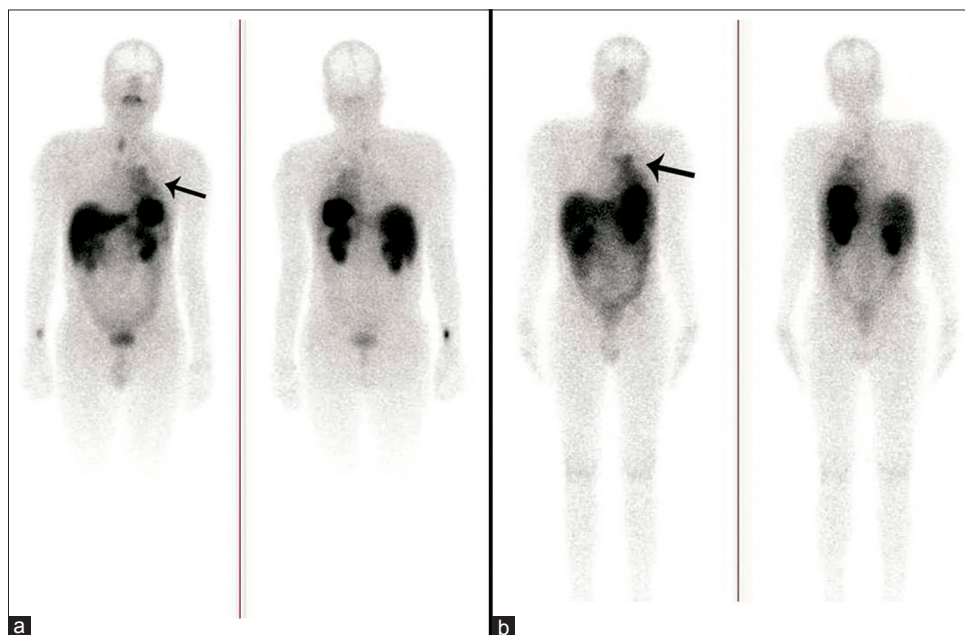

Figure 4: A 50-year-old male patient a known case of thymic carcinoid and left pleural involvement with pleural-based nodule. ^{99m}Tc-HYNIC-TOC scan (a) tracer uptake in thymic lesion and left pleural-based nodule. Posttherapy scan (b) analogous tracer uptake in thymic lesion and left pleural-based nodule. The patient received 4 cycles of peptide receptor radionuclide therapy (213, 214, 134, and 140 mCi) last on August 5, 2015. At the time of assessment, the patient had stable disease in all 3 scales

All the above indicate excellent disease palliation with ¹⁷⁷Lu-DOTATATE in advanced NET of various rare sites. On dual-tracer approach for evaluation of any significant difference in outcome to therapy, no significant difference was appreciated due to small population of the study group, which needs to be further studied with further larger population sample for any possible implication to outcome to response to PRRT.

Financial support and sponsorship

Nil.

Conflicts of interest

There are no conflicts of interest.

References

1. Barakat MT, Meeran K, Bloom SR. Neuroendocrine tumours. *Endocr Relat Cancer* 2004;11:1-18.
2. Modlin IM, Oberg K, Chung DC, Jensen RT, de Herder WW, Thakker RV, et al. Gastroenteropancreatic neuroendocrine tumours. *Lancet Oncol* 2008;9:61-72.
3. Basu S, Sirohi B, Shrikhande SV. Dual tracer imaging approach in assessing tumor biology and heterogeneity in neuroendocrine tumors: Its correlation with tumor proliferation index and possible multifaceted implications for personalized clinical management decisions, with focus on PRRT. *Eur J Nucl Med Mol Imaging* 2014;41:1492-6.
4. Thapa P, Ranade R, Ostwal V, Shrikhande SV, Goel M, Basu S. Performance of ¹⁷⁷Lu-DOTATATE-based peptide receptor radionuclide therapy in metastatic gastroenteropancreatic neuroendocrine tumor: a multiparametric response evaluation correlating with primary tumor site, tumor proliferation index, and dual tracer imaging characteristics. *Nucl Med Commun* 2016. [Epub ahead of print].
5. Bodei L, Kidd M, Baum RP, Modlin IM. PRRT: Defining the paradigm shift to achieve standardization and individualization. *J Nucl Med* 2014;55:1753-6.
6. Basu S, Ranade R, Thapa P. Correlation and discordance of tumour proliferation index and molecular imaging characteristics and their implications for treatment decisions and outcome pertaining to peptide receptor radionuclide therapy in patients with advanced neuroendocrine tumour: Developing a personalized model. *Nucl Med Commun* 2015;36:766-74.
7. Kulkarni HR, Baum RP. Patient selection for personalized peptide receptor radionuclide therapy using Ga-68 somatostatin receptor PET/CT. *PET Clin* 2014;9:83-90.
8. Kayani I, Conry BG, Groves AM, Win T, Dickson J, Caplin M, et al. A comparison of 68Ga-DOTATATE and 18F-FDG PET/CT in pulmonary neuroendocrine tumors. *J Nucl Med* 2009;50:1927-32.
9. Intenzo CM, Jabbour S, Lin HC, Miller JL, Kim SM, Capuzzi DM, et al. Scintigraphic imaging of body neuroendocrine tumors. *Radiographics* 2007;27:1355-69.
10. Kayani I, Bomanji JB, Groves A, Conway G, Gacinovic S, Win T, et al. Functional imaging of neuroendocrine tumors with combined PET/CT using 68Ga-DOTATATE (DOTA-DPhe1,Tyr3-octreotate) and 18F-FDG. *Cancer* 2008;112:2447-55.