

Can ^{18}F -Fluoroestradiol Positron Emission Tomography Become a New Imaging Standard in the Estrogen Receptor-positive Breast Cancer Patient: A Prospective Comparative Study with ^{18}F -Fluorodeoxyglucose Positron Emission Tomography?

Manoj Gupta, Anupama Datta¹, Partha S. Choudhury, Maria Dsouza², Ullas Batra³, Anil Mishra¹

Departments of Nuclear Medicine and ³Medical Oncology, Rajiv Gandhi Cancer Institute and Research Centre, ¹Division of Cyclotron and Radiopharmaceutical Sciences, Institute of Nuclear Medicine and Allied Sciences, ²Division of PET Imaging, Institute of Nuclear Medicine and Allied Sciences, New Delhi, India

Abstract

Correct staging is the most crucial for the treatment outcome in cancer management. Molecular imaging with ^{18}F -fluoroestradiol (FES) positron emission tomography-computed tomography (PET-CT) targets estrogen receptor (ER) and may have a higher incremental value in diagnosis by aiding specificity. We enrolled 12 female breast cancer patients prospectively and did ^{18}F -FES PET-CT and ^{18}F -fluorodeoxyglucose (FDG) PET-CT within 1 week interval time. Lesion detection sensitivity was compared for a total number of lesions and for nonhepatic lesions only by McNemar test. ^{18}F -FES PET-CT was taken as reference in case of indeterminate lesions. The incremental value reported by identifying ^{18}F -FES exclusive lesions and by characterization of ^{18}F -FDG indeterminate lesions. Spearman rank test was used to correlate ER expression and maximum standardized uptake value (SUVmax). Two ER-negative patients with no ^{18}F -FES uptake were excluded. Ten ER-positive patients with 154 disease lesions were finally analyzed. ^{18}F -FDG picked-up 142 lesions (sensitivity 92.21%), whereas ^{18}F -FES picked-up 116 lesions (sensitivity 75.32%) and this difference was statistically significant. For nonhepatic lesions ($n = 136$) detectability, ^{18}F -FDG picked-up 124 (sensitivity 91.18%), whereas ^{18}F -FES picked-up 116 (sensitivity 85.29%) lesions and this difference was not statistically significant. Beside 12 exclusive lesions, ^{18}F -FES characterized 41 (27.5%) ^{18}F -FDG indeterminate lesions. Overall ^{18}F -FES impacted 20% patient management. The positive trend was also seen with ^{18}F -FES SUVmax with ER expression and negative with ^{18}F -FDG SUVmax. We conclude, ^{18}F -FDG has overall better sensitivity than ^{18}F -FES PET-CT, however for nonhepatic metastasis difference was not significant. ^{18}F -FES PET-CT better-characterized lesions and impacted 20% patient management. Therefore, ^{18}F -FES PET-CT should be used with ^{18}F -FDG PET-CT in strongly ER expressing patients for better specificity.

Keywords: ^{18}F -fluorodeoxyglucose positron emission tomography-computed tomography, ^{18}F -fluoroestradiol positron emission tomography-computed tomography, diagnostic strength, estrogen receptor-positive breast cancer, incremental value

Address for correspondence:

Dr. Manoj Gupta, Department of Nuclear Medicine, Rajiv Gandhi Cancer Institute and Research Centre, Sector 5, Rohini, New Delhi - 110 085, India.
E-mail: docmanojgupta@yahoo.com

This is an open access article distributed under the terms of the Creative Commons Attribution-NonCommercial-ShareAlike 3.0 License, which allows others to remix, tweak, and build upon the work non-commercially, as long as the author is credited and the new creations are licensed under the identical terms.

Access this article online

Quick Response Code:



Website:
www.wjnm.org

DOI:
10.4103/1450-1147.203071

For reprints contact: reprints@medknow.com

How to cite this article: Gupta M, Datta A, Choudhury PS, Dsouza M, Batra U, Mishra A. Can ^{18}F -Fluoroestradiol positron emission tomography become a new imaging standard in the estrogen receptor-positive breast cancer patient: A prospective comparative study with ^{18}F -Fluorodeoxyglucose positron emission tomography?. World J Nucl Med 2017;16:133-9.

Introduction

Population-based cancer registry has documented that breast cancer has become a leading cancer in India in many cities and has been projected as the number one cancer in future.^[1] Correct staging and early diagnosis are what matters the most in patient management. Cancer imaging has grown from morphological imaging to molecular imaging in recent decades. ¹⁸F-fluorodeoxyglucose (FDG) positron emission tomography-computed tomography (PET-CT) has already proved it in many clinical scenarios.^[2-6] In breast cancer, ¹⁸F-FDG PET-CT commonly is being asked for in locally advanced cancer for metastatic workup, for response evaluation and in suspected recurrence. ¹⁸F-FDG PET-CT exploits the high glucose turnover in cancer cells compared to normal cells.^[7,8] It is a well-known fact that granulocytes and activated lymphocytes also exhibit significantly increased glucose uptake and in many occasions, it creates a diagnostic dilemma in ¹⁸F-FDG PET-CT interpretation.^[9,10] Molecular targeted imaging radiopharmaceuticals will not only improve the diagnostic specificity but will also facilitate a better understanding of the treatment outcomes.^[11]

Estrogen receptor-positive (ER+) breast cancer is the most common type diagnosed today.^[12] According to the American Cancer Society, about two out of every three cases are hormone receptor-positive. The understanding of the ER expression has an impact on both treatment planning and prognosis.^[13] In present practice, ER expression is measured on the pathological sample by immunohistochemistry (IHC). However, there may be heterogeneity in the receptor expression at primary and metastatic sites in approximately 20% of patients.^[14,15] In these cases, a single biopsy may not be representative of the ER expression of the whole disease burden. 16- α -(¹⁸F)-Fluoro-17- β -Estradiol (¹⁸F-FES) is a radiolabeled ligand of the ER and has been investigated since 1988.^[16] ¹⁸F-FES PET-CT has shown good correlation with ER expression.^[17-20] ¹⁸F-FES PET-CT will not only instrumental in revealing ER expression heterogeneity but will also add specificity to the diagnosis. The aim of this prospective study is to compare the diagnostic strength of ¹⁸F-FES PET-CT in comparison to the existing standard ¹⁸F-FDG PET-CT and also to look for the impact of ¹⁸F-FES PET-CT in Indian female patient management. Recently, ¹⁸F-FES PET-CT has been presented as a diagnostic tool in breast cancer patients with a clinical dilemma,^[21] however, we have not seen any study comparing the diagnostic strength of these two tracers. This paper details the utilization of ¹⁸F-FES for PET-CT studies at the clinical level for the first time in India.

Materials and Methods

Patients

Twelve female patients were prospectively included in the study between December 2014 and September 2015, and the protocol was approved by the Hospital Medical Ethical Committee. All patients provided written informed consent. Patients with pathologically proved breast cancer referred for staging, restaging, or treatment response evaluation were included in the study. The study does not include patients on tamoxifen or fulvestrant; however, patients on aromatase inhibitors were included in the study. Patients with Eastern Cooperative Oncology Group performance status ≤ 2 and off chemotherapy for at least 3 weeks were included. All eligible patients underwent ¹⁸F-FDG PET-CT and ¹⁸F-FES PET-CT in the Nuclear Medicine Department of Rajiv Gandhi Cancer Institute and Research Centre within 1 week interval time. Of the 12 patients, two patients had negative ER expression and the remaining ten patients were ER+.

Scan protocols

Standard ¹⁸F-FDG PET-CT protocol was used.^[22] All patients were instructed for fasting for at least 4 h, preceded by a light meal and to maintain good hydration. After injecting 4-5 MBq/kg body weight of ¹⁸F-FDG intravenously, patients were rested for 1 h in a silent, dimly lit isolation room, and administered 1 L of plain water orally. The scan was performed on a dedicated full ring hybrid PET-CT system (Biograph TruePoint40 Siemens Healthcare with LSO crystal) with 2 min per bed position in three-dimensional mode starting from base of the skull to mid-thigh. A low dose CT scan (40 mAs and 120 kVp) was performed first for attenuation correction and anatomical localization in all patients.

¹⁸F-FES was procured from the Division of Cyclotron and Radiopharmaceutical Sciences, Institute of Nuclear Medicine and Allied Sciences, Delhi, India, in a ready to use vial. The synthesis of ¹⁸F-FES was performed with cyclic estradiol sulfate 3-O-methoxy-methyl-16 β , 17 β -epiestriol-O-cyclic sulfone as a precursor. Nucleophilic substitution using a disposable cassette system for GE TRACERlab™ MX-FDG was performed and the purification is carried out by solid phase extraction cartridges. ¹⁸F-FES was produced in $18.2 \pm 3.0\%$ no-carrier-added (specific activity 100-200 GBq/ μ mol). The chemical and radiochemical purity were $>95\%$ and $>99\%$, respectively. Same preparation instructions and imaging protocol as for ¹⁸F-FDG PET-CT were used for ¹⁸F-FES PET-CT as well. Approximately, 200 MBq of ¹⁸F-FES was injected intravenously and then all patients have to wait for 1 h before scanning.

Image interpretation

Tumor ^{18}F -FDG and ^{18}F -FES uptake were analyzed by the nuclear medicine physician both visually and semi-quantitatively. For semi-quantitative analysis, maximum standardized uptake value (SUVmax) corrected by body weight (SUVmax) was calculated. In organs with extensive and uncountable lesions, an arbitrary maximum number of 10 lesions were taken for calculation. A lesion showing significant (more than adjacent background) uptake on visual analysis by two independent nuclear medicine physicians was taken as positive. SUVmax was calculated for both ^{18}F -FDG and ^{18}F -FES for biopsy-proven lesions sites. ^{18}F -FES-positive lesion was taken as a true positive for disease and as a reference in case of indeterminate lesion on ^{18}F -FDG PET-CT.

Statistical analysis

A number of lesions suspected for disease by ^{18}F -FDG and ^{18}F -FES were calculated out of a total number of lesions seen by either of them together and their sensitivities were calculated and compared with. Because liver lesions were not appreciable on ^{18}F -FES scan due to high physiological uptake in liver, sensitivities were also calculated for lesions excluding liver lesions and compared with. For entire comparison, McNemar test was used. Incremental value of ^{18}F -FES scan was also calculated by notifying the lesions exclusively seen on ^{18}F -FES scan and by characterization of ^{18}F -FDG-positive, indeterminate lesions. Spearman rank test was used to assess the correlation between ER expression and

SUVmax on ^{18}F -FDG- or ^{18}F -FES-positive lesions. P value and P trend were also calculated between the level of ER expression and ^{18}F -FDG or ^{18}F -FES SUVmax using Kruskal-Wallis test and Jonckheere-Terpstra test, respectively.

Results

Patient's data are summarized in Table 1. No ^{18}F -FES concentration was seen in the disease sites of ER-negative patients and was excluded from the final analysis. Ten ER+ patients with total 161 lesions were included in the final analysis with average age 56.6 years (range: 34-77 years, median: 55 years). Five patients were referred for staging while other five were for restaging. ER expression range was 15-100%.

Of the 161 lesions, 7 ^{18}F -FDG-positive mediastinal lymph nodes (MLNs) were ^{18}F -FES-negative and showed no change following treatment despite overall response in subsequent ^{18}F -FDG PET, hence taken as false positive on ^{18}F -FDG (4.7%). Of a total of 154 lesions considered as disease sites, ^{18}F -FDG picked up 142 lesions (sensitivity 92.21%), whereas ^{18}F -FES picked up 116 lesions (sensitivity 75.32%) and this difference in sensitivity was statistically significant [Table 2].

A known limitation of ^{18}F -FES is very high physiological tracer uptake in liver (liver background SUVmax range: 12.5-18.7) due to its metabolism. Hence, most liver lesions appeared relatively cold on ^{18}F -FES

Table 1: Patient's demography and both ^{18}F -fluorodeoxyglucose and ^{18}F -fluoroestradiol positron emission tomography scan results

Serial number	Age	ER status (%)	Indication	Total number of lesions			Number of lesions exclusively seen on		Number of ^{18}F -FDG+ve lesions ^{18}F -FES help in characterization
				^{18}F -FDG	^{18}F -FES	Total	^{18}F -FDG	^{18}F -FES	
1	34	90	Restaging	30	20	30	10 (liver)	0	0
2	77	90	Staging	10	4	10	6 (5 MLNs, 1 s/c breast nodule)	0	5 MLNs ^{18}F -FES-ve
3	64	90	Restaging	34	33	35	2 (MLNs)	1 (bone)	17 (10 lung and 5 MLNs ^{18}F -FES+ve, 2 MLNs ^{18}F -FES-ve)
4	55	100	Staging	6	3	6	3 (bone)	0	0
5	67	90	Restaging	8	2	8	6 (liver)	0	2 (1 lung and 1 omental thickening) ^{18}F -FES+ve
6	52	100	Restaging	29	28	31	3 (bone)	2 (CLNs)	15 (1 periampullary LN, 10 scalp nodules, 1 Lung, 3 mediastinal LNs) ^{18}F -FES+ve
7	46	15	Staging	5	1	5	4 (ALNs)	0	0
8	57	90	Restaging	5	5	5	0	0	1 (new femur lesion on ^{18}F -FDG) ^{18}F -FES+ve
9	49	40	Staging	19	12	23	11 (6 s/c breast nodules, 2 liver, 3 bone)	4 (CLNs)	0
10	65	100	Staging	3	8	8		5 (2 ALNs, 2 MLN, 1 bone)	1 lung nodule ^{18}F -FES+ve
Total				149	116	161	45	12	41 (34 ^{18}F -FES+ve, 7 ^{18}F -FES-ve)

^{18}F -FDG: ^{18}F -fluorodeoxyglucose; ^{18}F -FES: ^{18}F -fluoroestradiol; ER: Estrogen receptor; MLNs: Mediastinal lymph nodes; ALNs: Axillary lymph nodes; CLNs: Cervical lymph nodes; s/c: Subcutaneous; LN: Lymph node; +ve: Positive; -ve: Negative

PET-CT scan, despite modest tracer uptake on SUVmax calculation (liver lesions SUVmax range: 3.3–7.0). In view of this physiological limitation of the ^{18}F -FES scan, we decided to calculate the sensitivity of both the tracers for nonhepatic metastatic lesions. Out of a total of 136 nonhepatic metastatic lesions, ^{18}F -FDG picked up 124 (sensitivity 91.18%) whereas ^{18}F -FES picked up 116 (sensitivity 85.29%) lesions with no statistically significant difference between the two tracers [Table 3].

It was also noticed that ^{18}F -FES exclusively picked up 12 lesions not seen on ^{18}F -FDG at the following sites: Axillary, cervical, and MLNs and bone [Table 1]. Forty-one ^{18}F -FDG-positive lesions (27.5%) were either uncommon sites for involvement ($n = 13$) or common sites of inflammatory changes ($n = 28$: 13 lung lesions and 15 MLNs). Thirty-four of these lesions were ^{18}F -FES-positive, hence helped in increasing the level of confidence for disease involvement. Overall, ^{18}F -FES had an incremental value in 53 out of total 161 lesions (32.91%) either by being seen exclusively on the ^{18}F -FES scan or by being able to characterize ^{18}F -FDG-positive lesions (7 were ^{18}F -FES-negative and 34 were ^{18}F -FES-positive). ^{18}F -FES PET-CT upstaged disease in one patient from nonmetastatic to the metastatic stage and in another patient due to fair ^{18}F -FES uptake in all existing and single new metastatic sites, hormone treatment was continued. Hence, ^{18}F -FES had an impact on patient management in two out of ten patients (20%).

We also analyzed the correlation between ER expression and SUVmax of ^{18}F -FDG and ^{18}F -FES lesions. In each patient, we had only one site of documented ER expression by IHC on biopsy sites. The possible correlation between the degree of ER expression and the corresponding SUVmax on ^{18}F -FDG and ^{18}F -FES was assessed on these ten lesions only [Table 4].

Spearman rank test was used to correlate ER expression and median SUVmax on ^{18}F -FDG and ^{18}F -FES [Table 5]. A positive correlation was found between ER expression and ^{18}F -FES median SUVmax, while no correlation was seen with ^{18}F -FDG median SUVmax.

P value and P trend were also calculated between the level of ER expression and ^{18}F -FDG or ^{18}F -FES SUVmax using Kruskal–Wallis test and Jonckheere–Terpstra test, respectively [Table 6 and Figure 1]. P value was not significant with the level of ER expression and ^{18}F -FDG or ^{18}F -FES SUVmax; however, a positive trend was seen with ^{18}F -FES SUVmax and ER expression (P trend 0.011). Looking at the trend chart, negative trend of ER expression with ^{18}F -FDG uptake was also appreciated (P trend 0.118).

Discussion

This is the first study to evaluate the diagnostic strength and incremental value of ^{18}F -FES PET-CT and compare it with ^{18}F -FDG PET-CT. There is enough preclinical literature available to show good agreement with ER expression and ^{18}F -FES uptake;^[16-20] however, the use of FES imaging has not been explored much, especially in the clinical setting. Peterson *et al.* have compared ^{18}F -FES

Table 2: Comparing sensitivity of ^{18}F -fluorodeoxyglucose and ^{18}F -fluoroestradiol for suspected disease lesions

	^{18}F -FDG+	^{18}F -FDG–	Total	P	Difference (%)
^{18}F -FES+	104	12	116	0.0004	16.88
^{18}F -FES–	38	0	38		
Total	142	12	154		

^{18}F -FDG: ^{18}F -fluorodeoxyglucose; ^{18}F -FES: ^{18}F -fluoroestradiol

Table 3: Comparing sensitivity of ^{18}F -fluorodeoxyglucose and ^{18}F -fluoroestradiol for only suspected nonhepatic disease lesions

	^{18}F -FDG+	^{18}F -FDG–	Total	P	Difference (%)
^{18}F -FES+	104	12	116	0.2159	5.88
^{18}F -FES–	20	0	20		
Total	124	12	136		

^{18}F -FDG: ^{18}F -fluorodeoxyglucose; ^{18}F -FES: ^{18}F -fluoroestradiol

Table 4: Estrogen receptor expression of the lesion and their ^{18}F -fluorodeoxyglucose and ^{18}F -fluoroestradiol maximum standardized uptake value

Biopsy site	ER expression (%)	SUVmax	
		^{18}F -FDG	^{18}F -FES
Abdo LN	90	6.5	4.0
Breast (primary)	90	18.5	2.9
ALN	90	17.8	29
Breast (primary)	100	9.5	4.5
Lung	90	4.1	3.1
Chest nodule	100	3.7	4.3
Breast (primary)	15	15.5	1.7
Breast (recurrence)	90	6.8	4.1
Breast (primary)	40	9.3	2.7
Breast (primary)	100	2.3	4.4

ER: Estrogen receptor; Abdo LN: Abdominal lymph node; ALN: Axillary lymph node; ^{18}F -FDG: ^{18}F -fluorodeoxyglucose; ^{18}F -FES: ^{18}F -fluoroestradiol; SUVmax: Maximum standardized uptake value

Table 5: Correlation of estrogen receptor expression with ^{18}F -fluorodeoxyglucose and ^{18}F -fluoroestradiol maximum standardized uptake value (number of subjects $n = 10$)

	Correlation coefficient	P	95% CI
^{18}F -FDG	–0.492	0.1489	–0.856–0.200
^{18}F -FES	0.767	0.0096	0.266–0.942

^{18}F -FDG: ^{18}F -Fluorodeoxyglucose; ^{18}F -FES: ^{18}F -fluoroestradiol; CI: Confidence interval

Table 6: Correlation with level of estrogen receptor expression and ^{18}F -fluorodeoxyglucose and ^{18}F -fluoroestradiol maximum standardized uptake value (P value and P trend)

	ER status 15% (n=1)	ER status 40% (n=1)	ER status 90% (n=5)	ER status 100% (n=3)	P	P trend
^{18}F -FDG						
Mean \pm SD	15.5 \pm 0	9.3 \pm 0	10.7 \pm 6.8	5.2 \pm 3.8	0.473	0.118
Median	15.5	9.3	6.8	3.7		
Minimum-maximum	15.5-15.5	9.3-9.3	4.1-18.5	2.3-9.5		
^{18}F -FES						
Mean \pm SD	1.7 \pm 0	2.7 \pm 0	8.6 \pm 11.4	4.4 \pm 0.1	0.842	0.011
Median	1.7	2.7	4.0	4.4		
Minimum-maximum	1.7-1.7	2.7-2.7	2.9-29	4.3-4.5		

SD: Standard deviation; ER: Estrogen receptor; ^{18}F -FDG: ^{18}F -fluorodeoxyglucose; ^{18}F -FES: ^{18}F -fluoroestradiol

uptake with ER expression assayed *in vitro* by IHC with both quantitative and semi-quantitative measures and showed good agreement between ^{18}F -FES PET and ER expression.^[18] Similarly, in our analysis, two ER-negative patients on IHC showed no significant ^{18}F -FES uptake whereas the remaining ten ER+ patients showed ^{18}F -FES positivity in a fair number of sites (75.32%).

On comparison of diagnostic sensitivities, ^{18}F -FDG PET-CT showed more number of lesions than ^{18}F -FES PET-CT for a total number of disease sites; however, 41 ^{18}F -FDG-positive lesions were doubtful and 28 of these suspicious lesions were in the thorax (13 lung lesions and 15 MLNs). False positivity in inflammatory conditions is a known limitation of ^{18}F -FDG PET-CT scan; hence, characterization of lung lesions and MLNs on ^{18}F -FDG alone is not easy. ^{18}F -FES scan helped in the characterization of these lesions to a great extent. ^{18}F -FES PET-CT was positive in eight while negative in seven in these MLNs. In all 13 lung lesions, ^{18}F -FES scan was positive [Figure 2] which is remarkable finding from a clinical management point.

It has been reported that breast carcinoma metastasis is the most common carcinoma encountered by the dermatologist and presents in various forms.^[23] Scalp nodules in patient number 6 (ER 100%) were one of the clinical findings and thought to be either multiple furunculosis or metastatic. The scalp nodules were ^{18}F -FDG-positive but this did not solve the problem. Good tracer uptake on ^{18}F -FES PET-CT helped in the characterization of the nature of the scalp nodules as metastatic [Figure 3]. In the same patient, the mass in the periampullary region causing common bile duct obstruction was also seen on ^{18}F -FDG PET-CT, which definitely required characterization as either metastatic or second primary. Being an uncommon site of metastasis and obstructive in nature, endoscopy was advised, which was refused by the patient. ^{18}F -FES PET-CT scan was most helpful in solving this issue. ^{18}F -FES uptake in periampullary mass has simulated breast origin in this setting [Figure 4].

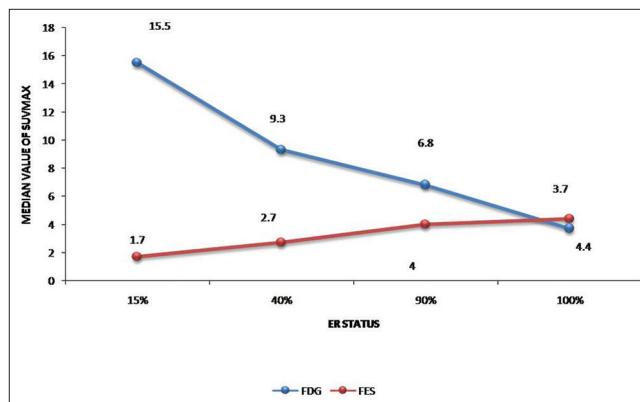

Figure 1: Trend chart of the level of estrogen receptor expression with ^{18}F -fluorodeoxyglucose and ^{18}F -fluoroestradiol median maximum standardized uptake value. A positive trend with fluoroestradiol and negative with fluorodeoxyglucose can be seen with estrogen receptor status

Beside characterization of FDG-positive indeterminate lesions, ^{18}F -FES PET-CT also showed 12 exclusive lesions. Patient number 10 referred for staging (ER 100%), ^{18}F -FES PET-CT showed 5 extra lesions not seen on ^{18}F -FDG (2 axillary LNs, 2 MLNs and one solitary bone lesion in the sacrum), thus upstaged the disease to Stage IV [Figure 5] hence impacted management. In another known case of bone-only metastasis that was on anastrozole, ^{18}F -FDG PET-CT showed a new lesion in the right femur bone. ^{18}F -FES PET-CT scan showed good tracer uptake in the all known and new metastatic sites; hence, hormone treatment (aromasin) was considered.

The only shortcoming for ^{18}F -FES PET-CT scan is in diagnosing liver lesions. Due to metabolism of ^{18}F -FES in the liver, it showed very high physiological uptake. Indeed, a fasting status is much needed to downregulate the liver enzymatic activity to reduced background uptake. In our case, liver background tracer uptake was very high (SUVmax range: 12.5–18.7); hence, big lesions (>1 cm) appeared relatively cold and small lesions (<1 cm) were not appreciable. Despite these, SUVmax in large lesions was fair (SUVmax range: 3.3–7.0). Indeed, the issue of low sensitivity for liver metastasis for ^{18}F -FES

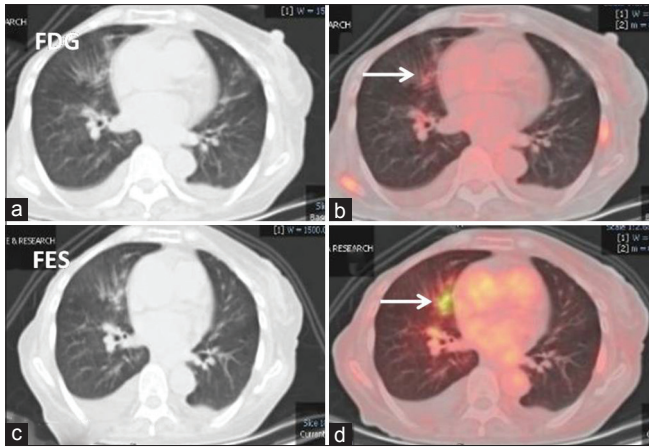

Figure 2: Lung window computed tomography and fused ¹⁸F-fluorodeoxyglucose (a and b) and ¹⁸F-fluoroestradiol (c and d) positron emission tomography-computed tomography axial images: ¹⁸F-fluorodeoxyglucose avid prominent bronchial markings with peribronchial infiltrates in the right middle lobe which shows good ¹⁸F-fluoroestradiol uptake (white arrows). Findings favor lymphangitis carcinomatosa

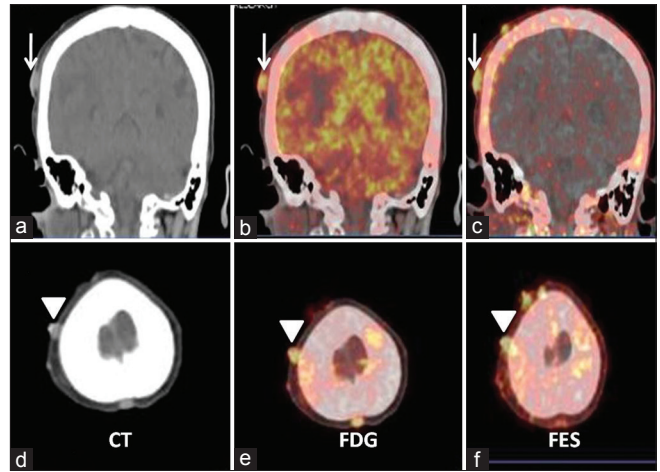

Figure 3: Coronal and axial computed tomography (a and d), fused ¹⁸F-fluorodeoxyglucose (b and e), and fused ¹⁸F-fluoroestradiol (c and f) positron emission tomography-computed tomography images. Images show multiple scalp nodules with good ¹⁸F-fluorodeoxyglucose and ¹⁸F-fluoroestradiol uptake. Findings suggest estrogen receptor expressing scalp metastases

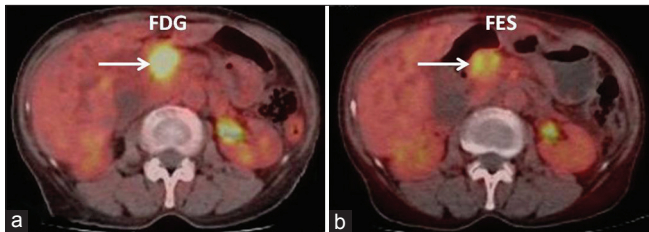

Figure 4: Fused axial ¹⁸F-fluorodeoxyglucose (a) and ¹⁸F-fluoroestradiol (b) positron emission tomography-computed tomography images showing periampullary lesion (arrow) with intrahepatic biliary dilatation. Findings suggest estrogen receptor expressing periampullary lesion likely breast metastasis in this case

PET-CT is similar to brain lesions sensitivity for ¹⁸F-FDG PET-CT. In both situations physiological uptake limits the diagnostic strength. In view of this, we calculated the sensitivity of both tracers for nonhepatic metastatic sites, and there was no significant difference found ($P = 0.216$).

ER expression was available for one site in each patient; hence, ER expression correlation was done for ten sites only. In view of the very small number of the lesions, the median value of SUVmax was used for analysis. A positive correlation was found with ¹⁸F-FES SUVmax and ER expression ($P = 0.009$) while no correlation was seen with ¹⁸F-FDG SUVmax ($P = 0.148$). For assessing the change in ER expression and SUVmax of lesions on ¹⁸F-FDG and ¹⁸F-FES, a trend analysis was also done. A negative trend was noticed with increasing ER expression and SUVmax of ¹⁸F-FDG, however P trend was not significant (P trend 0.118). For ¹⁸F-FES SUVmax, a positive trend was noticed (P trend 0.011). Similar results were also showed by Dehdashti *et al.*^[20] They found good overall agreement (88%) between *in vitro* ER assays and ¹⁸F-FES PET, however was unable to demonstrate any

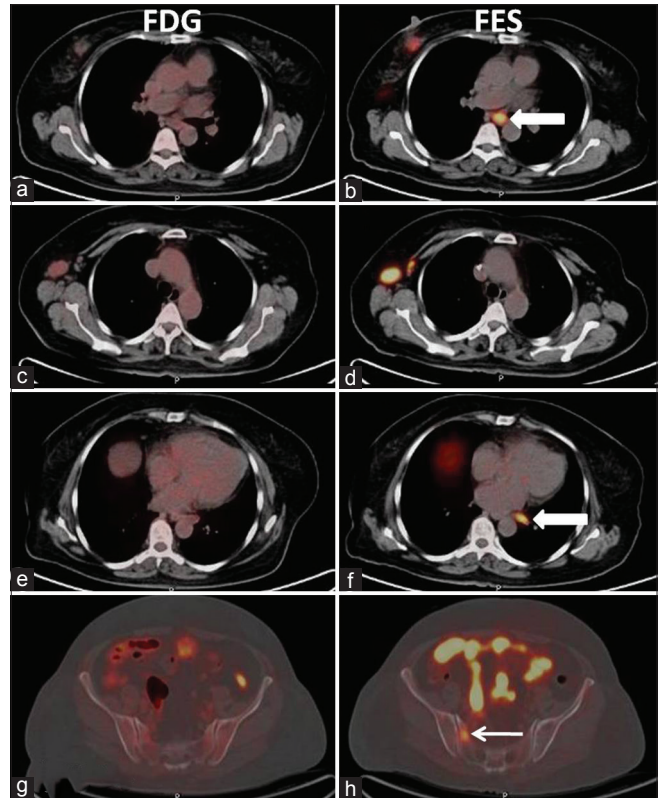

Figure 5: Axial fused ¹⁸F-fluorodeoxyglucose (a, c, e, and g) and fused ¹⁸F-fluoroestradiol (b, d, f, and h) positron emission tomography-computed tomography images. Images show strongly ¹⁸F-fluoroestradiol-positive disease sites. Two mediastinal lymph nodes (white block arrow, image b and f) and sacral lesion (white arrow, image h) were not appreciable on corresponding ¹⁸F-fluorodeoxyglucose images

significant relationship between tumor ¹⁸F-FDG uptake and ER status or between tumor ¹⁸F-FDG and tumor ¹⁸F-FES uptake.

The main limitation of this study is the small number of the patients and the nonavailability of histopathology at most sites. ^{18}F -FES PET-CT uptake was considered to be reference in controversial position with ^{18}F -FDG PET-CT. To do biopsy from all metastatic sites is neither possible nor ethically acceptable. ^{18}F -FDG-positive and ^{18}F -FES-negative MLNs have been taken as false positive however there might be a situation of nonexpression of ER receptor in these LNs (intra-patient heterogeneity). On follow-up ^{18}F -FDG PET-CT studies, these MLNs remain unchanged though other sites responded. Other ^{18}F -FDG-positive and ^{18}F -FES-negative lesions sites were taken as true positive either because common site of disease involvement or by agreement of two evaluators.

Conclusion

We are highlighting the role of ^{18}F -FES PET-CT in comparison to ^{18}F -FDG PET-CT. ^{18}F -FDG has overall better sensitivity than ^{18}F -FES PET-CT; however for nonhepatic metastatic disease sites, no statistically significant difference was found. ^{18}F -FES PET-CT showed incremental value in characterizing 27.5% of ^{18}F -FDG-positive lesions and also showed 7.4% exclusive lesions. With this, it has impacted 20% patient's management. We conclude that ^{18}F -FES PET-CT can be used along with ^{18}F -FDG PET-CT in strongly ER expressing patients for better specificity, evaluation of disease extent, and impact on treatment.

Financial support and sponsorship
Nil.

Conflicts of interest

There are no conflicts of interest.

References

- D'Souza ND, Murthy NS, Aras RY. Projection of cancer incident cases for India-till 2026. *Asian Pac J Cancer Prev* 2013;14:4379-86.
- Rosen EL, Eubank WB, Mankoff DA. ^{18}F -FDG PET, PET/CT, and breast cancer imaging. *Radiographics* 2007;27 Suppl 1:S215-29.
- Groheux D, Espié M, Giacchetti S, Hindié E. Performance of ^{18}F -FDG PET/CT in the clinical management of breast cancer. *Radiology* 2013;266:388-405.
- Manohar K, Mittal BR, Senthil R, Kashyap R, Bhattacharya A, Singh G. Clinical utility of F-18 ^{18}F -FDG PET/CT in recurrent breast carcinoma. *Nucl Med Commun* 2012;33:591-6.
- Eubank WB. Diagnosis of recurrent and metastatic disease using f-18 fluorodeoxyglucose-positron emission tomography in breast cancer. *Radiol Clin North Am* 2007;45:659-67, vi.
- Isasi CR, Moadel RM, Blaufox MD. A meta-analysis of ^{18}F -FDG-PET for the evaluation of breast cancer recurrence and metastases. *Breast Cancer Res Treat* 2005;90:105-12.
- Warburg O, Posener K, Negelein E. The metabolism of cancer cells. *Biochem Z* 1924;152:129-69.
- Maschauer S, Prante O, Hoffmann M, Deichen JT, Kuwert T. Characterization of ^{18}F - ^{18}F -FDG uptake in human endothelial cells *in vitro*. *J Nucl Med* 2004;45:455-60.
- Ishimori T, Saga T, Mamede M, Kobayashi H, Higashi T, Nakamoto Y. Increased ^{18}F - ^{18}F -FDG uptake in a model of inflammation: Concanavalin A-mediated lymphocyte activation. *J Nucl Med* 2002;43:658-63.
- Glaudemans AW, de Vries EF, Galli F, Dierckx RA, Slart RH, Signore A. The use of $(^{18}\text{F})\text{-FDG}$ -PET/CT for diagnosis and treatment monitoring of inflammatory and infectious diseases. *Clin Dev Immunol* 2013;2013:623036.
- Timea T, Kornelia K, Laszlo T, Lengyel Z, Györke T, Habil MD, et al. PET-CT imaging in breast cancer patients: New tracers, future directions. *J Mol Imaging Dyn* 2013;2:2-6.
- Blamey RW, Hornmark-Stenstam B, Ball G, Blichert-Toft M, Cataliotti L, Fourquet A, et al. ONCOPOOL – A European database for 16,944 cases of breast cancer. *Eur J Cancer* 2010;46:56-71.
- Allred DC, Harvey JM, Berardo M, Clark GM. Prognostic and predictive factors in breast cancer by immunohistochemical analysis. *Mod Pathol* 1998;11:155-68.
- Allred DC, Bustamante MA, Daniel CO, Gaskill HV, Cruz AB Jr. Immunocytochemical analysis of estrogen receptors in human breast carcinomas. Evaluation of 130 cases and review of the literature regarding concordance with biochemical assay and clinical relevance. *Arch Surg* 1990;125:107-13.
- Aurilio G, Disalvatore D, Pruneri G, Bagnardi V, Viale G, Curigliano G, et al. A meta-analysis of oestrogen receptor, progesterone receptor and human epidermal growth factor receptor 2 discordance between primary breast cancer and metastases. *Eur J Cancer* 2014;50:277-89.
- Mintun MA, Welch MJ, Siegel BA, Mathias CJ, Brodack JW, McGuire AH, et al. Breast cancer: PET imaging of estrogen receptors. *Radiology* 1988;169:45-8.
- McGuire AH, Dehdashti F, Siegel BA, Lyss AP, Brodack JW, Mathias CJ, et al. Positron tomographic assessment of 16 alpha-[^{18}F] fluoro-17 beta-estradiol uptake in metastatic breast carcinoma. *J Nucl Med* 1991;32:1526-31.
- Peterson LM, Mankoff DA, Lawton T, Yagle K, Schubert EK, Stekhova S, et al. Quantitative imaging of estrogen receptor expression in breast cancer with PET and ^{18}F -fluoroestradiol. *J Nucl Med* 2008;49:367-74.
- Mortimer JE, Dehdashti F, Siegel BA, Katzenellenbogen JA, Fracasso P, Welch MJ. Positron emission tomography with 2-[^{18}F]Fluoro-2-deoxy-D-glucose and 16alpha-[^{18}F] fluoro-17beta-estradiol in breast cancer: Correlation with estrogen receptor status and response to systemic therapy. *Clin Cancer Res* 1996;2:933-9.
- Dehdashti F, Mortimer JE, Siegel BA, Griffeth LK, Bonasera TJ, Fusselman MJ, et al. Positron tomographic assessment of estrogen receptors in breast cancer: Comparison with ^{18}F -FDG-PET and *in vitro* receptor assays. *J Nucl Med* 1995;36:1766-74.
- van Kruchten M, Glaudemans AW, de Vries EF, Beets-Tan RG, Schröder CP, Dierckx RA, et al. PET imaging of estrogen receptors as a diagnostic tool for breast cancer patients presenting with a clinical dilemma. *J Nucl Med* 2012;53:182-90.
- Boellaard R, Delgado-Bolton R, Oyen WJ, Giammarile F, Tatsch K, Eschner W, et al. ^{18}F -FDG PET/CT: EANM procedure guidelines for tumour imaging: Version 2.0. *Eur J Nucl Med Mol Imaging* 2015;42:328-54.
- Prabhu S, Pai SB, Handattu S, Kudur MH, Vasanth V. Cutaneous metastases from carcinoma breast: The common and the rare. *Indian J Dermatol Venereol Leprol* 2009;75:499-502.