

Spontaneous rupture of benign mediastinal teratoma: A report of two cases

K. S. Madhusudhan,
Raju Sharma, Ankur Gadodia,
Arvind Kumar¹

Departments of Radiodiagnosis
and ¹Surgery, All India Institute of
Medical Sciences, New Delhi, India

Address for correspondence:

Dr. Raju Sharma,
Department of Radiodiagnosis,
All India Institute of Medical
Sciences, Ansari Nagar,
New Delhi - 110 029, India.
E-mail: raju152@yahoo.com

ABSTRACT

Benign mediastinal teratomas are commonly asymptomatic and seldom cause complications. Spontaneous rupture into the pleura is rare and cross-sectional imaging is crucial in its early detection and planning a proper surgical approach. We report two cases of spontaneous pulmonary and pleural rupture of benign mediastinal teratoma and discuss the imaging appearances.

Key words: *Computed tomography, magnetic resonance imaging, mediastinal teratoma, spontaneous rupture*

INTRODUCTION

Teratomas are one of the common anterior mediastinal tumors and on imaging demonstrate soft tissue, fluid, fat, calcification or a combination of these.^[1,2] Complications developing from these tumors are rare and imaging plays a vital role in the detection of these complications. We present two cases of spontaneous pulmonary and pleural rupture of benign mediastinal teratoma and discuss the imaging hints for its preoperative detection.

CASE REPORTS

Case 1

A 19-year-old male presented with history of cough with scanty expectoration for 4 months and history of chest pain on right side for 3 days. There was no history of fever or hemoptysis. There was dull note on percussion and reduced breath sounds on the right side of chest. Chest radiograph (not shown) showed opaque right hemithorax with shift of the mediastinum to the left. Contrast enhanced computed tomography (CT) scan [Figure 1] showed a heterogeneous mass in the anterior mediastinum

with small focus of fatty attenuation (HU of -36) within. Few small pockets of air were seen within the mass. The mass was closely abutting the middle lobe bronchus. There was gross right-sided pleural effusion, with near complete collapse/consolidation of the right lung and the pleural fluid showed fatty attenuation in its anterior aspect [Figure 1]. Magnetic resonance imaging (MRI) of the chest done for further characterization of the mediastinal lesion showed heterogeneous mass with hypointense capsule on T2-weighted images [Figure 2]. On T1-weighted images, there was an area of hyperintensity that showed signal suppression on fat-saturated images [Figure 3]. Pleural effusion and right-lung collapse/consolidation were also noted. Based on the imaging features, a diagnosis of mediastinal teratoma with spontaneous pleural and pulmonary rupture was made. The patient was operated and the mediastinal mass was excised. At surgery, the mass was encapsulated and showed an area of rupture into the

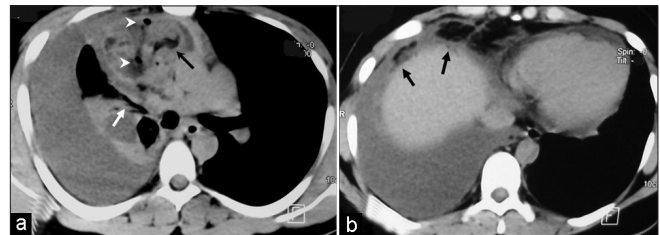

Figure 1 (a and b): Axial contrast enhanced CT scan shows a heterogeneous mass in the anterior mediastinum containing an area of fat (black arrow) and air pockets (arrow heads). The mass is closely abutting the middle-right lobe bronchus (white arrow). Gross pleural effusion with underlying lung collapse/consolidation is noted on the right side. A caudal section (b) shows freely floating fat tissue in the pleural fluid (arrows)

Access this article online

Quick Response Code:



Website:
www.ijmpo.org

DOI:
10.4103/0971-5851.99750

lung; the pleural fluid was thick and yellow and showed internal septations. The middle-right lobe bronchus was separate from the mass with no evidence of bronchial communication. Histopathological examination of the surgical specimen confirmed the diagnosis. The patient recovered uneventfully.

Case 2

A 15-year-old male presented with history of gradual onset dyspnoea on exertion for 6 months. There was no history of hemoptysis, fever, or cough. Patient was diagnosed to have an anterior mediastinal mass 3 years ago, but had refused surgery. Physical examination revealed volume loss of right hemithorax with decreased breath sounds and coarse crepitations. Chest radiograph revealed airspace opacity with air-bronchogram in right hemithorax [Figure 4a]. Chest radiograph which was taken 3 years earlier showed a well-defined mediastinal-based mass on the right side, silhouetting the ascending aorta, suggesting its anterior location [Figure 4b]. The lungs were normal. Contrast enhanced CT scan revealed a heterogeneous anterior mediastinal mass with areas of

soft tissue and fat density. The mass was extending into the adjacent right lung causing its consolidation with areas of fat density within consolidation. MRI was done prior to surgery that showed a fat intensity (hyperintense on T1 weighted images with suppression of signal on fat suppressed T1 weighted images) lesion in the anterior mediastinum involving the right lung with adjacent areas of consolidation [Figures 5a and b]. Diagnosis of mediastinal teratoma with intraparenchymal rupture was made. Patient was operated and right pneumonectomy was performed and histopathology confirmed imaging diagnosis.

DISCUSSION

Rupture of mediastinal teratoma is a rare complication, occurring in up to 36% of cases, most frequently into lung and the tracheobronchial tree, followed by pleura, pericardium, and great vessels.^[2-5] Patients may present with hemoptysis, chest pain, or expectorate hair or sebaceous material. Among the various hypotheses proposed to explain the possible mechanisms of rupture, the most commonly accepted theory is autolysis of the walls of the tumor by the digestive enzymes produced by tissues (pancreas, intestine, salivary gland) leading to rupture.^[6]

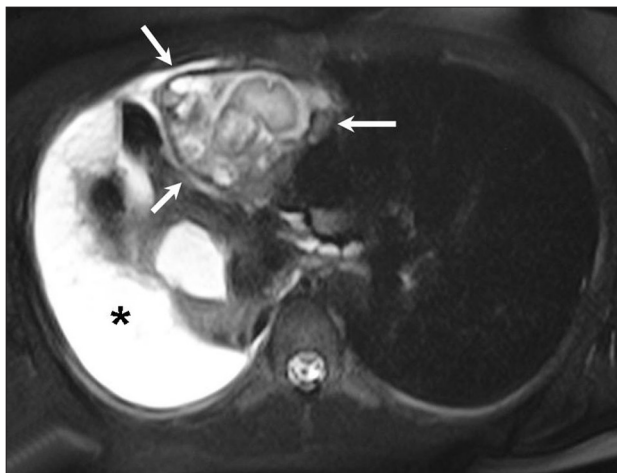

Figure 2: Axial T2-weighted image showing the mediastinal mass (arrows) with thick hypointense capsule and heterogeneous internal architecture. Right pleural effusion (*) is noted

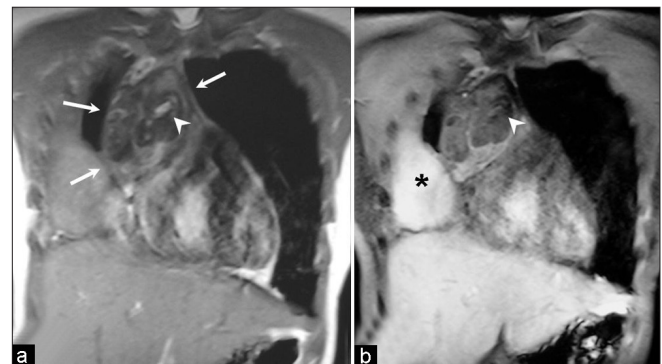

Figure 3: Coronal T1-weighted gradient echo images without (a) and with (b) fat saturation. The mediastinal mass (arrows) shows heterogeneous signal intensity. The hyperintense signal of fat (arrowhead) is suppressed on fat saturated image. Pleural effusion is also seen (*)

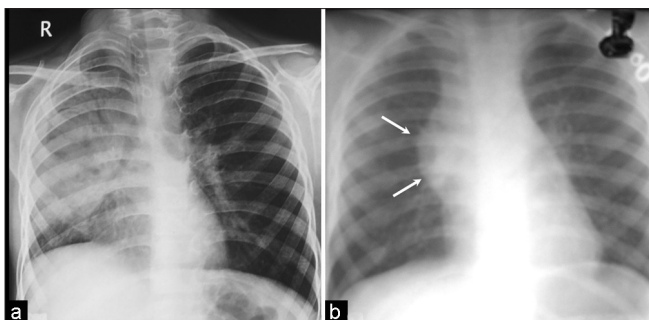

Figure 4: Chest radiograph (a) shows consolidation with air-bronchogram in the right lung. Chest radiograph (b) obtained 3 years ago demonstrates a well-defined anterior mediastinal mass on the right side (arrows). The right lung is normal

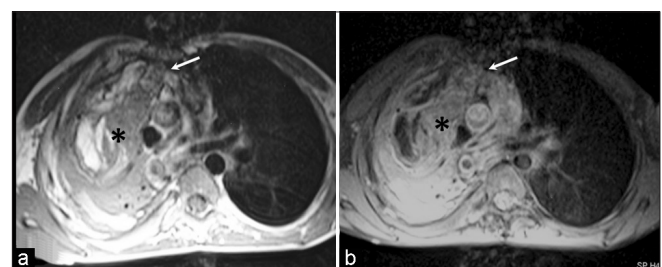

Figure 5: Axial T1 weighted (a) and T1 weighted-fat suppressed (b) images show a heterogeneous fat intensity (hyperintense on T1W and show suppression on fat suppressed T1W images) lesion in the anterior mediastinum (arrow) with extension into the right lung showing areas of consolidation (asterix)

Benign unruptured mediastinal teratoma appears as a homogeneous mass on CT scan. However, after rupture, it becomes inhomogeneous probably due to the development of secondary inflammatory reaction.^[7] Such a change in the appearance of the mass can also be depicted on MRI, as was seen in one of our cases. Other imaging findings of rupture include consolidation or atelectasis of adjacent lung and pleural or pericardial effusion. A fat-fluid level in the pleural effusion after rupture has also been reported.^[8] Ruptured teratomas may mimic the imaging findings of malignant teratomas like spiculated borders, thick capsule, heterogeneous contents, and obliteration of fat plane. Nevertheless, acute clinical presentation gives a clue to diagnose ruptured teratoma.

Ruptured components of the teratoma cause inflammation and secondary adhesions in the lung or pleural cavity. This makes surgery challenging and a preoperative diagnosis helps in judicious planning of the time and approach of surgery. In our cases, the tumors had both pleural and parenchymal rupture on imaging. Our preoperative diagnosis helped surgeons in better surgical planning.

In conclusion, spontaneous rupture of mediastinal teratoma is a rare complication. Heterogeneous appearance of the mass, changes in the surrounding lung, or effusion suggest rupture in an acute clinical scenario. A preoperative diagnosis is important for proper management of this rare but serious complication.

REFERENCES

1. Nichols CR. Mediastinal germ cell tumors. Clinical features and biologic correlates. *Chest* 1991;99:472-9.
2. Rosado-de-Christenson ML, Templeton PA, Moran CA. From the archives of the AFIP: Mediastinal germ cell tumors: Radiologic and pathologic correlation. *Radiographics* 1992;12:1013-30.
3. Yang CJ, Cheng YJ, Kang WY, Huang MS, Hwang JJ. A case of dermoid cyst ruptured into the lung. *Respirology* 2007;12:931-3.
4. Jothianandan K, Tibb AS, McLemore M, Keller S, Appel DW. An adult man presenting with hemoptysis caused by mature teratoma with rupture into the bronchus and pericardium and complicated by Hemophilus influenzae infection. *J Thorac Cardiovasc Surg* 2010;139:e104-7.
5. Sasaka K, Kurihara Y, Nakajima Y, Seto Y, Endo I, Ishikawa T, *et al.* Spontaneous rupture: A complication of benign mature teratomas of the mediastinum. *AJR Am J Roentgenol* 1998;170:323-8.
6. Suzuki H, Koh E, Hoshino I, Kishi H, Saitoh Y. Mediastinal teratoma complicated with acute mediastinitis. *Gen Thorac Cardiovasc Surg* 2010;58:105-8.
7. Choi SJ, Lee JS, Song KS, Lim TH. Mediastinal teratoma: CT differentiation of ruptured and unruptured tumors. *AJR Am J Roentgenol* 1998;171:591-4.
8. Yeoman LJ, Dalton HR, Adam EJ. Fat-fluid level in pleural effusion as a complication of mediastinal dermoid: CT characteristics. *J Comput Assist Tomogr* 1990;14:307-9.

How to cite this article: Madhusudhan KS, Sharma R, Gadodia A, Kumar A. Spontaneous rupture of benign mediastinal teratoma: A report of two cases. *Indian J Med Paediatr Oncol* 2012;33:123-5.
Source of Support: Nil, **Conflict of Interest:** None declared.

New features on the journal's website

Optimized content for mobile and hand-held devices

HTML pages have been optimized of mobile and other hand-held devices (such as iPad, Kindle, iPod) for faster browsing speed.

Click on **[Mobile Full text]** from Table of Contents page.

This is simple HTML version for faster download on mobiles (if viewed on desktop, it will be automatically redirected to full HTML version)

E-Pub for hand-held devices

EPUB is an open e-book standard recommended by The International Digital Publishing Forum which is designed for reflowable content i.e. the text display can be optimized for a particular display device.

Click on **[EPub]** from Table of Contents page.

There are various e-Pub readers such as for Windows: Digital Editions, OS X: Calibre/Bookworm, iPhone/iPod Touch/iPad: Stanza, and Linux: Calibre/Bookworm.

E-Book for desktop

One can also see the entire issue as printed here in a 'flip book' version on desktops.

Links are available from Current Issue as well as Archives pages.

Click on  View as eBook