

Immunomodulated anterior chemotherapy followed by concurrent chemoradiotherapy in locally advanced tongue cancer: An Institutional experience

Bappaditya Chhatui, Devleena,
Sanjoy Roy, Tapas Maji,
Debarshi Lahiri,
Jaydip Biswas

Department of Radiotherapy,
Chittaranjan National Cancer
Institute, Kolkata, West Bengal,
India

Address for correspondence:

Dr. Sanjoy Roy,
C/56, Survey Park,
Kolkata - 700 075, West
Bengal, India.
E-mail: sanjoyroy56@hotmail.com

ABSTRACT

Context: Sequential induction chemotherapy with cisplatin and 5-fluorouracil (PF) along with interferon-alpha2b and concurrent chemoradiation offers superior loco-regional control for locally advanced carcinoma of oral tongue. **Aims:** The study was designed to evaluate the beneficial role of induction PF chemotherapy and interferon-alpha2b followed by chemoradiation over definitive chemoradiation only for patients with locally advanced carcinoma of oral tongue. **Settings and Design:** Phase II randomized, prospective, open-labeled, single-institutional study. **Methods and Material:** Fifty patients were randomized into 2 arms. Arm A patients were treated with induction chemotherapy with PF regimen for 3 cycles and interferon alpha 2b, 3MU biweekly for 6 such followed by chemoradiation with cisplatin 30 mg/ m²/ week and external radiotherapy. Arm B patients received chemoradiation only, in the same dose schedule as in Arm A. Statistical analysis used: Chi-square test was done to find out the statistical correlation between the two arms. For plotting the disease-free survival (DFS) and overall survival (OS) for the two arms, Kaplan-Meier method was used. **Results:** The loco-regional response rate of patients treated with interferon containing induction chemotherapy followed by concurrent chemoradiation was superior to concurrent chemoradiation only. However the toxicities and treatment interruption were more in patients treated with induction chemotherapy. **Conclusions:** In locally advanced carcinoma of oral tongue, induction chemotherapy with cisplatin and 5-fluorouracil (PF) along with interferon alpha 2b followed by concurrent chemoradiation may produce superior loco-regional control with manageable toxicities that needs to be validated by more randomized trials with adequate number of patients.

Key words: Chemoradiation, immunotherapy, tongue cancer

INTRODUCTION

Cancer of oral cavity and lip accounts for 10.6% of all cancers in men and 4.7% in women of India. The estimated age-adjusted incidence rate was 7.5% for both sexes in the year 2010.^[1] The most common subsite for oral cavity cancer is tongue.

Tobacco and alcohol are known risk factors for carcinoma of the tongue and the effect of alcohol and tobacco seems

to be synergistic.^[2] Tobacco is consumed in various forms in India such as gutkha, zarda, kharra, mawa, and khaini. Researchers have found smoking to be an independent risk factor in 80-90% cases of oral cavity cancer.^[3] Cessation of smoking reduces the risk of cancer of the oral cavity by 30-50% depending on the period of quitting.^[4]

The preferred treatment option for locally advanced lesions (T3 N0) is surgery for primary and neck followed by external radiotherapy or concurrent chemoradiation (CRT). Patients presenting with T4a or N1-3 lesions are treated with surgery for primary and neck followed by CRT or radiotherapy alone. If the disease is unresectable, CRT is considered to be the standard management. Alternatively, induction chemotherapy followed by CRT is another valid option for the unresectable disease.

In CRT, where chemotherapeutic agents are used as radiation sensitizers, chemotherapy allows higher loco-

Access this article online

Quick Response Code:



Website:
www.ijmpo.org

DOI:
10.4103/0971-5851.151782

regional dose density and has demonstrated superior organ preservation, disease control, and survival in patients with advanced disease.^[5,6] However, CRT has also been shown to increase toxicity, particularly mucositis, and is not effective in eliminating distant metastases.^[5]

Induction chemotherapy with cisplatin and 5-fluorouracil (PF) was developed in late 1970s based on the finding that PF induction chemotherapy could eliminate the necessity for surgery while maintaining survival rates.^[7] The PF regimen was developed at Wayne State University, Detroit. Induction chemotherapy with PF has several benefits including high response rate, organ preservation, longer survival, systemic treatment, reduced tumor volume before definitive loco-regional treatment, better function, and intermediate assessment of response.^[8-10] The use of induction chemotherapy is based on the postulate that the drug delivery is expected to be better in untreated well vascularized tumors that micrometastatic disease would be nipped in the bud and the tumor shrinkage would occur before surgery/radiotherapy.^[11]

In the present study, interferon α -2b has been combined with cisplatin and 5-fluorouracil in a induction setting to modify the host response to tumor and to assess it indirectly by observing the subsequent tolerance to CRT and also by noting the response of the tumor.

The primary endpoint of the study was to observe the response and tolerance to treatment of the patients. The other parameter which was compared was the survival function within a period of study.

Hypothesis: To compare the outcome of two treatment modalities.

PATIENTS AND METHODS

The cases of carcinoma of oral tongue (clinically suspected or diagnosed) were evaluated in a joint clinic consisting of the surgical oncologist, medical oncologist, and radiation oncologist. After detailed history taking and clinical examination, relevant investigations were obtained which included pathological diagnosis, complete blood count (CBC), blood sugar, renal and liver function tests; straight X-ray of chest, contrast-enhanced computed tomography (CT) scan of oral cavity and ultrasonography of neck. Patients were staged clinically and radiologically as per American Joint Commission on Cancer (AJCC) (2002) guidelines.

The patients who were found to be suitable for inclusion (biopsy proven newly diagnosed and untreated locally advanced carcinoma of oral tongue: AJCC stage III-IVB, patients between 15 and 65 years of age, Karnofsky

performance status (KPS) of $>60\%$, having hemoglobin level >10 g/dL, total leukocyte count $>4,000$ /cmm, platelet count $>100,000$ /cmm, normal liver function test, and renal function test [RFT]) in the study were taken for voluntary participation after taking proper informed consent. The study was approved by Institutional Ethical Committee. After accrual, the patients were randomized into study arm and control arm.

Patients of study arm received induction chemotherapy containing cisplatin and 5-fluorouracil with interferon α -2b followed by cisplatin-based CRT. Three cycles of cisplatin and 5-fluorouracil were given at 3 weekly intervals. The dose of cisplatin was 70 mg/m² infused over 2 h on day 1, and that of 5-fluorouracil was 500 mg/m²/day in 72 h of continuous infusion (day 1 to day 3). Interferon α -2b was given at the dose of 3 MU subcutaneously, biweekly for 3 weeks. This was followed by CRT after 3 weeks of completion of induction chemotherapy with cisplatin at a dose of 30 mg/m² weekly for 6 weeks along with external beam radiotherapy (EBRT). The radiation was given in shrinking field technique, Phase I included primary tumor, enlarged lymph nodes and potential microscopic spread. As all the patients were clinically node-positive, all levels of neck nodes were included in Phase I. Spinal cord was shielded after 44 Gy and total radiation dose of 56 Gy in 28 fractions, 5 days a week, was given in Phase I. In Phase II, boost dose was given to primary with 2 cm margin and enlarged lymph nodes up to a total dose of 70 Gy in 35 fractions.

In control arm, patients received CRT only with cisplatin at a dose of 30 mg/m² weekly for 6 weeks along with EBRT, dosage schedule, and technique was same as the CRT in study arm.

Patients were monitored weekly clinically and with CBC and RFT done before each cycle of chemotherapy and weekly during CRT.

All patients had their first checkup at 1-month after completion of therapy and they were assessed in a joint clinic for response, clinically and radiologically (CT scan of the oral cavity and neck region) after 3 months of completion of treatment.

Patients who achieved complete response (CR) were enrolled for a follow-up program. Patients who had pathologically proved residual disease underwent surgical resection. Nodal dissection was done in patients who had residual nodal enlargement.

Statistical analysis

Chi-square test and also corrected Chi-square test were done to find out the statistical correlation between the two arms.

Furthermore, test of proportion (Z-test) was used to compare the proportions. For plotting the disease-free survival (DFS) and overall survival (OS) for the two arms, Kaplan-Meier survival curve was obtained. In case of disappearance of the disease confirmed at 12 weeks after completion of treatment, the cases were included in CR category whereas the cases who had at least 50% decrease in tumor size were included in partial response (PR) category. Progressive disease was defined as 25% increase in tumor size over a persistent disease.

RESULTS

A sample of 50 patients with power 82%, total of 50 patients with biopsy-proven diagnosis of carcinoma of oral tongue (Stage III-IVB) were enrolled in this study between September, 2008 and December, 2010. The clinical characteristics are presented in the table. There were no statistically significant differences found between the arms regarding age, sex, KPS, stage wise distribution, and tumor differentiation [Tables 1 and 2].

Acute toxicity

All patients completed full course of treatment, and none required reduction of dose reduction during therapy due to toxicity.

Nine patients of study arm and 10 patients of control arm had grade 2 anemia ($P = 0.76$). Majority of patients suffered from grade 1/2 leukopenia. One patient of study arm had grade 3 leukopenia ($P = 0.41$). Two patients of study arm and 1 of control arm had grade 3 nausea and vomiting, these patients required nasogastric tube feeding. No patients had grade 4 nausea and vomiting ($P = 0.11$).

All patients had suffered from skin reactions in the form of erythema, patchy or confluent moist desquamation. Five patients of study arm and 3 of control arm had grade 3 skin reactions ($P = 0.34$), whereas 12 patients of study arm and 9 of control arm had grade 3 mucositis ($P = 0.44$). Some patients needed narcotics for severe pain. Majority of the patients of both study and control arms had suffered from grade 2/3 dysphagia who needed nasogastric tube feeding and I.V. Fluids for correction of dehydration ($P = 0.43$).

The causes of interruption in treatment were mostly due to mucositis followed by leukopenia, anemia, nausea and vomiting, and skin reaction. For most of the patients of study arm, the duration of the interruption due to side-effects was more than 5 days. The difference was statistically significant when the number of patients having interruption of treatment up to 5 days was compared to that of more than 5 days between two arms ($P = 0.041$). However, the interruption was not more than 15 days in

any cases. Overall 23 patients of study arm and 12 patients of control arm had interruption during treatment [Table 3].

Response

In the study arm, 16 patients achieved CR (64%), and 9 patients had PR (36%). In the control arm, 13 patients achieved CR (52%) and 12 patients had PR (48%) ($P = 0.39$).

Table 1: Clinical characteristics

Characteristics	Study arm (n = 25) %	Control arm (n = 25) %	P
Age (years)			
Mean (range)	50.44 (32-65)	50.28 (19-65)	0.56
Sex			
Male	80	76	0.51
Female	20	24	
KPS %			
80	68	68	0.78
70	28	32	
60	4	0	
Stage wise distribution			
III	4	0	
IV	96	100	
Tumor differentiation			
Well-differentiated	36	40	0.77
Moderately differentiated	64	60	

KPS – Karnofsky Performance Status

Table 2: TNM staging distribution

T/N stage	No	N1	N2a	N2b	N2c	N3
Study arm						
T3	0	1	0	2	1	0
T4a	1	3	3	3	11	0
Control arm						
T3	0	0	0	2	4	0
T4a	0	5	0	4	9	1
Total	1	9	3	11	25	1

TNM – Tumor node metastasis

Table 3: Table of acute toxicities

Toxicity	Arm	Grade 1 (%)	Grade 2 (%)	Grade 3 (%)	Grade 4 (%)
Anemia	Study	20	36	0	0
	Control	4	40	0	0
Leucopenia	Study	60	4	4	0
	Control	56	20	0	0
Nausea and vomiting	Study	20	24	8	0
	Control	12	12	4	0
Skin reaction	Study	48	32	20	0
	Control	60	28	12	0
Mucositis	Study	16	36	48	0
	Control	20	44	36	0
Dysphagia	Study	20	44	36	0
	Control	24	52	24	0

The median follow-up measured from initiation of therapy was 15 months in both arms. At the end of the follow-up, 14 patients of study arm and 9 patients of control arm were found to be free of disease. Partial responders maintained their disease status with persistent disease (9 patients of study arm and 12 patients of control arm). Local recurrence among the complete responders was diagnosed in 2 patients of study arm and 4 patients of control arm. There was no incidence of distant metastasis in either arm [Table 4].

On a median follow-up of 15 months, 87% patients of study arm and 69% for the control arm had DFS. Survival benefit in disease-free condition was evident from following Kaplan-Meier survival curve, though the difference was not statistically significant [Log Rank 2.63, $df = 1$, $P = 0.104$; refer to Figure 2]. At the end of the same follow-up period, 5 patients of study arm and 10 patients of control arm had expired, plotted in the following OS curve. The difference in OS within the short follow-up period was not statistically significant ($P = 0.43$) [Figure 1].

DISCUSSION

Carcinoma of the tongue is the most common cancer of the oral cavity. Though early stage disease is potentially curable, majority of patients in India present in advanced stages, hence are inoperable with a worse prognosis. The

5-year relative survival rate for oral cavity cancer is 63% when all stages are combined.^[12] Initially, the treatment was focused on surgery with or without radiotherapy or radiotherapy alone for advanced and inoperable cancers of tongue. It has been found that 50-60% patients with advanced loco-regional squamous cell carcinoma of head and neck who are treated with surgery, radiotherapy, or both develop loco-regional recurrence within 2 years of primary treatment.^[13]

Hitt *et al.* studied the role of induction chemotherapy using Platinum/5fu (PF) or Taxane/Platinum/5Fu (TPF) followed by CRT versus CRT alone as first-line treatment of unresectable locally advanced head and neck cancer.^[14] Locoregional control (LRC) was 60.9% for induction chemotherapy/CRT arm versus 44.5% in CRT arm. Another study was done by Urba *et al.*,^[16] 2005 (Southwest Oncology Group [SWOG] study), used two cycles of induction chemotherapy followed by cisplatin-based CRT for patients with advanced carcinoma of base of tongue (BOT) and hypopharynx.^[15] For BOT, 23 out of 37 patients (62%) achieved histologic CR at primary site, another 5 patients (14%) achieved clinical CR at primary site. This study excluded patients with T4 tumor. Bhide *et al.* studied the role of sequential induction chemotherapy followed by radical CRT in the treatment of loco-regionally advanced head and neck cancer. They used cisplatin and 5-fluorouracil in induction chemotherapy and cisplatin in CRT. Local control, disease-specific survival and OS at 2 years were 71%, 68%, and 63%, respectively.^[16]

The present study compared two modalities of regimens for the treatment of locally advanced carcinoma of oral tongue:

- a. Sequential therapy consisting induction chemotherapy with cisplatin and 5-fluorouracil along with interferon α -2b followed by cisplatin-based CRT and

Table 4: Disease status at last follow-up

Disease status	Study	Control	Total	P
No disease (CR)	14	9	23	0.12
Persistent disease (PR)	9	12	21	0.41
Local recurrence	2	4	6	0.23
Distant metastasis	0	0	0	
Total	25	25	50	

CR – Complete response; PR – Partial response

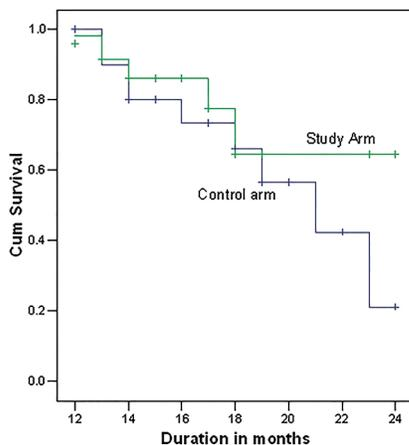

Figure 1: Overall survival

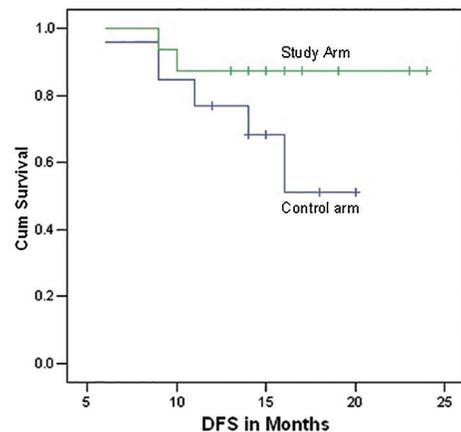

Figure 2: Disease free survival

- b. cisplatin-based CRT only. Interferon α -2b was included in the regimen for its role as a modulator of the immune system in the view that patients with carcinoma of the tongue are highly susceptible to immune deficiency.^[17] Interferon α -2b was intended to activate the entire immune system and mount a systemic and/or loco-regional antitumor response.

Grade 1/2 anemia occurred in 14 patients (56%) of study arm and 11 patients (44%) of control arm. There was no grade 3/4 anemia in either arm. Bhide *et al.* showed that grade 1/2 anemia was seen in 55% patients and grade 3 anemia in 1.5% patients. SWOG study reported grade 3/4 anemia in 26% patients for those who completed CRT.

One patient (4%) in our study arm had grade 3 leukopenia. Bhide *et al.* reported grade 3 leukopenia in 3% patients while the SWOG study reported 19% patients who received CRT developed grade 3/4 neutropenia.

Grade 3 nausea and vomiting occurred in two patients (8%) of study arm and one patient (4%) of control arm. Bhide *et al.* reported 4% incidence of grade 3/4 nausea and vomiting.

Skin reactions were observed in all patients. Grade 3 skin reactions were found in five patients (20%) of study arm and three patients (12%) of control arm. In the study of Bhide *et al.*, 23% patient had grade 3 skin reaction. Mucositis occurred in a significant number of patients of either arm. Grade 3 mucositis was found in 48% patients of study arm and 36% patients of control arm. Grade 3 mucositis was reported in 60% patients by Bhide *et al.* and 9% patients in SWOG study. Like mucositis, all patients had suffered from dysphagia. Grade 3 dysphagia occurred in nine patients (36%) of study arm and six patients (24%) of control arm. Bhide *et al.* reported grade 3 dysphagia in 72% patients.

Treatment duration varied significantly between the two arms. As per the treatment protocol the minimum treatment duration for patients of study arm was 16 weeks, and that of control arm was 7 weeks. The treatment duration was prolonged for 23 patients of study arm and 12 patients of control arm. For the majority of the patients, this delay was <10 days. Only 2 patients of study arm and one patient of control arm had protracted treatment of 11-15 days. The difference was statistically significant when the number of patients having interruption of treatment up to 5 days was compared to that of more than 5 days between two arms ($P = 0.041$). In the study arm, the chief reason for treatment interruption was mucositis (44%). The other reasons were dysphagia (36%), skin reaction (16%), anemia (12%), nausea and vomiting (8%), and leucopenia (4%). In

the control arm, the reasons of interruption were anemia (28%), mucositis (12%), skin reaction (12%), dysphagia (12%), leukopenia (12%), and nausea and vomiting (4%). In the SWOG study, 1 patient out of 37 cases of carcinoma of BOT could not complete induction chemotherapy due to toxicity and 1 patient out of 29 patients could not complete CRT due to development of metastasis. In the study of Bhide *et al.* 119 out of 129 patients completed full dose induction chemotherapy. There was no incidence of death related to toxicity during induction chemotherapy and CRT.

At the end of therapy, 16 patients of study arm (64%) and 13 patients of control arm (52%) achieved CR while 9 patients of study arm (36%) and 12 patients of control arm (48%) had PR.

Thus in the present work, the results are comparable with the results of the standard treatment and it is evident that sequential induction chemotherapy followed by CRT produces better response without any significant increase in toxicity than CRT alone.

In the study arm, 87% patients had DFS at last follow-up while in the control arm, 69% patients remained disease free. Local recurrence occurred in two patients (8%) of study arm and four patients (16%) of control arm. No incidences of distant metastases were found in either arm. The study by Bhide *et al.* reported LRC rates of 75% and 71% at 1 and 2 years, respectively. The estimated the 3-year PFS was 62% in the SWOG study for patients with cancer of BOT.

Thus, it can be inferred that induction chemotherapy with PF along with interferon α -2b followed by cisplatin-based CRT may prove to be a superior treatment modality for achieving better response for locally advanced carcinoma of oral tongue, however, the treatment interruption has to be minimized so that it can be completed within stipulated period.

CONCLUSION

The response rate of advanced carcinoma of oral tongue with interferon containing induction chemotherapy followed by concurrent CRT may be superior to concurrent CRT only. If the toxicity can be managed adequately and the treatment duration is restricted within the stipulated period, it may produce a significant response rate with survival benefit.

Sequential induction chemotherapy and concurrent CRT may offer superior LRC for advanced carcinoma of oral tongue with manageable toxicities that needs to be validated by randomized controlled trials with an adequate number of patients.

REFERENCES

1. Ferlay J, Shin HR, Bray F, Forman D, Mathers C, Parkin DM. GLOBOCAN 2008 v1.2. Cancer Incidence and Mortality Worldwide. IARC Cancer Base No. 10. Webversion/2008.
2. Blot WJ, McLaughlin JK, Winn DM, Austin DF, Greenberg RS, Preston-Martin S, *et al.* Smoking and drinking in relation to oral and pharyngeal cancer. *Cancer Res* 1988;48:3282-7.
3. Boyle P, Macfarlane GJ, Scully C. Oral cancer: Necessity for prevention strategies. *Lancet* 1993;342:1129.
4. Macfarlane GJ, Zheng T, Marshall JR, Boffetta P, Niu S, Brasure J, *et al.* Alcohol, tobacco, diet and the risk of oral cancer: A pooled analysis of three case-control studies. *Eur J Cancer B Oral Oncol* 1995;31B:181-7.
5. Adelstein DJ, Li Y, Adams GL, Wagner H Jr, Kish JA, Ensley JF, *et al.* An intergroup phase III comparison of standard radiation therapy and two schedules of concurrent chemoradiotherapy in patients with unresectable squamous cell head and neck cancer. *J Clin Oncol* 2003;21:92-8.
6. Jeremic B, Shibamoto Y, Milicic B, Nikolic N, Dagovic A, Aleksandrovic J, *et al.* Hyperfractionated radiation therapy with or without concurrent low-dose daily cisplatin in locally advanced squamous cell carcinoma of the head and neck: A prospective randomized trial. *J Clin Oncol* 2000;18:1458-64.
7. Rooney M, Kish J, Jacobs J, Kinzie J, Weaver A, Crissman J, *et al.* Improved complete response rate and survival in advanced head and neck cancer after three-course induction therapy with 120-hour 5-FU infusion and cisplatin. *Cancer* 1985;55:1123-8.
8. Domenge C, Hill C, Lefebvre JL, De Raucourt D, Rhein B, Wibault P, *et al.* Randomized trial of neoadjuvant chemotherapy in oropharyngeal carcinoma. French Groupe d'Etude des Tumeurs de la Tête et du Cou (GETTEC). *Br J Cancer* 2000;83:1594-8.
9. Paccagnella A, Orlando A, Marchiori C, Zorat PL, Cavaniglia G, Sileni VC, *et al.* Phase III trial of initial chemotherapy in stage III or IV head and neck cancers: A study by the Gruppo di Studio sui Tumori della Testa e del Collo. *J Natl Cancer Inst* 1994;86:265-72.
10. Monnerat C, Fairve S, Temam S, Bourhis J, Raymond E. End points for new agents in induction chemotherapy for locally advanced head and neck cancers. *Ann Oncol* 2002; 13:995-1006.
11. Stupp R, Weichselbaum RR, Vokes EE. Combined modality therapy of head and neck cancer. *Semin Oncol* 1994;21:349-58.
12. Posner MR, Herschock DM, Blajman CR, Mickiewicz E, Winquist E, Gorbounova V, *et al.* Cisplatin and fluorouracil alone or with docetaxel in head and neck cancer. *N Engl J Med* 2007;357:1705-15.
13. Hitt R, López-Pousa A, Martínez-Trufero J, Escrig V, Carles J, Rizo A, *et al.* Phase III study comparing cisplatin plus fluorouracil to paclitaxel, cisplatin, and fluorouracil induction chemotherapy followed by chemoradiotherapy in locally advanced head and neck cancer. *J Clin Oncol* 2005;23:8636-45.
14. Huguenin P, Beer KT, Allal A, Rufibach K, Friedli C, Davis JB, *et al.* Concomitant cisplatin significantly improves locoregional control in advanced head and neck cancers treated with hyperfractionated radiotherapy. *J Clin Oncol* 2004;22:4665-73.
15. Su YX, Zheng JW, Zheng GS, Liao GQ, Zhang ZY. Neoadjuvant chemotherapy of cisplatin and fluorouracil regimen in head and neck squamous cell carcinoma: A meta-analysis. *Chin Med J (Engl)* 2008;121:1939-44.
16. Urba SG, Forastiere AA, Wolf GT, Amrein PC. Intensive recombinant interleukin-2 and alpha-interferon therapy in patients with advanced head and neck squamous carcinoma. *Cancer* 1993;71:2326-31.
17. Seixas-Silva JA Jr, Richards T, Khuri FR, Wieand HS, Kim E, Murphy B, *et al.* Phase 2 bioadjuvant study of interferon alfa-2a, isotretinoin, and vitamin E in locally advanced squamous cell carcinoma of the head and neck: Long-term follow-up. *Arch Otolaryngol Head Neck Surg* 2005;131:304-7.

How to cite this article: Chhatui B, Devleena, Roy S, Maji T, Lahiri D, Biswas J. Immunomodulated anterior chemotherapy followed by concurrent chemoradiotherapy in locally advanced tongue cancer: An Institutional experience. *Indian J Med Paediatr Oncol* 2015;36:43-8.

Source of Support: Fully supported by Institution. **Conflict of Interest:** None declared.

Announcement

iPhone App



A free application to browse and search the journal's content is now available for iPhone/iPad. The application provides "Table of Contents" of the latest issues, which are stored on the device for future offline browsing. Internet connection is required to access the back issues and search facility. The application is Compatible with iPhone, iPod touch, and iPad and Requires iOS 3.1 or later. The application can be downloaded from <http://itunes.apple.com/us/app/medknow-journals/id458064375?ls=1&mt=8>. For suggestions and comments do write back to us.