



Impact of the Addition of Gemcitabine to Cisplatin-based Chemoradiotherapy on Survival in Locally-Advanced Cervical Cancer: A Retrospective Study in Acre

Vitoria Fernandes^{1,3} Lyvia Bessa² Rafael Teixeira² Liz Souza³ Luiz Henrique Freire^{1,3}

¹ School of Medicine, Federal University of Acre, Rio Branco, AC, Brazil

² High-Complexity Oncology Unit (UNACON), Acre State Hospital Foundation (Fundhacre) Rio Branco, AC, Brazil

³ Department of Public Health, Center for Health and Sports Sciences, Federal University of Acre, Rio Branco, AC, Brazil

Address for correspondence Vitória Fernandes, Federal University of Acre, BR-364, Km 04, Distrito Industrial, Rio Branco – AC, 69920–900, Brazil (e-mail: vitória.fernandes@sou.ufac.br).

Braz J Oncol 2026;22:s00451810446.

Abstract

Introduction Locally-advanced cervical cancer is prevalent in Brazil's Northern region, with limited therapeutic options. Combining chemotherapy and radiotherapy is the standard, but the role of the addition of gemcitabine to cisplatin-based regimens remains under investigation.

Materials and Methods The present retrospective observational cohort study included patients with locally-advanced cervical cancer treated from 2009 to 2016 at the High-Complexity Oncology Unit in the city of Rio Branco, state of Acre. A total of 54 patients were allocated into 2 groups: group 1 received cisplatin alone, and group 2 received cisplatin combined with gemcitabine, both concurrent with external-beam radiotherapy and high-dose-rate brachytherapy. Progression-free survival and overall survival were analyzed using the Kaplan-Meier method, log-rank test, and Cox regression to evaluate the prognostic factors.

Results At 36 months, the progression-free survival and overall survival rates were of 3.7% and 7.4% respectively in group 1, versus 37% for both outcomes in group 2. The hazard ratio for the progression-free survival was of 0.49 ($p = 0.02$), and for the overall survival, of 0.54 ($p = 0.05$). Group 2 presented a higher incidence of toxicities, including genitourinary events ($p = 0.0005$), peripheral neuropathy ($p = 0.03$), anemia grade ≥ 2 ($p = 0.02$), and neutropenia grade ≥ 3 ($p = 0.03$), although a detailed analysis was limited by the lack of standardization in the medical records.

Conclusion The addition of gemcitabine to cisplatin-based chemoradiotherapy improved progression-free survival in patients with locally-advanced cervical cancer. However, the benefit for overall survival was borderline, and increased toxicity was observed. Further prospective studies are warranted to confirm these findings.

Keywords

- ▶ clinical oncology
- ▶ chemotherapy protocol
- ▶ antineoplastic
- ▶ uterine cervical neoplasms

received
January 20, 2025
accepted after revision
May 19, 2025

DOI <https://doi.org/10.1055/s-0045-1810446>.
ISSN 2526-8732.

© 2026. The Author(s).

This is an open access article published by Thieme under the terms of the Creative Commons Attribution 4.0 International License, permitting copying and reproduction so long as the original work is given appropriate credit (<https://creativecommons.org/licenses/by/4.0/>)

Thieme Revinter Publicações Ltda., Rua Rego Freitas, 175, loja 1, República, São Paulo, SP, CEP 01220-010, Brazil

Introduction

Cervical cancer is a significant public health concern worldwide, ranking fourth in incidence and mortality among women in 2020.¹ In Brazil, it is the third most common malignancy in women and the leading cause of cancer-related death in the Northern region, with an estimated mortality rate of 9.07 per 100 thousand women.²

The International Federation of Gynecology and Obstetrics (Fédération Internationale de Gynécologie et d'Obstétrique, FIGO, in French) staging system guides prognosis and treatment decisions by evaluating the extent of tumor invasion in the cervix and adjacent tissues such as the vagina, bladder, and rectum, along with lymph node involvement and metastasis to distant organs.³⁻⁵ With these parameters, it is possible to choose the most effective treatment according to the stage of the disease, which may involve surgery, chemotherapy (CT), radiotherapy (RT) and immunotherapy.^{3,6}

Classically, according to the main treatment guidelines,⁷⁻⁹ for patients with locally-advanced cervical cancer (FIGO stages IB2-IVA), concurrent chemoradiotherapy (CRT) with cisplatin is the standard of care. This therapeutic approach yields approximately 10% of improvement in overall survival (OS) and progression-free survival (PFS) at 4 years compared with RT alone.^{9,10} Cisplatin, a potent drug that acts as a selective inhibitor of DNA synthesis,¹¹ is the option of choice for concomitant treatment because it yields similar benefits with lower toxicity than when associated with other chemotherapy drugs.^{9,10,12,13} Despite these advances, the outcomes remain suboptimal in many settings. Emerging evidence¹⁴⁻²⁰ suggests that the addition of gemcitabine to cisplatin-based CRT may enhance treatment efficacy.

Dueñas-González et al.¹⁵ reported a satisfactory response in phase-III studies with neoadjuvant CT with cisplatin and gemcitabine, followed by CRT, demonstrating improved outcomes with the addition of gemcitabine, including a 10% increase in PFS and an OS rate improvement at 12 months from 65% to 70%. Subsequent studies^{16-18,21} highlighted that the inclusion of neoadjuvant CT, although effective, exhibited a higher toxicity profile, with increased incidence of adverse effects such as nausea, myelosuppression, and peripheral neuropathy.

Given these considerations, there is a need to evaluate the effectiveness and tolerability of cisplatin and gemcitabine-based CRT in real-world settings, particularly in resource-limited regions. The present study aimed to compare the survival outcomes and toxicity profiles of patients with locally-advanced cervical cancer treated with cisplatin alone versus cisplatin plus gemcitabine at a high-complexity oncology center in the state of Acre, Brazil.

Materials and Methods

Study Design

The current was a retrospective observational cohort study based on the analysis of medical records. The study aimed to evaluate the survival outcomes and treatment-related toxicity in patients with locally-advanced cervical cancer undergoing CRT protocols with cisplatin 40 mg/m² alone or in combination

with gemcitabine 125 to 300 mg/m², administered weekly for 4 to 6 cycles, concurrently with external-beam radiotherapy (EBRT). No adjuvant chemotherapy was administered after the completion of radiotherapy in either group.

Radiotherapy Treatment

All patients received EBRT using cobalt-60 (Co60) at 1.25 MeV through a conformal technique, with a conventional fractionation regimen of 45 to 50.4 Gy delivered in 25 to 28 fractions. The CT was administered concomitantly with RT. Subsequently, high-dose-rate (HDR) brachytherapy was performed, delivering a total dose of 28 Gy to point A, divided into 4 insertions of 700 cGy per session, using an iridium-192 source.

Inclusion and Exclusion Criteria

The eligible patients were women diagnosed with cervical cancer (code C53 on the International Statistical Classification of Diseases and Related Health Problems, 10th Revision [ICD-10]), staged according to the 2009 FIGO classification system, treated at the High-Complexity Oncology Unit in Rio Branco, Acre, between 2009 and 2016. Patients were required to have undergone 4 to 6 cycles of CT with either cisplatin alone or cisplatin combined with gemcitabine, concomitant with RT.

The exclusion criteria were incomplete medical records or illegible documentation that precluded data analysis. Data were collected on demographic and clinical variables, including age at diagnosis, histological subtype, FIGO stage, treatment initiation date, CT regimen and number of cycles, toxicity of the CT, recurrence date, death date, and last follow-up date for surviving patients.

Toxicity Assessment

Hematologic toxicities, including anemia, neutropenia, and thrombocytopenia, were graded according to the Common Terminology Criteria for Adverse Events (CTCAE), version 5.0.²² Due to the lack of standardized descriptions in the medical records, the same classification system could not be consistently applied to non-hematologic toxicities, including gastrointestinal, genitourinary, and peripheral neuropathy events.

Statistical Analysis

The categorical variables were analyzed using frequency distributions. Group comparisons were performed using the Pearson's Chi-squared test or the Fisher's exact test, as appropriate. The continuous variables were analyzed using descriptive statistics (median and standard deviation values). The Kolmogorov-Smirnov and Shapiro-Wilk tests were used to assess normality. Depending on data distribution, comparisons were performed using either the Student's *t*-test or the Wilcoxon rank-sum test.

The PFS and OS probabilities were estimated using the Kaplan-Meier method. Survival differences between groups were compared with the log-rank test. The Cox proportional hazards regression model was used to calculate hazard ratios (HRs) and 95% CIs to evaluate the impact of the prognostic variables on survival outcomes.

Toxicity incidence rates between the two groups were compared using the Pearson's Chi-squared test or the Fisher's exact test. A significance level of $p < 0.05$ was adopted for all statistical analyses. All statistical procedures were performed using the IBM SPSS Statistics for Windows (IBM Corp.) software, version 20.0.

Results

Between 2009 and 2016, 54 patients with locally-advanced cervical cancer who underwent concurrent CRT were selected and divided into 2 groups for comparison. Group 1 ($n = 27$) received cisplatin alone, while group 2 ($n = 27$) received cisplatin combined with gemcitabine. By the time of data collection (March 2024), 43 of the 54 patients (79.6%) had died. The median follow-up was of 26.4 (range: 6.8–42.3) months.

According to the demographic data of the groups (►Table 1), the median age was of 46 years. Squamous cell carcinoma (SCC) was the most prevalent histological subtype, accounting for 51 patients (94.4%), while adenocarcinoma was only observed in 3 cases (5.6%). According to the 2009 FIGO staging, the most common stage at diagnosis was IIIB (64.8%), followed by IIB (20.4%). In the exploratory analysis of prognostic factors (►Table 2) for PFS and OS, patients with FIGO stages IIIA, IIIB, or IVA had an ~ 2.5-fold higher risk of death compared with those with earlier stages (HR_{PFS} : 2.12; 95%CI: 1.01–4.43; $p = 0.05$; HR_{OS} : 2.50; 95%CI: 1.15–5.46; $p = 0.02$).

The median PFS in group 2 was of 22.13 months (95%CI: 8.30–35.95; $p = 0.02$), compared with 13.68 months (95%CI: 8.88–18.48; $p = 0.02$) in group 1. At 36 months, the PFS rate was of 37% in group 2, while in group 1, it was of 3.7%. The HR

was of 0.49 (95%CI: 0.26–0.92; $p = 0.02$), indicating a 51% lower risk of disease progression or death in group 2 compared with group 1, with a statistically significant difference (►Fig. 1A).

The median OS in group 2 was of 27.05 months (95%CI: 6.63–37.63; $p = 0.051$), compared with 17.36 months (95%CI: 9.22–25.50; $p = 0.05$) in group 1. At 36 months, the OS rate was of 37% in group 2 and of 7.4% in group 1. The HR was of 0.54 (95%CI: 0.29–1.01; $p = 0.05$), showing no statistically significant difference in OS between the groups. However, group 1 showed a lower survival curve than group 2, with a 54% lower risk of death, although this difference was numerical and not statistically significant (►Fig. 1B).

The analysis of treatment-related toxicities (►Table 3) demonstrated statistically significant differences between the groups. Among hematologic toxicities, anemia was the most frequent, with higher rates of grade ≥ 2 anemia in group 2 ($p = 0.02$). Grade ≥ 3 neutropenia was also more common in group 2 ($p = 0.03$).

Regarding non-hematologic toxicities, genitourinary toxicity occurred more frequently in group 2 (66.7%) compared with group 1 (14.8%) ($p = 0.0005$). Peripheral neuropathy was significantly more frequent in group 2 as well (55.6% versus 11.1% in group 1; $p = 0.03$). No statistically significant differences were observed in terms of gastrointestinal toxicities between the groups ($p > 0.05$).

Discussion

The current study evaluated the survival of patients with locally-advanced cervical cancer treated with concurrent CRT using cisplatin and gemcitabine (group 2) compared with cisplatin monotherapy (group 1). The findings

Table 1 Comparison among variables and treatment groups

Variables	Total		Group 1		Group 2		<i>p</i> -value
	N = 54	%	N = 27	%	N = 27	%	
Age (years)							0.586
≤ 46	28	51.9	15	55.6	13	48.1	
> 46	26	48.1	12	44.4	14	51.9	
Histology							0.075
SCC	51	94.4	24	88.9	27	100.0	
Adenocarcinoma	3	5.6	3	11.1	–	7,27	
FIGO stage							0.295
IB	1	1.9	–	–	1	3.7	
IIA	2	3.7	1	3.7	1	3.7	
IIB	11	20.4	5	18.5	6	22.2	
IIIA	1	1.9	–	–	1	3.7	
IIIB	35	64.8	17	63.0	18	66.7	
IVA	4	7.4	4	14.8	–	–	

Abbreviations: FIGO, Fédération Internationale de Gynécologie et d'Obstétrique (International Federation of Gynecology and Obstetrics); SCC, squamous cell carcinoma.

Notes: *p*-value: Chi-squared test or the Fisher's exact test (significant *p*-value < 0.05); group 1: cisplatin; group 2: cisplatin and gemcitabine.

Table 2 Exploratory analysis of prognostic factors at 36 months

Variables	n	Progression-Free survival		Overall survival	
		Hazard ratio (95%VI)	p-value	Hazard ratio (95%CI)	p-value
Age (years)					
≤ 46	28	Reference		Reference	
> 46	26	1.331 (0.731–2.422)	0.350	1.398 (0.763–2.565)	0.278
Histology					
SCC	51	Reference		Reference	
Adenocarcinoma	3	0.838 (0.258–2.728)	0.770	0.493 (0.118–2.049)	0.330
FIGO Stage*					
IB-IIA	14	Reference		Reference	
IIIA-IVA	40	2.115 (1.009–4.433)	0.047	2.501 (1.147–5.457)	0.021
Recidivism					
No	44	Reference		Reference	
Yes	10	3.141 (1.487–6.636)	0.003	1.410 (0.672–2.958)	0.363
Treatment					
Group 1	27	Reference		Reference	
Group 2	27	0.496 (0.266–0.924)	0.027	0.544 (0.291–1.014)	0.055

Abbreviations: FIGO, Fédération Internationale de Gynécologie et d'Obstétrique (International Federation of Gynecology and Obstetrics); SCC, squamous cell carcinoma.

Notes: p-value: log-rank test (significant p-value < 0.05); group 1: cisplatin; group 2: cisplatin and gemcitabine.

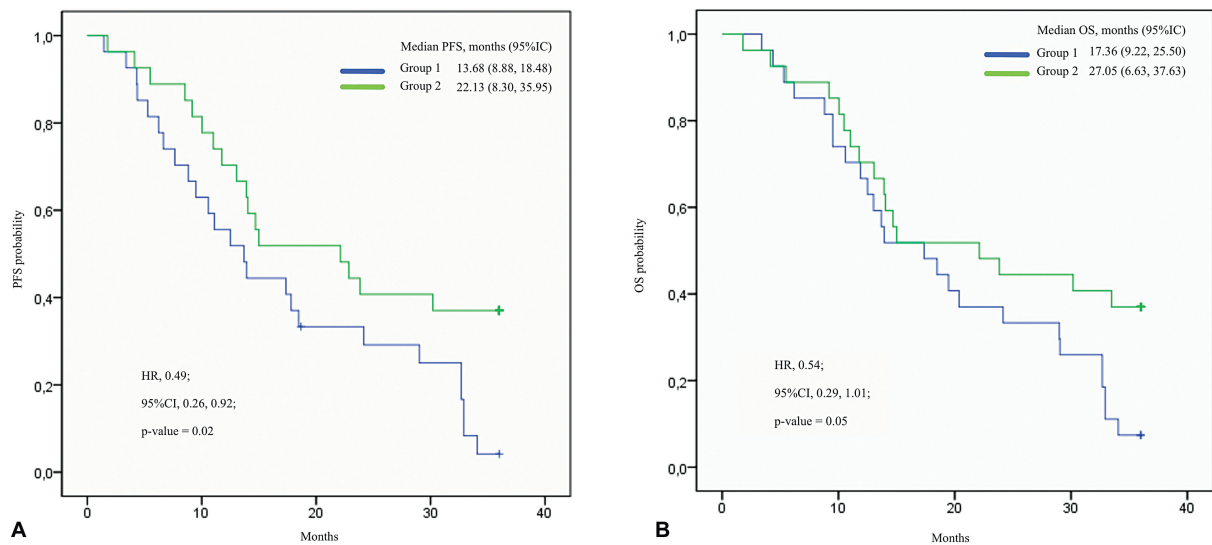

Fig. 1 Kaplan-Meier model to estimate progression-free survival (PFS) (A) and overall survival (OS) (B) as a function of the chemotherapy protocol used in patients with cervical cancer in Acre between 2009 and 2016.

Table 3 Frequency of acute toxicities associated with treatment

Toxicity	Group 1		Group 2		p-value
	N = 27	%	N = 27	%	
Hematologic					
Grade of anemia					
1	8	29.6	10	37.0	0.08
2	14	51.9	17	63.0	0.02
3	4	14.8	6	22.2	0.04
4	1	3.7	2	7.4	0.12
Grade of neutropenia					
1	6	22.2	8	29.6	0.09
2	10	37.0	14	51.9	0.03
3	5	18.5	7	25.9	0.02
4	1	3.7	2	7.4	0.10
Grade of thrombocytopenia					
1	3	11.1	4	14.8	0.15
2	4	14.8	6	22.2	0.05
3	2	7.4	3	11.1	0.03
4	0	0	1	3.7	0.20
Gastrointestinal	6	22.2	7	25.9	0.072
Genitourinary	4	14.8	18	66.7	0.0005
Peripheral neuropathy	3	11.1	15	55.6	0.03

Notes: Group 1: cisplatin; group 2: cisplatin and gemcitabine; grade of hematological toxicities according to the Common Terminology Criteria for Adverse Events (CTCAE) Toxicity Classification, version 5.0; it was not possible to use this classification in the other toxicities due to the lack of standardization in the records; p-value: Pearson's Chi-squared test or Fisher's exact test, as applicable.

demonstrate that the combined therapy reduces the risk of progression or death in PFS (HR: 0.49; 95%CI: 0.26–0.91; $p=0.02$). However, although patients in group 2 showed a lower risk of death and longer survival curves, the difference in OS was not statistically significant (HR: 0.54; 95%CI: 0.29–1.01; $p=0.05$).

These findings are consistent with those of previous studies, such as the one by Zarbá et al. (2003), a phase-I-II study that assessed the feasibility and efficacy of a weekly regimen with gemcitabine at 125 mg/m² plus cisplatin 40 mg/m² combined with EBRT for locally-advanced cervical cancer. Their results demonstrated that this combination was well tolerated, with manageable toxicity and an overall response rate of up to 86%.²⁰

Supporting these findings, the phase-III study by Dueñas-González et al.¹⁵ (2012) evaluated the efficacy of combining cisplatin with gemcitabine during CRT, followed by adjuvant CT with the same agents, in patients with locally-advanced cervical cancer. The study¹⁵ showed significant improvements in OS and PFS, particularly in patients with high tumor burden; specifically, the OS improved by 9.7 months and the PFS, by 8.4 months. However, it is important to emphasize that this trial reported a higher rate of treatment discontinuation and hospitalization due to toxicity, which limited the widespread adoption of the cisplatin and gemcitabine combination in the clinical practice.

Mell et al.¹⁸ (2020), in a phase I study, also demonstrated a positive response to treatment with gemcitabine-based regimens. However, Costa et al.¹⁴ (2019) did not observe statistically significant differences in PFS regarding the combination of cisplatin and gemcitabine compared with cisplatin monotherapy. Additionally, Hashemi et al.¹⁶ (2013) reported that, although the combination therapy improved the PFS, the increased toxicity profile limited its long-term efficacy, particularly in patients with poor performance status at baseline.

The high proportion of patients with advanced disease in the present study, particularly FIGO stage IIIB (64.8%), is consistent with data reported by Bhatla et al.³ (2019) and may partly explain the poor survival outcomes observed. Advanced stage at diagnosis is associated with poorer prognosis, which is further aggravated by the limited access to early detection and screening programs in resource-constrained regions such as Northern Brazil. Furthermore, the absence of advanced imaging for staging likely resulted in understaging of disease extent and suboptimal treatment planning.⁶

Another contributing factor is the quality of RT delivery in this cohort. All patients were treated with two-dimensional (2D) EBRT using a Co60 equipment, and three-dimensional (3D) conformal planning, but without image-guided radiotherapy (IGRT) or 3D brachytherapy. This limitation in RT

technology may have negatively impacted local control and survival outcomes, as highlighted in previous studies.^{3,7,8} Therefore, the lack of modern RT techniques should be considered a significant limitation to the current study, and it may affect the generalizability of the results.

Regarding treatment-related toxicities, the higher incidence of genitourinary toxicity in group 2 ($p = 0.0005$) may be attributed to the radiosensitizing effect of gemcitabine, which enhances the damage caused by RT to normal tissues, increasing the risk of radiation-induced cystitis and proctitis.^{4,7} Peripheral neuropathy was also significantly more frequent in group 2 ($p = 0.03$), suggesting a cumulative effect of gemcitabine on platinum-induced neurotoxicity.²¹

Hematologic toxicities were more prevalent in group 2, with a higher incidence of grade ≥ 2 anemia ($p = 0.02$) and grade ≥ 3 neutropenia ($p = 0.03$). These findings are consistent with those of studies¹² demonstrating that gemcitabine exacerbates cisplatin-induced myelosuppression, potentially impacting treatment tolerance. Although not statistically significant, the trend toward increased gastrointestinal toxicity ($p = 0.072$) may reflect the combined effects of CT, cobalt-based EBRT, and HDR brachytherapy, predisposing patients to late complications such as pelvic fibrosis and intestinal dysfunction.¹⁷ These findings underscore the importance of close monitoring and optimized supportive care during treatment, particularly in patients receiving intensified regimens. Efforts to personalize treatment based on patient characteristics, such as performance status and comorbidities, as recommended by recent guidelines from the European Society for Medical Oncology (ESMO) and the United States National Comprehensive Cancer Network (NCCN), may improve outcomes and minimize toxicity.^{7,8}

The demographic and clinical data of the patients in the present study, such as the predominance of SCC (94.4%) and the prevalence of FIGO stage IIIB (64.8%), are similar to those reported in the latest global statistics.^{2-4,6,12} These advanced-stage presentations reflect systemic issues in health-care access and early diagnosis in underserved regions. The findings highlight the need for improved screening programs, access to advanced imaging for staging, and investments in modern RT infrastructure to improve the outcomes for patients in these settings.

The methodological limitations to the current study include its retrospective design and the reliance on handwritten medical records, which introduced selection bias and data standardization issues. In particular, the limited sample size, of 54 patients, which was partly due to illegible documentation and missing data, hampered the robustness of the statistical analyses. Furthermore, the lack of standardized recording of non-hematologic toxicities restricted our evaluation of hematologic events, which were graded according to CTCAE version 5.0.²² The adoption of electronic medical record systems could mitigate these challenges by enhancing data quality and enabling more comprehensive analyses, thereby improving the generalizability of the findings. Future prospective studies with larger cohorts are warranted to validate and extend these results, as well as those of other studies.^{3,4,6,18,19,23}

In conclusion, the findings of the current study suggest that the combination of cisplatin and gemcitabine may improve PFS in patients with locally-advanced cervical cancer. Importantly, this benefit was observed in a context of limited RT resources specifically, in a setting using two-dimensional 2D EBRT with a Co60 equipment and 3D conformal planning, but without IGRT or 3D brachytherapy. However, the impact on OS remains unclear, with borderline statistical significance and increased toxicity in the combination group. Further prospective, randomized studies are warranted to confirm these results, identify patient subgroups most likely to benefit, and optimize treatment protocols to improve both survival and quality of life.

Authors' Contributions

VF: conceptualization; methodology; data curation; investigation; formal analysis; writing – original draft; writing – review and editing; visualization; project administration. LB: conceptualization; methodology; supervision; validation; writing – review. RT: conceptualization; methodology; supervision; validation; writing – review. LS: formal analysis; methodology; data curation; writing – review & editing. LHF: investigation; data curation.

Conflict of Interests

The authors have no conflict of interests to declare.

References

- Sung H, Ferlay J, Siegel RL, Laversanne M, Soerjomataram I, Jemal A, Bray F. Global Cancer Statistics 2020: GLOBOCAN Estimates of Incidence and Mortality Worldwide for 36 Cancers in 185 Countries. *CA Cancer J Clin* 2021;71(03):209–249. Doi: 10.3322/caac.21660
- Instituto Nacional De Câncer (INCA) Dados e números sobre câncer do colo do útero. Relatório Anual 2023. Available from: https://antigo.inca.gov.br/sites/ufu.sti.inca.local/files//media/document//dados_e_numeros_colo_22marco2023.pdf
- Bhatla N, Berek JS, Fredes MC, Denny LA, Grenman S, Karunaratne K, et al. Revised FIGO staging for carcinoma of the cervix uteri. *Int J Gynaecol Obstet* 2019;145(01):129–135. Doi: 10.1002/ijgo.12749
- Novaes PERS, Abrantes MAP, Viégas CMP Capítulo 1: Câncer de colo uterino. S.d. Available from: <https://www.inca.gov.br/sites/ufu.sti.inca.local/files/media/document/seminario-radioterapia-capitulo-um-cancer-de-colo-uterino.pdf>
- Saleh M, Virarkar M, Javadi S, Elsherif SB, Faria SdC, Bhosale P. Cervical Cancer: 2018 Revised International Federation of Gynecology and Obstetrics Staging System and the Role of Imaging. *AJR Am J Roentgenol* 2020;214(05):1182–1195. Doi: 10.2214/AJR.19.21819
- Hill EK. Updates in Cervical Cancer Treatment. *Clin Obstet Gynecol* 2020;63(01):3–11. Doi: 10.1097/GRF.0000000000000507
- Marth C, Landoni F, Mahner S, McCormack M, Gonzalez-Martin A, Colombo NESMO Guidelines Committee. Cervical cancer: ESMO Clinical Practice Guidelines for diagnosis, treatment and follow-up. *Ann Oncol* 2017;28(suppl_4):iv72–iv83. Doi: 10.1093/annonc/mdx220
- NCCN Clinical Practice Guidelines in Oncology. Cervical Cancer – Version 4. 2024. Available from: https://www.nccn.org/professionals/physician_gls/pdf/cervical.pdf
- Sociedade Brasileira de Oncologia Clínica (SBOC). Cancer treatment guidelines - Cervix. SBOC Conduct Guide. 2023. Available from: <https://sboc.org.br/images/Diretrizes-2023/pdf/Diretrizes-SBOC-2023-Colo-do-uterov20-FINAL.pdf>

- 10 Peters WA III, Liu PY, Barrett RJ II, Stock RJ, Monk BJ, Berek JS, et al. Concurrent chemotherapy and pelvic radiation therapy compared with pelvic radiation therapy alone as adjuvant therapy after radical surgery in high-risk early-stage cancer of the cervix. *J Clin Oncol* 2000;18(08):1606–1613. Doi: 10.1200/JCO.2000.18.8.1606
- 11 Neves AP, Vargas MD. Platinum (II) Complexes in Cancer Therapy. *Rev Virtual Quim* 2011;3(03):196–209. Doi: 10.5935/1984-6835.20110023
- 12 Gupta S, Maheshwari A, Parab P, Mahantshetty U, Hawaldar R, Chopra SS, et al. Neoadjuvant Chemotherapy Followed by Radical Surgery Versus Concomitant Chemotherapy and Radiotherapy in Patients With Stage IB2, IIA, or IIB Squamous Cervical Cancer: A Randomized Controlled Trial. *J Clin Oncol* 2018;36(16):1548–1555. Doi: 10.1200/JCO.2017.75.9985
- 13 Kim YS, Shin SS, Nam JH, Kim Y-T, Kim Y-M, Kim JH, Choi EK. Prospective randomized comparison of monthly fluorouracil and cisplatin versus weekly cisplatin concurrent with pelvic radiotherapy and high-dose rate brachytherapy for locally advanced cervical cancer. *Gynecol Oncol* 2008;108(01):195–200. Doi: 10.1016/j.ygyno.2007.09.022
- 14 Costa SCSd, Bonadio RC, Gabrielli FCG, Aranha AS, Genta MLND, Miranda VC, et al. Neoadjuvant Chemotherapy With Cisplatin and Gemcitabine Followed by Chemoradiation Versus Chemoradiation for Locally Advanced Cervical Cancer: A Randomized Phase II Trial. *J Clin Oncol* 2019;37(33):3124–3131. Doi: 10.1200/JCO.19.00674
- 15 Dueñas-González A, Orlando M, Zhou Y, Quinlivan M, Barraclough H. Efficacy in high burden locally advanced cervical cancer with concurrent gemcitabine and cisplatin chemoradiotherapy plus adjuvant gemcitabine and cisplatin: prognostic and predictive factors and the impact of disease stage on outcomes from a prospective randomized phase III trial. *Gynecol Oncol* 2012;126(03):334–340. Doi: 10.1016/j.ygyno.2012.06.011
- 16 Hashemi FA, Akbari EH, Kalaghchi B, Esmati E. Concurrent chemoradiation with weekly gemcitabine and cisplatin for locally advanced cervical cancer. *Asian Pac J Cancer Prev* 2013;14(09):5385–5389. Doi: 10.7314/apjcp.2013.14.9.5385
- 17 Li F, Mei F, Yin S, Du Y, Hu L, Hong W, Li J. Improving the efficacy and safety of concurrent chemoradiotherapy by neoadjuvant chemotherapy: a randomized controlled study of locally advanced cervical cancer with a large tumor. *J Gynecol Oncol* 2024;35(01):e10. Doi: 10.3802/jgo.2024.35.e10
- 18 Mell LK, Xu R, Yashar CM, McHale MT, Einck JP, Mayadev J, et al. Phase 1 Trial of Concurrent Gemcitabine and Cisplatin with Image Guided Intensity Modulated Radiation Therapy for Locoregionally Advanced Cervical Carcinoma. *Int J Radiat Oncol Biol Phys* 2020;107(05):964–973. Doi: 10.1016/j.ijrobp.2020.04.019
- 19 Wang CC, Chou HH, Yang LY, Lin H, Liou W-S, Tseng C-W, et al. A randomized trial comparing concurrent chemoradiotherapy with single-agent cisplatin versus cisplatin plus gemcitabine in patients with advanced cervical cancer: An Asian Gynecologic Oncology Group study. *Gynecol Oncol* 2015;137(03):462–467. Doi: 10.1016/j.ygyno.2015.03.046
- 20 Zarbá JJ, Jaremtchuk AV, Jazey PG, Keropian M, Castagnino R, Mina C, et al; GETICS (Grupo de Estudio, Tratamiento e Investigación del Cáncer del Sur) Argentina. A phase I-II study of weekly cisplatin and gemcitabine with concurrent radiotherapy in locally advanced cervical carcinoma. *Ann Oncol* 2003;14(08):1285–1290. Doi: 10.1093/annonc/mdg345
- 21 Mini E, Nobili S, Caciagli B, Landini I, Mazzei T. Cellular pharmacology of gemcitabine. *Ann Oncol* 2006;17(Suppl 5):v7–v1210.1093/annonc/mdj941
- 22 U.S. Department of Health and Human Services. Common Terminology Criteria for Adverse Events (CTCAE). Version 5.0. 2017. Available from: https://ctep.cancer.gov/protocoldevelopment/electronic_applications/docs/CTCAE_v5_Quick_Reference_5x7.pdf
- 23 Alencar FMd Análise de sobrevida das pacientes portadoras de câncer de colo uterino localmente avançado, tratadas com radioquimioterapia definitiva com esquema cisplatina/gemcitabina versus cisplatina semanal. [thesis (Master's in Sciences)]. São Paulo: Fundação Antônio Prudente; 2020. Available from: <https://accamargo.phlnet.com.br/MESTRADO/2020/FMAleucar/FMAleucar.pdf>