



Can Distalisation and Lateralisation Shoulder Angles in Reverse Arthroplasty Interfere with the Functional Results in Patients with Rotator Cuff Arthropathy?

Os ângulos de distalização e lateralização do ombro na artroplastia reversa podem interferir nos resultados funcionais em pacientes com artropatia do manguito rotador?

Tamara Dainotto¹ Diego Gómez¹ Glenda Ernst²

¹ Orthopaedic and Traumatology Department, Hospital Británico de Buenos Aires, Buenos Aires, Argentina

² Scientific Advisory Board, Hospital Británico de Buenos Aires, Buenos Aires, Argentina

Address for correspondence Tamara Dainotto, Hospital Británico de Buenos Aires, Perdriel 74. Buenos Aires, Argentina (e-mail: dainottotamara@gmail.com).

Rev Bras Ortop 2024;59(1):e93–e100.

Abstract

Objective: To evaluate the influence of radiographic values on clinical and functional results in patients treated with reverse arthroplasty for rotator cuff arthropathy (RCA) using a lateralized design.

Methods: A retrospective analysis was performed. Patient demographics were recorded, as well as preoperative and postoperative range of motion. Function was calculated using the Constant-Murley score both before and after the procedure. Pre and postoperative anteroposterior and axial radiographs of the affected shoulder were analysed. In the preoperative images, the following was calculated: acromiohumeral distance (AHD) and lateral humeral offset (LHO). Postoperative measurements included: AHD, LHO, distalization shoulder angle (DSA) and lateralisation shoulder angle (LSA). Linear regression and quadratic regression analysis was performed to determine their degree of association with final functional outcomes. By applying a quadratic regression analysis and ROC curves, the cut-off values were determined with respect to the above-mentioned angles and the VPP was calculated.

Results: The greater anterior elevation (AE) ranges were found with DSA between 40-45° and LSA among 80°- 90°, while better ABD was observed with LSA of 90-100°. Preoperative AHD was correlated to RE ($r_s:0.47$; $p:0.049$). Postoperative AHD was found to be in a directly proportional relationship with AE ($r_s:0.49$; $p:0.03$). Postoperative ABD

Keywords

- ▶ arthroplasty
- ▶ rotator cuff
- ▶ shoulder

Work developed at the Hospital Británico de Buenos Aires, Buenos Aires, Argentina.

received
October 26, 2022
accepted after revision
January 18, 2023

DOI <https://doi.org/10.1055/s-0044-1779609>.
ISSN 0102-3616.

© 2024. The Author(s).

This is an open access article published by Thieme under the terms of the Creative Commons Attribution 4.0 International License, permitting copying and reproduction so long as the original work is given appropriate credit (<https://creativecommons.org/licenses/by/4.0/>).

Thieme Revinter Publicações Ltda., Rua do Matoso 170, Rio de Janeiro, RJ, CEP 20270-135, Brazil

showed an inverse linear regression with preoperative AHD (r_s : -0.44, p :0.047). LSA and DSA were inversely related.

Conclusion: We found that a DSA between 40-45° and a LSA of 80-100° could lead to better range of motion regarding AE and ABD in patients with rotator cuff arthropathy treated with RSA.

Resumo

Objetivo: Avaliar a influência dos valores radiográficos nos resultados clínicos e funcionais em pacientes tratados com artroplastia reversa para artropatia do manguito rotador utilizando um desenho lateralizado.

Métodos: Foi realizada uma análise retrospectiva. Foram registradas as demografias dos pacientes, bem como o intervalo de movimento pré-operatório e pós-operatório. A função foi calculada usando a pontuação Constant-Murley tanto antes como depois do procedimento. Radiografias pré e pós-operatórias anteroposteriores e axiais do ombro afetado foram analisadas. Nas imagens pré-operatórias, foi calculado o seguinte: distância acromio-humeral (DAH) e offset lateral umeral (OLH). As medidas pós-operatórias foram incluídas: DAH, OLH, ângulo de distalização do ombro (ADO) e ângulo de lateralização do ombro (ALO). Foi realizada uma análise de regressão linear e regressão quadrática para determinar seu grau de associação com os resultados funcionais finais. Aplicando uma análise de regressão quadrática e curvas ROC, os valores de corte foram determinados em relação aos ângulos acima mencionados, e o valor preditivo positivo foi calculado.

Resultados: As maiores faixas de elevação anterior (EA) foram encontradas com ADO entre 40-45° e ALO entre 80-90°, enquanto melhor ABD foi observado com LSA de 90-100°. O DAH préoperatório foi correlacionado com RE (r_s :0.47; p :0.049). O DAH pós-operatório foi encontrado em uma relação diretamente proporcional com a EA (r_s :0.49; p :0.03). O ABD pósoperatório mostrou uma regressão linear inversa com o DAH pré-operatório (r_s : -0.44, p :0.047). O ALO e o ADO estavam inversamente relacionados.

Conclusão: Determinamos que um DSA entre 40-45° e um LSA de 80-100° poderia levar a uma melhor amplitude de movimento em relação à AE e ABD em pacientes com artropatia do manguito rotador tratados com RSA.

Palavras-chave

- ▶ artroplastia
- ▶ manguito rotador
- ▶ ombro

Introduction

The original design of the shoulder inverted arthroplasty (IA) by Grammont in 1985 for the treatment of rotator cuff arthropathy (RCA), consisted of medializing and distalizing the center of rotation of the glenohumeral joint to enhance the deltoid lever arm and thus achieve a higher range of anterior elevation (AE) and abduction (ABD).¹⁻³ These implants were associated with some specific complications, such as generation of scapular notches and neurological damage¹⁻³ that decreased thanks to the introduction of lateralized reversed shoulder arthroplasties (RSA) which also achieved a lower incidence of prosthetic dislocation and a greater range in rotations.⁴

Controversy exists regarding the ideal implant positioning to maximise range of motion and reduce the risk of complications. The debate is also present in relation to radiographic values and their influence on postoperative results.⁵ Numerous authors have tried to determine the ideal degree of lateralisation and distalisation in RSA, even though the methods have been considered too demanding

for daily clinical practice.⁵⁻⁸ Shoulder distalisation and lateralisation angles described by Boutsiadis et al.,⁸ which describe the humeral position in relation to the scapula, could represent reproducible tools and determinants of clinical results.

The aim of this study was to identify the radiographic values and to evaluate their influence on results in patients treated with RSA for RCA using a lateralized design with 135° of humeral inclination.

Methods

A retrospective analysis between January 2018 and January 2020 was performed. This article was approved by the Ethics Committee.

Patient Selection

The exclusion criteria were patients treated with medialized prostheses or with humeral inclination of 145° or 155°; concomitant presence of humeral head or glenoid fractures; absence of preoperative radiographs; revision surgeries;

Table 1 Measurements of radiographic values expressed in mean and standard deviation (SD)

	Mean (SD)	Rango	ICC	ICC 95% CI
Age (years)	72 (± 7.1)	61–84		
Pre AHD	7.27 mm (± 4.1)	1–16.2	0.96	(0.81–0.99)
Pre LHO	12.56 mm (± 5.8)	3–23.5	0.98	(0.95–0.99)
Pop AHD	25.6 mm (± 8.3)	12–46	0.97	(0.93–0.98)
Pop LHO	18.6 mm (± 7.3)	2–28.2	0.95	(0.89–0.97)
DSA	43.2° (± 6.8)	30–60	0.88	(0.53–0.96)
LSA	92.5° (± 10.1)	80–115	0.82	(0.62–0.92)
CMS	69.9 (± 7.8)	47–83		

Intraclass correlation coefficient for each measurement and its range are displayed.

Abbreviations: CI, confidence interval; CM, Constant-Murley score; DSA pop, distalisation shoulder angle; ICC, intraclass correlation coefficient; LSA, lateralisation shoulder angle; popAHD, postoperative acromiohumeral distance; pop LHO, postoperative lateral humeral offset; PreAHD, preoperative acromiohumeral distance; preLHO, preoperative lateral humeral offset.

insufficient follow-up and neuromuscular diseases. Included patients had a minimum follow up of 12 months and were treated for rotator cuff arthropathy (Hamada ≥ 3) with a lateralized prosthesis with 135° humeral inclination. They were 18 years old or more and had functioning deltoid.

Surgical Technique

The Arrow® lateralized prosthesis (FH Orthopaedics, Mulhouse, France) was used.

With the patient in a beach chair position, under plexus anaesthesia, a deltopectoral approach is performed, with complete insertional tenotomy of the subscapularis and section of the joint capsule. The humeral head is dislocated in maximum external rotation and the humeral osteotomy is performed with 20° of retroversion and 135° of inclination. Subsequently, the humeral canal is worked with increasing rasps until a sensation of cortical friction is obtained. The largest calibre rasp used is left in place to protect the proximal humerus during the glenoid tempo.

When performing the glenoid exposure, osteophytes and degenerative labrum are resected, optimising the view of the articular surface. Then, the articular cartilage is milled, preserving as much bone stock as possible. The implantation of the metaglene is carried out by projecting a lower inclination of 10° with a neutral version. Definitive fixation is done with two 5.5 mm compression screws. This system allows the use of 36, 39 or 42 mm glenospheres.

The definitive humeral component is placed uncemented, as long as the metaphyseal bone quality allows it. The size of the final polyethylene insert is then selected which as well as the size of the glenosphere, are decided according to the intraoperative deltoid tension and stability of the implant.

All patients are immobilised for 30 days with a Velpeau-type sling, starting passive mobility exercises one week after surgery and rehabilitation four weeks later.

Clinical Evaluation

Preoperative range of motion was analysed, as well as the postoperative range in the last control performed. Active mobility was evaluated in degrees with a goniometer in AE,

ER1, ABD and internal rotation (IR) with the hand on the back, recording the segment reached by the thumb as the maximum level according to the description of Greene and Heckman,⁹ and then punctuated as Levy et al.¹⁰

Deltoid's function was defined by the treating surgeon, according to the Daniel's motor scale, considering deltoid functioning when equating with a value of M5.¹¹

Function was calculated using the adapted Constant-Murley score for Argentinian population.¹²

Radiological Evaluation

Anteroposterior (AP) and axial radiographs of the affected shoulder, both preoperative and postoperative, were used. Considering the importance of correct positioning and radiological technique, all images were carried out by the same personnel with the same fluoroscope.

The measurements were determined in the AP projection by two researchers unaware of the clinical results with the Synapse 3d® software (Fujifilm Healthcare®), considering the interobserver average. Interobserver agreement was calculated by intraclass correlation coefficient (ICC). The power of ICC was considered when the agreement was > 0.8 . It was almost perfect in all measurements, as demonstrated in ►Table 1.

In the preoperative images, the following were calculated: acromiohumeral distance (AHD) and lateral humeral offset (LHO). Postoperative measurements included: AHD, LHO, DSA and LSA (►Fig. 1).

- For LSA (►Fig. 1A), taking three landmarks: superior border of the glenoid tubercle, the most lateral border of the acromion and the most lateral border of the greater tuberosity. A line will be drawn joining the superior glenoid tubercle with the most lateral border of the acromion. A second line connects this last point with the lateral border of the greater tuberosity. The angle between these two lines corresponds to the LSA.
- For DSA (►Fig. 1B), considering the superior border of the glenoid tubercle, the most lateral border of the acromion and the most superior border of the greater tuberosity,

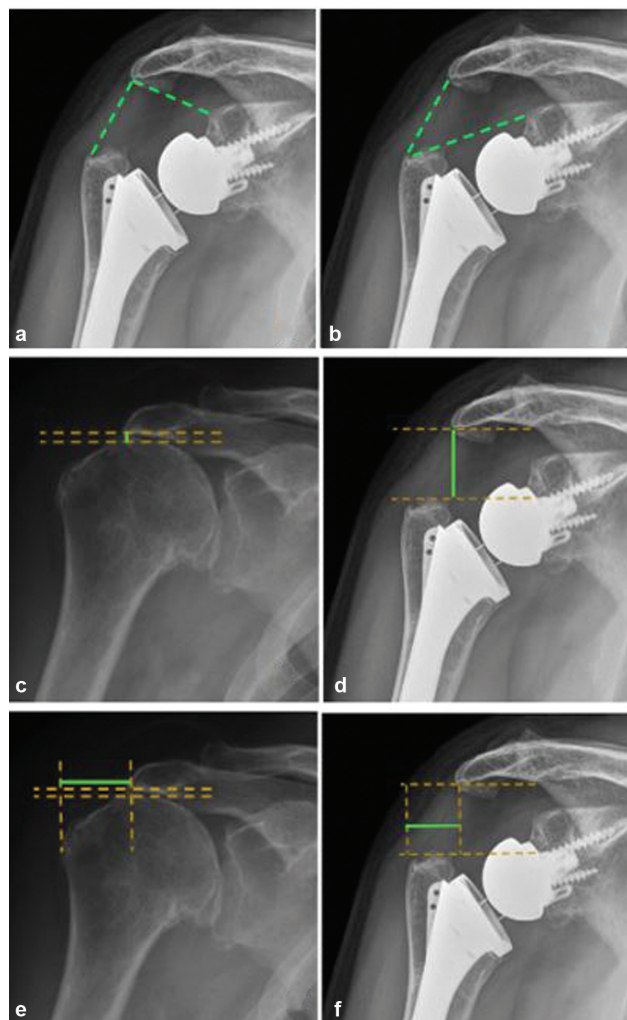

Fig. 1 Measurement descriptions. a) lateralisation shoulder angle; b) distalisation shoulder angle; c) preoperative acromiohumeral distance; d) postoperative acromiohumeral distance; e) preoperative lateral humeral offset; f) postoperative lateral humeral offset.

will be calculated by drawing a line from the most lateral border of the acromion to the superior glenoid tubercle and from this, another line to the most superior border of the greater tuberosity. The angle between these two lines corresponds to the DSA.

- AHD is measured by calculating the perpendicular distance between the most lateral portion of the acromion and a parallel line to the superior border of the greater tuberosity (►Fig. 1C-D).
- To calculate the LHO, the distance from the AHD line to a projection to the most lateral edge of the greater tuberosity is drawn (►Fig. 1E-F).

The Hamada and Fukuda classification¹³ was used to determine the degree of glenohumeral osteoarthritis.

Statistical Analysis

Continuous descriptive variables were expressed as mean, standard deviation and range. Qualitative variables were expressed as percentages. Linear regression analysis was performed to determine the degree of association between

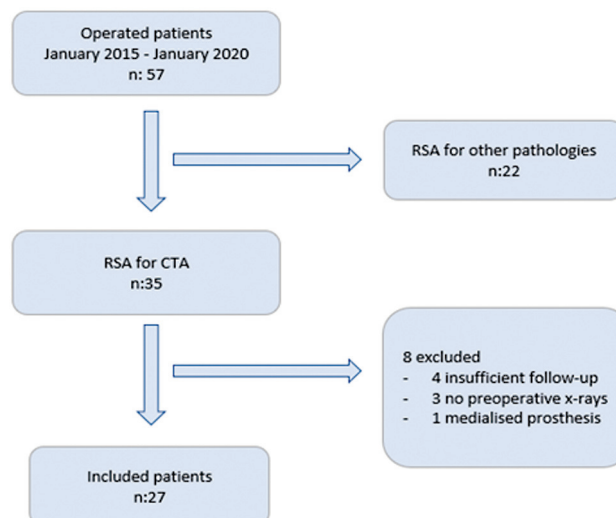

Fig. 2 Flowchart of included and excluded patients. RSA: reverse shoulder arthroplasty; CTA: cuff tear arthroplasty.

preoperative and postoperative angles and mobility. A quadratic regression analysis was applied and the area under the ROC curve AUC-ROC was used. We used cut-point value as the value whose sensitivity and specificity were closer to value of the AUC-ROC and absolute difference between sensitivity and specificity value was minimum. The cut-off values were determined with respect to the angles DSA and LSA. Graph Pad Prism 8.02 software and MedCalc12.0 were used.

Results

Patients

Out of 57 patients who went under RSA, 35 were diagnosed with RCA. Eight of them were excluded; it was impossible to obtain the radiographies of 3 patients, 4 of them had not enough follow-up, and a medialised prosthesis was used in the remaining one. (►Fig. 2). Twenty-seven patients with a mean age of 72.0 ± 7.1 were studied. (77.7% women, n: 21-20 right shoulders). We did not analyse range of motion (ROM) with regard to the size of the glenosphere, which was 36 mm in 24 cases and 39 mm in three cases. The time to follow-up survey was 19.3 ± 6.9 months postoperatively. Mean LSA was 92.5° ($85-115^\circ$) and that of DSA was 43.2° ($30-60^\circ$). The mean values of radiographic measurements are described in ►Table 1 as well as standard deviation, intraclass correlation coefficient and coefficient confidence intervals. Preoperative and postoperative mobility is registered in ►Table 2, showing significant differences between values except for the abduction ($p:0.56$).

Correlation Analysis

A directly proportional association was found between preoperative AHD and ER and RI ($r_s: 0.47$ and $r_s:0.44$, respectively); while there was a negative Pearson correlation with the ABD ($r_s: -0.44$). Between postoperative AHD and AE, a direct proportional Spearman association was observed ($r_s:0.49$). As evidenced in ►Table 3, no association was observed between the rest of studied angles.

Table 2 Preoperative and postoperative values regarding mobility

	Preoperative Mean (SD)	Postoperative Mean (SD)	p
Anterior elevation	90.21° (39.8°)	131.2° (32°)	0.0002
External rotation	12.3° (19.2)	35.2° (16.8°)	<0.0001
Internal rotation	L4-L5 (3.8) SD 2.2	L1-L3 (5.5) SD 2.4	0.013
Abduction	68.7° (31.9°)	87.1° (28.2°)	0.56

Linear Regression and Quadratic Component

Postoperative ER showed a positive linear regression with preoperative AHD (r^2 : 0.12). The addition of a quadratic component produced an increase in fit (r^2 : 0.3; p : 0.02) and with preoperative AHD values of 5 and 10 mm, the best ER angles were found (►Fig. 3a).

Postoperative AE showed a positive linear regression with postoperative AHD (r^2 : 0.24). The addition of a quadratic component produced a significant increase in fit (r^2 : 0.22; p : 0.02) with better postoperative AE angles among 18 and 38 mm of postoperative AHD (►Fig. 3b).

Postoperative ABD showed an inverse linear regression with preoperative AHD (r^2 : 0.19). The addition of a quadratic component produced an increase in fit (r^2 : 0.24; p : 0.02). The best ABD angles (90-160°) were found with preoperative AHD values between 5.7 and 13.5. (►Fig. 3c). Finally, there was found a negative Pearson correlation between LSA and DSA (r^2 : -0.38; p : 0.047) (►Fig. 3d) In all these cases a statistically significant relationship was found.

No quadratic component was found between the DSA and the AE; neither between LSA and ABD (r^2 : 0.05; p : 0.33), LSA and ER or LSA and IR, nor between postoperative AHD and ABD or postoperative LHO and ABD.

Area Under the Curve and Predictions

The area under the ROC curve AUC-ROC was used. A $DSA \leq 45^\circ$ can predict a postoperative AE $> 106^\circ$, with a sensibility (SE) of 73.7% (95% IC: 48.8-90.9) and specificity (SP) of 57.1% (95% IC: 29-96.3), with an area under the curve (AUC) of 64% (95% IC: 0.4-0.8). (►Fig. 4a). A $LSA \geq 86^\circ$ predicts an AE $> 106^\circ$ with an AUC of 0.6 (95% IC: 0.4-0.8) with a SE of 73.7% (95% IC: 48.8-90.9) and a SP of 57.1 (95% IC: 18-90.1) (►Fig. 4b). A $LSA > 80^\circ$ can predict ABD $> 76^\circ$ with 94,12% of SS and 50% of SP with AUC of 0.62 (95% IC: 0.4-0.8) (►Fig. 4c).

For DSA and ABD $> 76^\circ$ (►Fig. 4d) and DSA or LSA regarding ER $> 20^\circ$ (►Fig. 4e-4f), the AUC was fair at 0.62, 0,55 and 0.67 respectively, and the models were not statistically significant.

Table 3 Correlation analysis

PreAHD	r	p
AE	0.0004	0.99
ER	0.47	0.049
ABD	-0.44	0.047

(Continued)

Table 3 (Continued)

IR	0.44	0.046
CM	0.36	0.07
PreLHO	<i>r</i>	<i>p</i>
AE	-0.0025	0.9
ER	0.17	0.42
ABD	-0.04	0.86
IR	-0.43	0.04
CM	0.12	0.6
AHD	<i>r</i>	<i>p</i>
AE	0.13	0.5
ER	-0.05	0.8
ABD	25	0.9
IR	0.06	0.8
CM	0.06	0.7
ALH	<i>r</i>	<i>p</i>
AE	-8	0.7
ER	-0.14	0.49
ABD	0.25	0.2
IR	-0.24	0.28
CM	-0.3	0.13
PopADH	<i>r</i>	<i>p</i>
AE	0.49	0.03
ER	0.32	0.11
ABD	0.15	0.48
IR	-73	0.74
CM	0.35	0.08
PopLHO	<i>r</i>	<i>p</i>
AE	0.06	0.74
ER	-0.12	0.56
ABD	0.13	0.5
IR	-0.42	44
CM	0.02	0.9

Abbreviations: ABD: abduction; AE: active elevation; CMS: Constant-Murley score; DSA: distalisation shoulder angle; ER: external rotation; IR: internal rotation; LSA: lateralisation shoulder angle; popAHD: postoperative acromiohumeral distance; popLHO: postoperative lateral humeral offset; PreAHD: preoperative acromiohumeral distance; preLHO: preoperative lateral humeral offset.

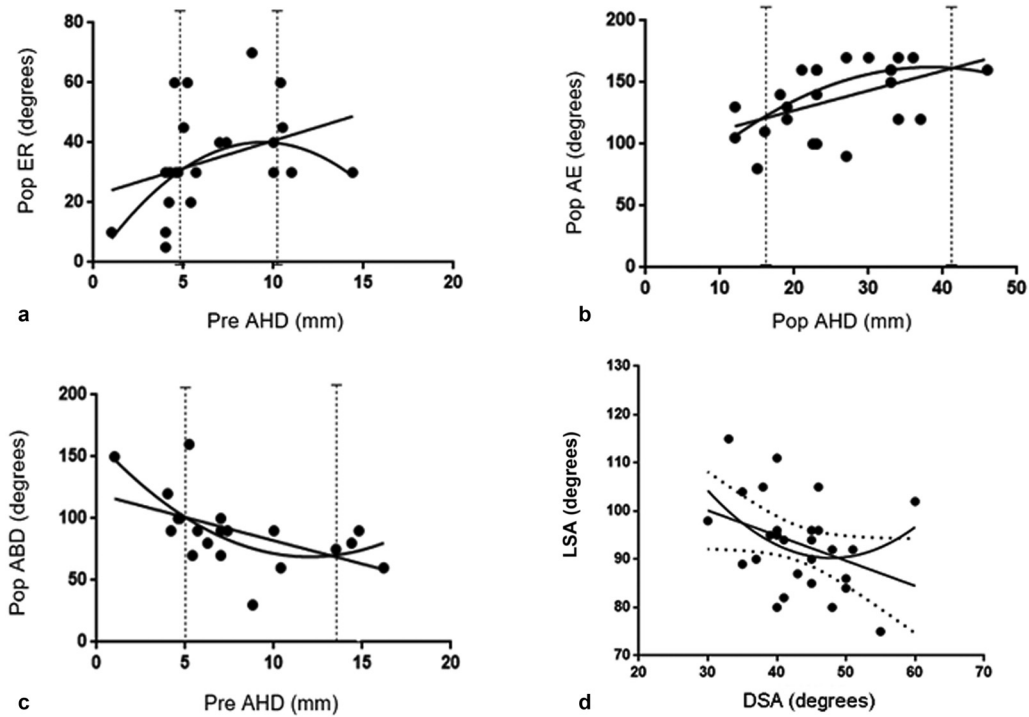

Fig. 3 Linear regression and quadratic component. a) between popER and preAHD; b) between pop AE and popAHD; c) between pop ABD and preAHD; d) between LSA and DSA. Pop ER: postoperative external rotation; preAHD: preoperative acromiohumeral distance; popAE: postoperative active elevation; popADH: postoperative acromiohumeral distance; LSA: lateralisation shoulder angle; DSA: distalisation shoulder angle.

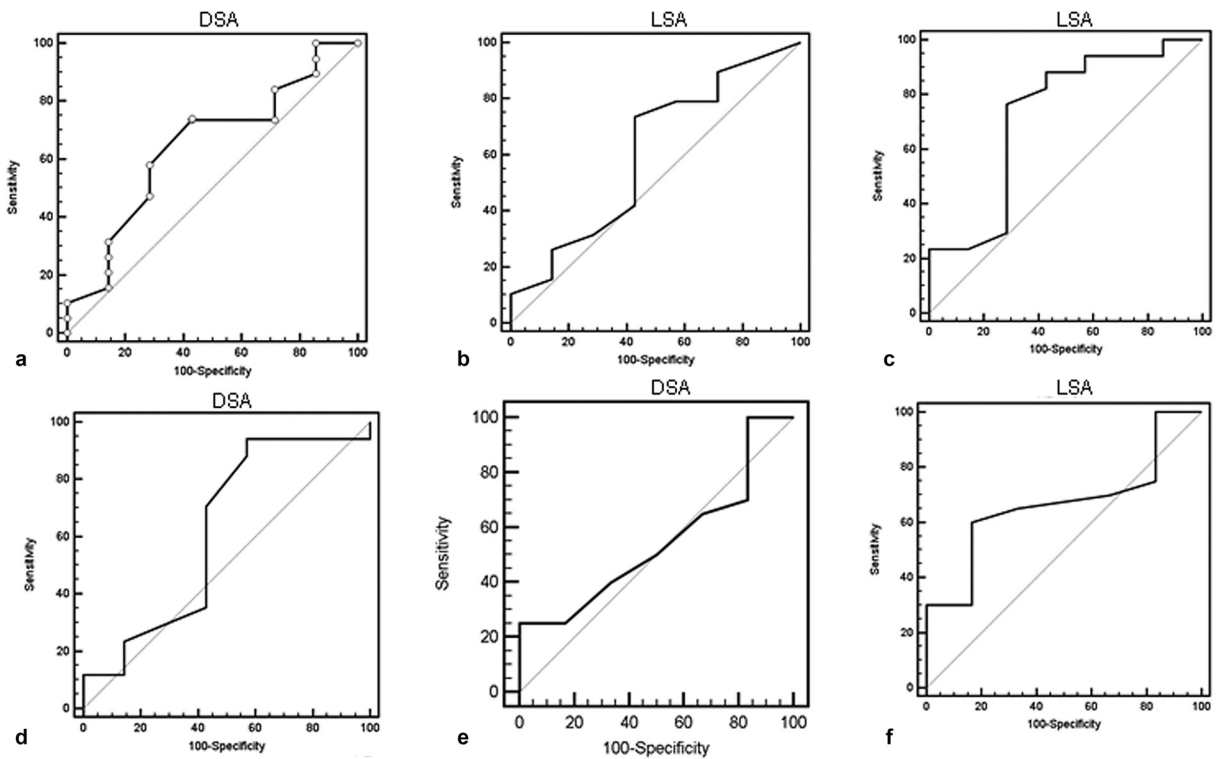

Fig. 4 ROC curves. a) DSA and AE >106°; b) LSA and AE >106°; c) LSA and ABD >76°; d) DSA and ABD >76°; e) DSA and ER >20°; f) LSA and ER >20°. DSA: distalisation shoulder angle; AE: active elevation; ABD: abduction; ER: external rotation; LSA: lateralisation shoulder angle.

Table 4 4a) DSA and AE > 106°; 4b) LSA and AE > 106°; 4c) LSA and ABD > 76°

4a.		
DSA (°)	VPP (%)	CI 95%
≤ 35°	72.7	18–99.1
≤ 40°	79.1	45.2–96.7
≤ 45°	80.1	54–95.1
≤ 50°	70.7	48.3–87.6
4b.		
LSA (°)	VPP (%)	CI 95%
≤ 80°	74.2	51.4–90.3
≤ 85°	80.6	54–90.1
≤ 90°	77.3	49–94.5
4c.		
LSA (°)	VPP (%)	CI 95%
≤ 90°	75.03	39.4–95.6
≤ 95°	84.8	58.4–97.5
≤ 100°	76.64	53.3–92.1

Abbreviations: ABD, abduction; AE, active elevation; CI, confidence interval; DSA, distalisation shoulder angle; LSA, lateralisation shoulder angle; VPP, predictive positive value.

The best AE values (>106°) are found with DSA between 40–45° and with LSA between 80–90°. Lower or higher values have lower PPV (→ **Tables 4a** y **4b**).

The best ABD values are found with LSA between 90–100°. Values below or greater have lower PPV (→ **Table 4c**).

Discussion

The main findings of this study were that in a lateralised RSA with a 135° humeral inclination ranges of AE >106° were found with DSA between 40–45° and LSA of 80–90°, while ABD > 76° was more frequently found with LSA 90–100°.

The first author who proposed the usage of DSA and LSA was Boutsiadis et al.,⁸ who included two different implant designs of 145° and 155° humeral inclination. Their findings were the existence of a positive linear regression with LSA and EA and a highest EA and ABD with a DSA between 40° and 65°, and the best values of RE with a LSA within 75°–100°.⁸ Berthold et al.,⁵ who also reported in 61 patients a correlation between AE and DSA among 40°–60° and LSA among 75°–95° using a 135° humeral inclination implant. Those results were similar to our study, where better EA was related to 40–45° of DSA and 80–90° of LSA. In our series we found LSA to be associated with better ABD when calculated between 90°–100°. In our knowledge, this is the first time that this relation is described.

We observed that AE > 106° could be predicted with a DSA between 40–45° of and with LSA between 80–90°. Those results can be compared to previous studies, where the lowest AE (<100°) was related to DSA <40° or >70°^{5,8} and with a LSA >95°.

As other authors^{14–16} we didn't find a cut-off DSA or LSA value for RE as Boutsiadis et al.⁸ did predicting an ER > 16° with a range of LSA between 75° and 95°. There was a directly proportional association between preoperative AHD, like Berthold described,⁵ with the better ranges of ER with distances of 5–10 mm. This radiographic measurement had an inverse association with ABD, finding values of 90–160° with AHD of 5.7 y 13.5 mm. As far as postoperative AHD is concerned, it was directly associated with AE. Its measurements between 18–38 mm were related to better ranges of AE. It was previously mentioned by Jobin et al.¹⁷ who found that patients with >135° of AE had a postoperative AHD > 38 mm in 90% of the cases, and less than 135° with a postoperative AHD < 38 mm in 45% of them. Lädermann et al.¹⁸ described a positive linear relationship between AHD and AE in a computer-based model. Berthold found a significant moderate correlation between RE and postoperative AHD,⁵ nevertheless our findings were not similar. To summarise, according to our results, the best ROM could be obtained with LSA between 80 and 100° and with a DSA >40° and ≤45°. Both LSA and DSA provide an estimation of the lateralisation and distalisation of the humerus after a RSA. Beltrame et al.¹⁵ found a direct relationship between LSA and lateralised RSA and between DSA and more distalised RSA. We identified a negative linear correlation between those angles, as Boutsiadis et al.⁸ and Beltrame et al.¹⁵ reported, which means there is a point in which too much distalisation leads to less lateralisation. Lateralisation has been demonstrated to increase postoperative AE and ER,¹⁹ by restoring the anatomic centre of rotation, optimising recruitment of remaining cuff muscle fibres and preserving the rotational moment of the ssc and teres minor, and also increasing the arm's moment of deltoid by 42%.^{7,20} EA could be influenced by lateralisation, deltoid's volume and comorbidities of patients²¹ even though there is still debate around this topic.¹⁶

Lateralisation of RSA can be generated whether at the glenoid or humeral side, or at both of them. With the BIO-RSA, there is only glenoid lateralisation,²² in contrast to the reverse Arrow.²³ In this series, LSA was between 80° and 110° for optimal implant lateralisation, as far as ER and ABD is concerned. Caution must be taken with excessive lateralisation due to risk of neuropraxia and acromial fracture.^{24,25}

Humeral distalisation allows to increase the tension in the deltoid muscle thus increasing AE.³ It is thought that the optimal humeral lengthening should be around 2cm,²⁶ however, excessive distalisation of the RSA could generate neurapraxia.²⁷

Resulting Constant-Murley score was 69.9 ± 7.8, in concordance with other authors, oscillating between 59 points in 45 patients at 40 months' follow-up, and 86 points using a lateralised implant after 10 years of follow-up.^{28,29} We did not find any relation between LSA or DSA with postoperative CM, in contrast to Boutsiadis et al.,⁸ who described a significant association between CM in the mobility section and LSA.

Limitations of our retrospective study were that the intraoperative status of the subscapularis was not documented in all cases. Also, the size of the glenosphere may

interfere with the ROM³⁰ which was not taken into account in this study. Another limitation was the small number of evaluated patients and the fact that radiographies, even if standardised, can show variances depending on patients positioning during imaging.

Conclusions

In this study we found that a DSA between 40–45° and a LSA of 80–100° could lead to better range of motion regarding AE and ABD in patients with rotator cuff arthropathy treated with RSA.

Financial Support

There was no financial support from public, commercial, or non-profit sources.

Conflict of Interests

The authors have no conflict of interests to declare.

References

- Grammont P, Trouilloud P, Laffay J, et al. Étude et réalisation d'une nouvelle prothèse d'épaule. *Rhumatol* 1987;39:407–418
- Grammont PM, Baulot E. Delta shoulder prosthesis for rotator cuff rupture. *Orthopedics* 1993;16(01):65–68
- Boileau P, Watkinson DJ, Hatzidakis AM, Balg F. Grammont reverse prosthesis: design, rationale, and biomechanics. *J Shoulder Elbow Surg* 2005;14(1, Suppl S):147S–161S
- Katz D, Valenti P, Kany J, Elkholti K, Werthel JD. Does lateralisation of the centre of rotation in reverse shoulder arthroplasty avoid scapular notching? Clinical and radiological review of one hundred and forty cases with forty five months of follow-up. *Int Orthop* 2016;40(01):99–108
- Berthold DP, Morikawa D, Muench LN, et al. Negligible Correlation between Radiographic Measurements and Clinical Outcomes in Patients Following Primary Reverse Total Shoulder Arthroplasty. *J Clin Med* 2021;10(04):809
- Greiner S, Schmidt C, Herrmann S, Pauly S, Perka C. Clinical performance of lateralized versus non-lateralized reverse shoulder arthroplasty: a prospective randomized study. *J Shoulder Elbow Surg* 2015;24(09):1397–1404
- Lädermann A, Denard PJ, Boileau P, et al. Effect of humeral stem design on humeral position and range of motion in reverse shoulder arthroplasty. *Int Orthop* 2015;39(11):2205–2213
- Boutsiadis A, Lenoir H, Denard PJ, et al. The lateralization and distalization shoulder angles are important determinants of clinical outcomes in reverse shoulder arthroplasty. *J Shoulder Elbow Surg* 2018;27(07):1226–1234
- Greene WB, Heckman JD. The clinical measurement of joint motion. Rosemont, Illinois: American Academy of Orthopaedic Surgeons; 1994:5–26
- Levy JC, Everding NG, Gil CC Jr, Stephens S, Giveans MR. Speed of recovery after shoulder arthroplasty: a comparison of reverse and anatomic total shoulder arthroplasty. *J Shoulder Elbow Surg* 2014;23(12):1872–1881
- Avers D. Técnicas de balance muscular. In: Daniels and Worthingham. Técnicas de exploración manual y pruebas funcionales New York: Elsevier; 2014:115–123
- Gómez D, Dainotto T, Moya D, Patiño JM. Traducción y adaptación transcultural del Constant-Murley Score al español de la Argentina. *RAAOT* 2022;87(04):579–592
- Hamada K, Fukuda H, Mikasa M, Kobayashi Y. Roentgenographic findings in massive rotator cuff tears. A long-term observation. *Clin Orthop Relat Res* 1990;(254):92–96
- Mahendraraj KA, Colliton E, Muniz A, Menendez ME, Jawa A. Assessing the validity of the distalization and lateralization shoulder angles following reverse total shoulder arthroplasty. *Semin Arthroplast JSES* 2020;30(04):291–296
- Beltrame A, Di Benedetto P, Cicuto C, Cainero V, Chisoni R, Causero A. Onlay versus Inlay humeral stem in Reverse Shoulder Arthroplasty (RSA): clinical and biomechanical study. *Acta Biomed* 2019;90(12-S):54–63
- Jeon YS, Rhee YG. Factors associated with poor active anterior elevation after reverse total shoulder arthroplasty. *J Shoulder Elbow Surg* 2018;27(05):786–793
- Jobin CM, Brown GD, Bahu MJ, et al. Reverse total shoulder arthroplasty for cuff tear arthropathy: the clinical effect of deltoid lengthening and center of rotation medialization. *J Shoulder Elbow Surg* 2012;21(10):1269–1277
- Lädermann A, Denard PJ, Collin P, et al. Effect of humeral stem and glenosphere designs on range of motion and muscle length in reverse shoulder arthroplasty. *Int Orthop* 2020;44(03):519–530
- Lädermann A, Tay E, Collin P, et al. Effect of critical shoulder angle, glenoid lateralization, and humeral inclination on range of movement in reverse shoulder arthroplasty. *Bone Joint Res* 2019;8(08):378–386
- Goetti P, Denard PJ, Collin P, Ibrahim M, Mazzolari A, Lädermann A. Biomechanics of anatomic and reverse shoulder arthroplasty. *EFORT Open Rev* 2021;6(10):918–931
- Werner BC, Wong AC, Mahony GT, et al. Causes of poor postoperative improvement after reverse total shoulder arthroplasty. *J Shoulder Elbow Surg* 2016;25(08):e217–e222
- Boileau P, Moineau G, Roussanne Y, O'Shea K. Bony Increased Offset-Reversed Shoulder Arthroplasty (BIO-RSA). *JBJS Essential Surg Tech* 2017;7(04):e37
- Valenti P, Sauzières P, Katz D, Kalouche I, Kilinc AS. Do less medialized reverse shoulder prostheses increase motion and reduce notching? *Clin Orthop Relat Res* 2011;469(09):2550–2557
- Bauer S, Corbaz J, Athwal GS, Walch G, Blakeney WG. Lateralization in Reverse Shoulder Arthroplasty. *J Clin Med* 2021;10(22):5380
- Paszicsnyek A, Jo O, Rupasinghe HS, et al. Factors Influencing Acromial and Scapular Spine Strain after Reverse Total Shoulder Arthroplasty: A Systematic Review of Biomechanical Studies. *J Clin Med* 2022;11(02):361
- Lädermann A, Williams MD, Melis B, Hoffmeyer P, Walch G. Objective evaluation of lengthening in reverse shoulder arthroplasty. *J Shoulder Elbow Surg* 2009;18(04):588–595
- Kim HJ, Kwon TY, Jeon YS, Kang SG, Rhee YG, Rhee SM. Neurologic deficit after reverse total shoulder arthroplasty: correlation with distalization. *J Shoulder Elbow Surg* 2020;29(06):1096–1103
- Boileau P, Watkinson D, Hatzidakis AM, Hovorka I. Neer Award 2005: The Grammont reverse shoulder prosthesis: results in cuff tear arthritis, fracture sequelae, and revision arthroplasty. *J Shoulder Elbow Surg* 2006;15(05):527–540
- Bacle G, Nové-Josserand L, Garaud P, Walch G. Long-term outcomes of reverse total shoulder arthroplasty. *J Bone Joint Surg Am* 2017;99(06):454–461
- Müller AM, Born M, Jung C, et al. Glenosphere size in reverse shoulder arthroplasty: is larger better for external rotation and abduction strength? *J Shoulder Elbow Surg* 2018;27(01):44–52