

Plasma Cell Neoplasm with Clear Cell Morphology—A Diagnostic Dilemma

Sudipta Naskar¹  Rekha V. Kumar²

¹ Department of Pathology, Sri Shankara Cancer Hospital and Research Centre, Bengaluru, Karnataka, India

² Department of Histopathology, Sri Shankara Cancer Hospital and Research Centre, Bengaluru, Karnataka, India

Address for correspondence Sudipta Naskar, MD, Department of Pathology, Sri Shankara Cancer Hospital and Research Centre, Bengaluru 560004, Karnataka, India
(e-mail: sdipataa@gmail.com; sunaskar@ucmsdu.onmicrosoft.com).

Ind J Med Paediatr Oncol 2024;45:163–164.

Keywords

- Clear cell plasmacytoma
- pleural cavity
- dilemma
- immunohistochemistry
- CD138

Apart from their usual morphology (eccentrically placed round to ovoid nuclei with cart-wheel-like chromatin, perinuclear halo and deep basophilic cytoplasm), very rarely plasma cells show varied appearances—signet-ring, pleomorphic, blastic, vacuolated, spindle cell, and clear cell.¹ Here, we present a case of plasmacytoma involving the right pleural cavity with unusual morphology and masquerading as a nonhematolymphoid neoplasm.

A 75-year-old woman presented with complaints of weakness, shoulder, and back pain with breathlessness. Magnetic resonance imaging (MRI) of the thoracic spine (►Fig. 1A) showed a heterogeneous lesion measuring $11.3 \times 2.5 \times 3.9$ cm in the right pleural cavity with involvement of the adjacent ribs, costovertebral joints, and infiltration of the right neural foramina in the T3 to T4 and T4 to T5 regions. The lesion showed low fluorodeoxyglucose (FDG) uptake on positron emission tomography-computed tomography (PET-CT) scan with standardized uptake value (SUV) max of 3.3.

Needle core biopsy of the lesion under ultrasound guidance was done. Histopathological examination revealed fibrocollagenous tissue and skeletal muscle bundles with neoplastic cells arranged in cords and sheets (►Fig. 1B). The

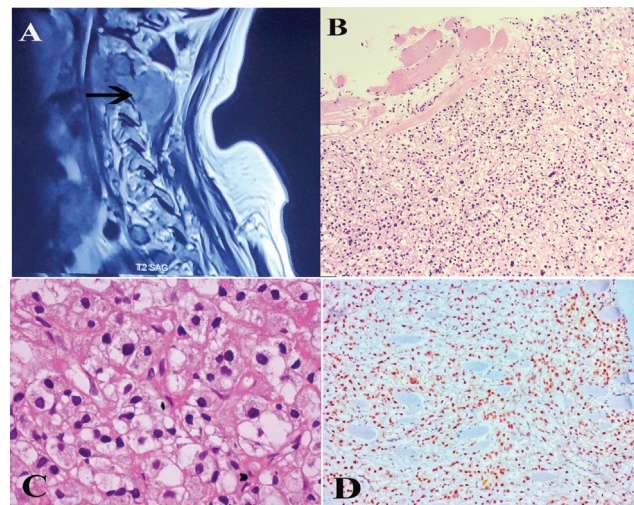

Fig. 1 (A) Magnetic resonance imaging of thoracic spine showing a large heterogeneous lesion involving the pleural cavity. (B) Hematoxylin and eosin (H&E) section shows skeletal muscle bundles with neoplastic cells arranged in cords and sheets, 200x magnification. (C) Individual cells showing ovoid nuclei with clumped chromatin and moderate amounts of vacuolated to clear cytoplasm, H&E 400x magnification. (D) Strong and diffuse nuclear staining for MUM1 immunostain, 200x magnification.

article published online
July 5, 2023

DOI <https://doi.org/10.1055/s-0043-1770786>.
ISSN 0971-5851.

© 2023. The Author(s).

This is an open access article published by Thieme under the terms of the Creative Commons Attribution License, permitting unrestricted use, distribution, and reproduction so long as the original work is properly cited. (<https://creativecommons.org/licenses/by/4.0/>)

Thieme Medical and Scientific Publishers Pvt. Ltd., A-12, 2nd Floor, Sector 2, Noida-201301 UP, India

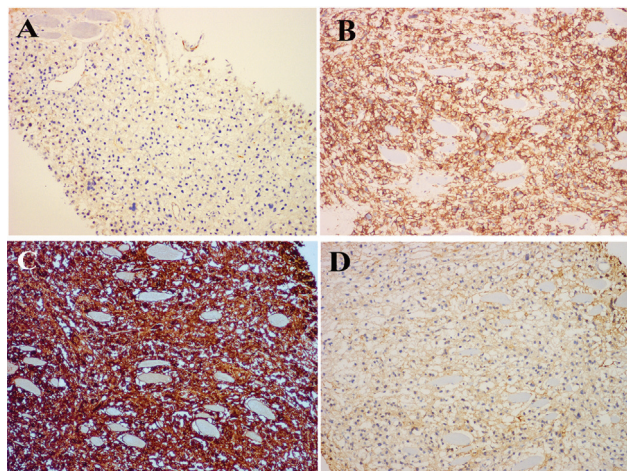

Fig. 2 (A) Pancytokeratin immunohistochemistry exhibiting no staining of the neoplastic cells, 100x magnification. (B) Strong and diffuse membranous staining for CD138 immunostain, 200x magnification. (C) Strong and diffuse cytoplasmic staining for lambda light chain immunohistochemistry (IHC); 200x magnification. (D) Kappa light chain IHC: No staining of the neoplastic cells, 200x magnification.

individual cells exhibited moderately pleomorphic ovoid nuclei with clumped chromatin and moderate amounts of vacuolated to clear cytoplasm (►**Fig. 1C**). A diagnosis of malignant neoplasm was rendered with differentials of mesothelioma, PEComa, clear cell renal cell carcinoma, and poorly differentiated carcinoma. Immunohistochemistry (IHC) with a panel of markers was performed.

The neoplastic cells were negative for pancytokeratin (►**Fig. 2A**), WT1, TTF1, PAX8, HMB45, S100, CD34, MelanA, desmin, caldesmon, SMA, SOX10, and TFE3. They showed strong and diffuse membranous staining for CD138 (►**Fig. 2B**), moderate and diffuse nuclear staining with MUM1 (►**Fig. 1D**), strong and diffuse cytoplasmic staining for lambda light chain (►**Fig. 2C**), and no cytoplasmic staining for kappa (►**Fig. 2D**); the cells also exhibited weak nuclear staining for estrogen receptor. A final diagnosis of

plasmacytoma was made. Further workup for multiple myeloma was advised but the patient succumbed soon after.

Clear to vacuolated cytoplasm, centrally placed nuclei with clumped chromatin and no perinuclear hof are extremely unusual in neoplastic plasma cells. To our knowledge, this is the first case with this morphology involving soft tissue. It has previously been hypothesized to be artifactual, pertaining to decalcification of bone marrow samples.^{2,3} However, our case involved biopsy of soft tissue that did not undergo decalcification. Švec et al hypothesized that accumulation of misfolded proteins and formation of autophagic vacuoles in neoplastic plasma cells can account for clear cell change.⁴

We, thus, recommend that this entity be kept in mind during the workup of a neoplasm with clear cell morphology in soft tissue and include study of light-chain restriction when other immunohistochemical markers are overlapping or noncontributory.

Conflict of Interest

None declared.

Acknowledgement

The authors would like to thank Dr. Sanjay Pai of Manipal Hospital, Yeswanthpur, Bengaluru, for his valuable opinion and advices.

References

- 1 Banerjee SS, Verma S, Shanks JH. Morphological variants of plasma cell tumours. *Histopathology* 2004;44(01):2–8
- 2 Kotru M, Sharma S, Agarwal S. Plasma cells in bone marrow - an artifactual change mimicking metastasis. *Indian J Hematol Blood Transfus* 2009;25(02):84–85
- 3 Pandey V, Khatib Y, Khade AL, Pandey R, Khare MS. Clear cell myeloma artefactual or real. *Indian J Pathol Microbiol* 2018;61(01):159–161
- 4 Švec A, Velenská Z, Jakša R, Kolečková E, Povýšil C. Clear cell myeloma. Report of two cases with comments on morphogenesis and ubiquitin expression. *J Hematop* 2010;3(04):155–160