



Acute Pulmonary Edema with Paradoxical Desaturation after Salbutamol due to Venous Air Embolism during an Awake Craniotomy: A Diagnostic Challenge

Amy H. S. Kong¹ Peter Y. M. Woo² Wilson M. Y. Choo¹ Desiree K. K. Wong²

¹ Department of Anaesthesiology and Operating Theatre Services, Kwong Wah Hospital, Hong Kong

² Department of Neurosurgery, Kwong Wah Hospital, Hong Kong

Address for correspondence Amy H. S. Kong, MBChB, FHKCA, FHKAM, FANZCA, Department of Anaesthesiology and Operating Theatre Services, Kwong Wah Hospital, Hong Kong (e-mail: konghsa@ha.org.hk).

J Neuroanaesthesiol Crit Care 2022;9:135–138.

A 75-year-old non-smoker with good past health underwent an awake craniotomy for motor mapping and glioblastoma resection. During the procedure, she was sedated by intravenous propofol and remifentanyl using target-controlled infusion (TCI) with bispectral index monitoring (target: 70–80). The effect-site drug concentrations were titrated between 1 and 2 µg/mL and 0 to 1 ng/mL, respectively. The patient was placed in a semi-sitting position (30-degree head up).

The patient's systolic blood pressure dropped slightly after the start of sedation; her other vital signs remained normal (► Fig. 1). Within 10 minutes after bone flap removal, the patient coughed briefly followed by a transient drop in SpO₂ to 78% and end tidal CO₂ (EtCO₂) to 1.7 kPa. Because her SpO₂ and EtCO₂ promptly improved after applying jaw thrust and nasopharyngeal airway, this episode was attributed to deep sedation. Sedation was stopped and the patient was asymptomatic after regaining consciousness.

Sixty minutes later, during brain mapping, a gradual decline in SpO₂ to 92% was observed with no reduction in EtCO₂. The patient remained asymptomatic with no clinical seizures and no epileptogenic activity noted during electrocorticography.

Toward the end of tumor resection, a second precipitous drop in SpO₂ to 80% associated with tachypnea occurred. The patient remained conscious and denied any chest pain. Chest auscultation revealed bilateral expiratory wheezing. Despite increasing her oxygen supplementation and administering salbutamol, her SpO₂ further decreased to 70%. Her SpO₂

improved to 90% only when 100% oxygen was delivered via a non-rebreathing mask. Her arterial blood gas (FiO₂: 1.0) showed that the PaO₂ and PaCO₂ levels were 7.7 kPa and 5.05 kPa, respectively. This episode was accompanied by transient hypotension (SBP: 80 mmHg) that responded to intravenous crystalloid bolus infusion. Intraoperatively, 1700 mL of crystalloids was administered with an urine output of 1200 mL over 6 hours and blood loss of 200 mL.

The operation was rapidly completed after this latest third episode of oxygen desaturation. A postoperative ECG showed normal sinus rhythm without acute changes. Transthoracic echocardiography showed an undilated right ventricle with a collapsed inferior vena cava, reflecting the absence of pulmonary hypertension. A chest X-ray (► Fig. 2) showed diffuse pulmonary infiltrates. Her serum troponin T level was slightly elevated (41 ng/L) and was normalized within 24 hours. An urgent CT pulmonary angiogram (► Fig. 2) showed diffuse pulmonary edema and bilateral pleural effusion without evidence of arterial embolism.

Postoperatively, the patient experienced full recovery with only supportive management, i.e., oxygen supplementation and chest physiotherapy, and was discharged home 8 days later.

This case illustrates the unique diagnostic challenges of determining the cause for oxygen desaturation during an awake craniotomy. At first, this was attributed to deep sedation as improvement was observed after upper airway maneuvers were applied coupled with sedative cessation. However, when desaturation recurred, we turned our

published online
May 5, 2022

DOI <https://doi.org/10.1055/s-0042-1744403>.
ISSN 2348-0548.

© 2022. Indian Society of Neuroanaesthesiology and Critical Care. All rights reserved.

This is an open access article published by Thieme under the terms of the Creative Commons Attribution-NonDerivative-NonCommercial-License, permitting copying and reproduction so long as the original work is given appropriate credit. Contents may not be used for commercial purposes, or adapted, remixed, transformed or built upon. (<https://creativecommons.org/licenses/by-nc-nd/4.0/>)

Thieme Medical and Scientific Publishers Pvt. Ltd., A-12, 2nd Floor, Sector 2, Noida-201301 UP, India

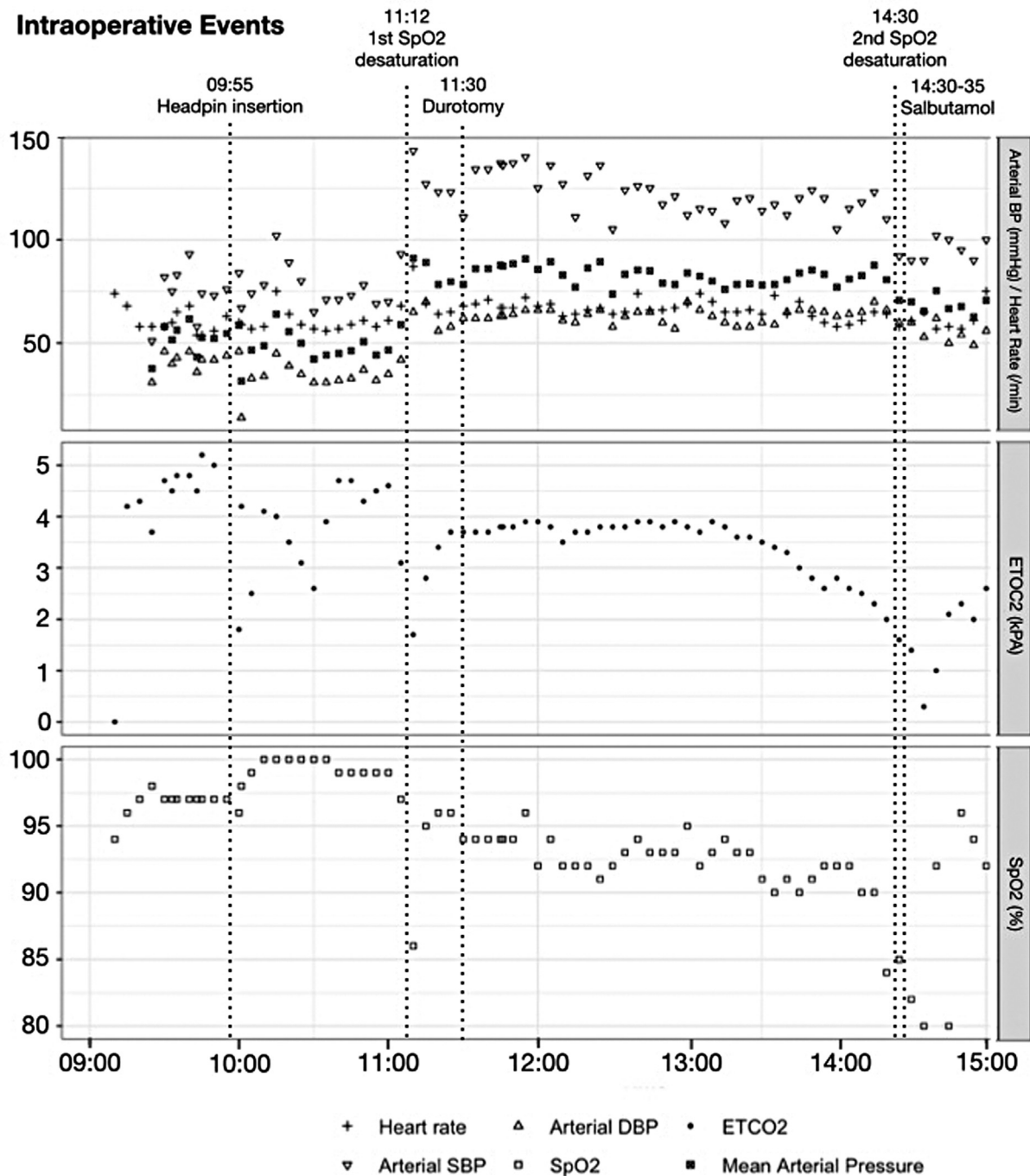

Fig. 1 Intraoperative vitals.

attention to other causes, especially when the situation was exacerbated after the administration of salbutamol.

Negative pressure pulmonary edema due to airway obstruction was first considered; however, it was ruled out due to the patient's initial rapid clinical recovery. Neurogenic pulmonary edema, acute lung injury due to aspiration or hospital-acquired pneumonia, anaphylaxis, acute asthmatic attack, and cardiogenic pulmonary edema due to diastolic heart failure were differential diagnoses; however, these were excluded due to the absence of associated clinical signs and unsupportive investigation results (→Fig. 3). In addition, none of these diagnoses could explain

the paradoxical oxygen desaturation observed after salbutamol administration.

Therefore, through a process of elimination, we believe the patient's intraoperative deterioration was due to persistent low-level venous air embolism (VAE). VAE presenting with bronchospasm is uncommon.¹ It was hypothesized that bronchoconstriction develops due to low-level persistent air emboli, resulting in regional alveolar hypocapnia and vagal reflex stimulation caused by inflammatory mediators.² Bronchoconstriction resulting from unilateral pulmonary artery occlusion could improve V/Q matching, which may explain why salbutamol produced a paradoxical drop in SpO₂

due to bronchodilation of hypocapnic regions.³ The pathophysiology of VAE-induced pulmonary edema is incompletely understood; however, it was proposed that similar to bronchoconstriction, the production of inflammatory mediators induces acute respiratory distress syndrome.⁴ The continued evolution of this post-embolism inflammatory cascade could also be the reason for the patient's second and more severe deterioration.

Typical VAE presenting symptoms include coughing associated with chest discomfort, hypoxemia, tachypnea, hypotension, and tachycardia; however, brief coughing alone is seldom reported.⁵ Although the exact mechanism is yet to be elucidated, coughing and tachypnea are postulated to be secondary to systemic hypercapnia that stimulates central medullary chemoreceptors.⁴ A considerable number of intraoperative VAE events remain undetected with most patients being asymptomatic.⁶ Risk factors for VAE in this patient included spontaneous ventilation and the adoption of a head-up position. Precordial Doppler monitoring is considered highly sensitive; however, due to potential noise disruption during awake brain mapping, only nasal cannula capnography was used. In light of this experience, we suggest that precordial Doppler could still be utilized during the initial sedation phase of this procedure if patients are placed in a semi-sitting or sitting position. Early VAE detection might facilitate salvage treatment; however, it has been reported that if low-level embolization occurs, precordial Doppler may be insufficiently sensitive with most patients presenting only with a drop in EtCO₂ and oxygen desatura-

tion.⁷ Neuro-anesthetists should have a lower threshold of suspicion for VAE should a patient unexpectedly cough during an awake craniotomy, especially when there is an associated drop in SpO₂ and EtCO₂.⁴

Conflict of Interest

None declared.

References

- 1 Meth RF, Taskhin DP, Hansen KS, Simmons DH. Pulmonary edema and wheezing after pulmonary embolism. *Am Rev Respir Dis* 1975;111(05):693-698
- 2 Perol M, Brun P, Arnouk H, Bayle JY, Guerin JC. Bronchospasm disclosing pulmonary embolism. [article in French] Bronchospasme revelateur d'une embolie pulmonaire. *Rev Pneumol Clin* 1990;46(05):225-228
- 3 Tsang JY, Hogg JC. Gas exchange and pulmonary hypertension following acute pulmonary thromboembolism: has the emperor got some new clothes yet? *Pulm Circ* 2014;4(02):220-236
- 4 Chen HF, Kou YR. Vagal and mediator mechanisms underlying the tachypnea caused by pulmonary air embolism in dogs. *J Appl Physiol* 2000;88(04):1247-1253
- 5 Chang EF, Cheng JS, Richardson RM, Lee C, Starr PA, Larson PS. Incidence and management of venous air embolisms during awake deep brain stimulation surgery in a large clinical series. *Stereotact Funct Neurosurg* 2011;89(02):76-82
- 6 Palmon SC, Moore LE, Lundberg J, Toung T. Venous air embolism: a review. *J Clin Anesth* 1997;9(03):251-257
- 7 Frim DM, Wollman L, Evans AB, Ojemann RG. Acute pulmonary edema after low-level air embolism during craniotomy. Case report. *J Neurosurg* 1996;85(05):937-940