



CSA-Induced PRES after Heart Transplantation— Report of Two Cases and Review

Katharina Huenges¹ Philipp Kolat¹ Bernd Panholzer¹ Assad Haneya¹

¹Department of Cardiovascular Surgery, University of Schleswig-Holstein Campus Kiel, Kiel, Germany

Thorac Cardiovasc Surg Rep 2021;10:e59–e60.

Address for correspondence Katharina Huenges, MD, Department of Cardiovascular Surgery, University of Schleswig-Holstein Campus Kiel, Arnold-Heller-Straße 3, Hs 18, Kiel 24105, Germany (e-mail: Katharina.Huenges@uksh.de).

Abstract

Background Posterior reversible encephalopathy syndrome (PRES) is a rare neurological disease possibly associated with the use of calcineurin inhibitors (CNI) like cyclosporine A.

Case Description The case of a patient who developed severe PRES under CNI therapy shortly after heart transplantation is presented here. Cerebral computed tomography led to the diagnose of PRES in our patient. New therapy strategy with a quadruple immunosuppressive protocol (cortisone, mycophenolate mofetil, low-dose CNI, and a mechanistic target of rapamycin inhibitor) was started.

Conclusion Under the quadruple therapy, a neurologic recovery occurred. In PRES, the presented alternative therapy strategy may lead to improving neurological conditions and preserved transplant organ functions.

Keywords

- ▶ heart transplantation
- ▶ immunosuppression
- ▶ rejection

Introduction

In end-stage cardiomyopathy, heart transplantation is still the gold standard. Despite all improvements made in the posttransplant care, there are still severe greatly feared complications that can occur after the heart transplantation.

Case Description

Here we report about a 48-year-old female patient with end-stage heart failure due to hypertrophic nonobstructive cardiomyopathy that underwent orthotopic heart transplantation (oHTx) in our center. The patient was bridged-to-transplant with a left ventricular assist device (LVAD). Two years after LVAD implantation, the patient was listed on high-urgency status for transplantation with hemodynamically relevant aortic insufficiency. Besides her cardiac history, there were no other relevant comorbidities; in particular, no neurologic disease was known in this patient.

The initial course after oHTx was complicated by severe bleeding in VAD-associated coagulation disorders, requiring thoracic reexploration. Finally, we could extubate the patient on the sixth postoperative day. Immunosuppression therapy was started right after the transplantation, according to our institutional standard, with a triple drug therapy consisting of cyclosporine A (CSA, target level 200 ng/mL, twice daily), mycophenolate mofetil (MMF, 2 × 1000 mg daily), and cortisone (initial 5 mg/kg bodyweight, conservation dose 5 mg daily). Induction therapy with antithymocyte globulin or similar substances was not applied in this patient.

Six weeks after transplantation, the patient started to feel unspecific unwell and intermittent nausea with vomiting occurred. Electrolyte levels were massively deranged and during the immediate cause search a sudden, no self-limiting generalized cerebral seizure happened.

Initial cerebral computed tomography (CCT) showed occipital hypodense white matter and no bleeding or signs of cerebral infarction. Immunosuppression levels were within

received
December 28, 2020
accepted
April 12, 2021

DOI <https://doi.org/10.1055/s-0041-1732344>.
ISSN 2194-7635.

© 2021. The Author(s).

This is an open access article published by Thieme under the terms of the Creative Commons Attribution-NonDerivative-NonCommercial-License, permitting copying and reproduction so long as the original work is given appropriate credit. Contents may not be used for commercial purposes, or adapted, remixed, transformed or built upon. (<https://creativecommons.org/licenses/by-nc-nd/4.0/>)

Georg Thieme Verlag KG, Rüdigerstraße 14, 70469 Stuttgart, Germany

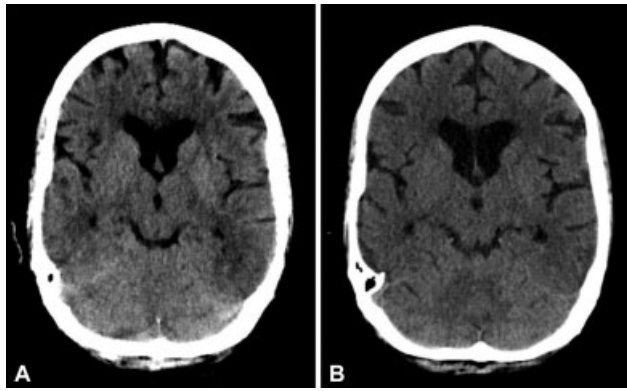

Fig. 1 Cerebral computed tomography. (A) PRES prior to change of immunosuppression with progredient symmetrical leukoencephalopathy. (B) CCT prior to discharge with reduced intracerebral lesions. AMR: antibody-mediated rejection; CCT, cerebral computed tomography; CNI, calcineurin-inhibitor; ISHLT, International Society for Heart and Lung Transplantation; LVAD, left ventricular assist device; MMF, mycophenolate mofetil; mTOR, mammalian target of rapamycin; oHTx, orthotopic heart transplantation PRES: posterior reversible encephalopathy syndrome.

normal ranges at that time. After this event, the patient was neurologically inconspicuous again. Two days later, the patient had to be transferred to intensive care-unit due to sudden somnolence.

Repeated CCT revealed progredient symmetrical leukoencephalopathy including, besides the occipital, also the frontal region and morphological apposite to posterior reversible encephalopathy syndrome (PRES) with further increasing cerebral edema (► Fig. 1).

Reviewing literature revealed that there is only scarce data about drug-induced PRES, one known risk factor is the application of calcineurin inhibitors (CNI).^{1–3} Case reports describe the risk of tacrolimus-induced PRES higher than cyclosporine-induced PRES,^{1,2,4} leaving the actual definite cause for PRES still unexplained. After excluding the other known elicitors for PRES or known causes for cerebral seizures, we were faced with the uncertain situation how to react in our patient, just 2 months after heart transplantation.

To our opinion, CNI-free immunosuppression regimen so early after transplantation may have led to an unbearable risk of heart rejection. Since PRES is more often reported in patients with tacrolimus immunosuppression, we feared that by solely switching the medication from CSA to tacrolimus in our patient the PRES symptoms could deteriorate.

After interdisciplinary consultation and careful literature review, the immunosuppression therapy was changed to a quadruple therapy with increased cortisone (mainly to reduce the intracerebral edema), unmodified MMF dose, low-dose CSA (new target level 50–80 ng/mL), and additional mechanistic target of rapamycin inhibitor everolimus (target level 4–8 ng/mL).

Within the first days, a steady improvement in both clinical and morphological in the diagnostic imaging was detectable. First myocardial biopsy after the changed immunosuppression regimen was ISHLT OR, AMR0. Echocardiographic examination showed no signs of acute rejection. After further stabilization and with marked improvements in general condition, the patient was able to be discharged to cardiac rehabilitation center 6 weeks after the first cerebral seizure attack.

Conclusion

PRES occurred in this case shortly after heart transplantation. Under a quadruple therapy with cortisone, unmodified MMF, low-dose CSA, and additional everolimus, the symptoms declined. This quadruple regimen may be an alternative therapy strategy in patients with the rare disorder of PRES under standard therapy after organ transplantation.

Conflict of Interest

None.

References

- 1 Song T, Rao Z, Tan Q, et al. Calcineurin inhibitors associated posterior reversible encephalopathy syndrome in solid organ transplantation: report of 2 cases and literature review. *Medicine (Baltimore)* 2016;95(14):e3173. Doi: 10.1097/MD.0000000000003173
- 2 Ramirez R, Muskula PR, Everley MP. Posterior reversible encephalopathy syndrome after orthotopic heart transplantation: a case report. *Am J Case Rep* 2017;18:487–490 <http://www.ncbi.nlm.nih.gov/pubmed/28465499> Accessed May 12, 2021
- 3 Oda N, Kato TS, Hanatani A, et al. Reversible posterior leukoencephalopathy syndrome (RPLS) in a heart transplant recipient treated by substitution of cyclosporine A with tacrolimus. *Intern Med* 2010;49(11):1013–1016 <http://www.ncbi.nlm.nih.gov/pubmed/20519818> Accessed May 12, 2021
- 4 Loar RW, Patterson MC, O'Leary PW, Driscoll DJ, Johnson JN. Posterior reversible encephalopathy syndrome and hemorrhage associated with tacrolimus in a pediatric heart transplantation recipient. *Pediatr Transplant* 2013;17(02):E67–E70