

Clip Reconstruction of a Previously Leaked Large Complex Posterior Communicating Segment Aneurysm with Extradural Anterior Clinoidectomy

Duygu Baykal¹ Burak Ozaydin¹ Ufuk Erginoglu¹ Mustafa K. Baskaya²

¹Department of Neurological Surgery, University of Wisconsin-Madison School of Medicine and Public Health, Madison, Wisconsin, United States

²Department of Neurological Surgery, University of Wisconsin-Madison School of Medicine and Public Health, Madison, Wisconsin, United States

Address for correspondence Mustafa K. Baskaya, MD, Department of Neurological Surgery, University of Wisconsin-Madison, 600 Highland Avenue, CSC K8/828, Madison, WI 53792, United States (e-mail: baskaya@neurosurgery.wisc.edu).

J Neurol Surg B Skull Base 2022;83(suppl S3):e606–e607.

Abstract

Fusiform or near-fusiform aneurysms that involve the long segment of the supraclinoid internal carotid artery (ICA) pose significant challenges to neurovascular surgeons. Involvement of the origin of vital branching arteries in this segment may preclude safe treatment with flow diverting stents. In addition, clip reconstruction may also not be possible in this region due to entire or near-entire involvement of the circumference of the ICA (→Fig. 1). In this video article, we present a case of a complex and previously leaked, (visualized with hemosiderin) aneurysm of the posterior communicating segment of the ICA, in a 60-year-old female. Multiple complexities made this aneurysm challenging to treat. These included (1) a 270-degree encirclement of the ICA with multiple lobulations that left only a small section of nondiseased vessel wall, (2) a relatively short segment of the supraclinoidal ICA that made proximal control challenging thus requiring an extradural anterior clinoidectomy, (3) a fetal posterior communicating artery that originated immediately proximal to the beginning of the aneurysm, and lastly, (4) an anterior choroidal artery that was firmly adherent over the aneurysm dome. In this video, we present the microsurgical steps for dealing with this complex aneurysm, including extradural clinoidectomy and clip reconstruction (→Fig. 2). Postoperatively, the patient woke up without any deficits. Angiography showed complete obliteration of the aneurysm. The link to the video can be found at: <https://youtu.be/3Zz-ecvIDlc>.

Keywords

- ▶ complex aneurysm
- ▶ hemosiderin
- ▶ anterior clinoidectomy
- ▶ fetal posterior communicating artery



www.thieme.com/skullbasevideos

www.thieme.com/jnlsbvideos

received
April 30, 2020
accepted
October 18, 2020
published online
April 8, 2021

DOI <https://doi.org/10.1055/s-0041-1726425>.
ISSN 2193-6331.

© 2021. The Author(s).

This is an open access article published by Thieme under the terms of the Creative Commons Attribution-NonDerivative-NonCommercial-License, permitting copying and reproduction so long as the original work is given appropriate credit. Contents may not be used for commercial purposes, or adapted, remixed, transformed or built upon. (<https://creativecommons.org/licenses/by-nc-nd/4.0/>)

Georg Thieme Verlag KG, Rüdigerstraße 14, 70469 Stuttgart, Germany

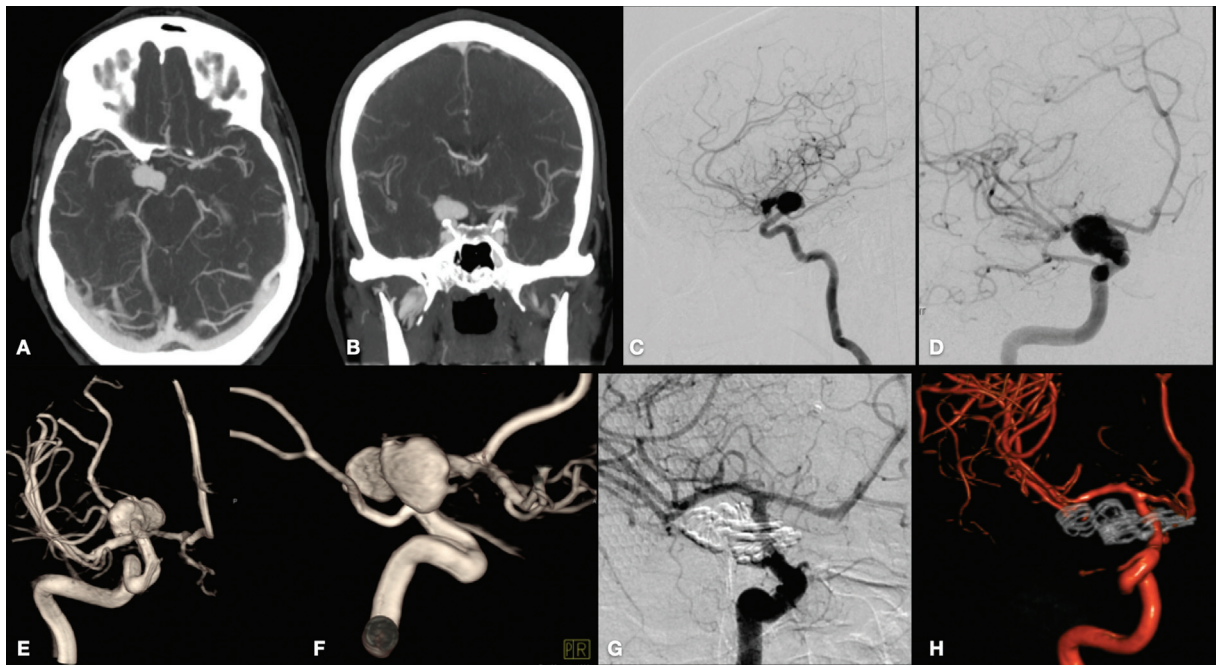

Fig. 1 Preoperative axial (A) and coronal (B) computerized tomography angiography, lateral (C) and right anterior oblique (D) digital subtraction angiography (DSA), and three-dimensional (3D) reconstruction (E, F) show a right-sided, large and complex posterior communicating segment aneurysm of the internal carotid artery. Postoperative right anterior oblique (G), and 3D reconstruction (H) show complete clip obliteration of the aneurysm. 3D, three-dimensional.

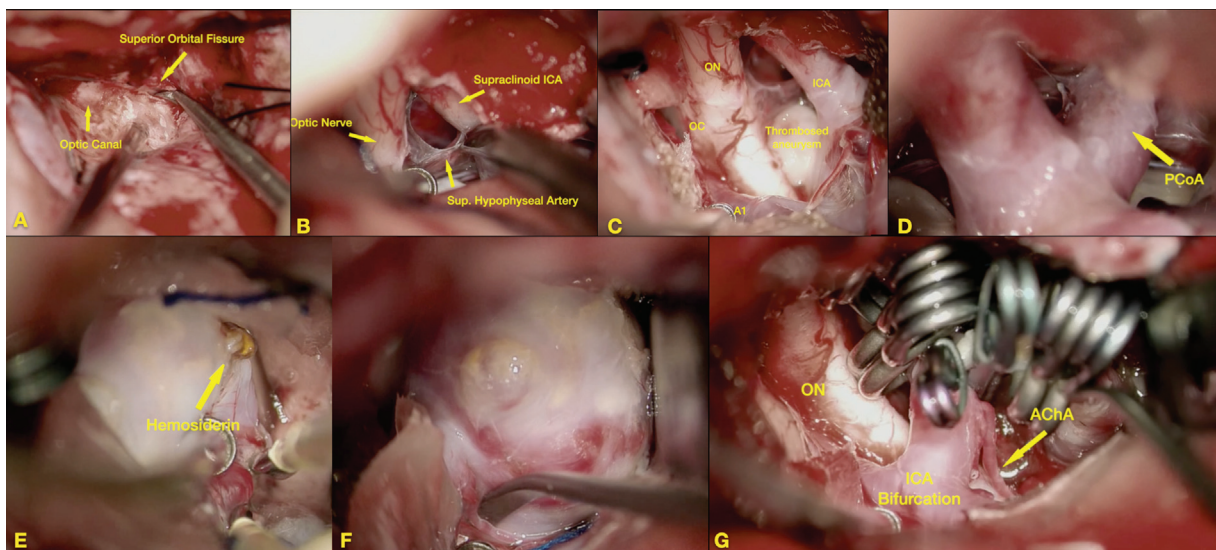

Fig. 2 Intraoperative photomicrographs showing the surgical steps. (A) Extradural anterior clinoidectomy. Note the decompressed optic canal and lateral orbitotomy. (B) Arachnoid dissection of the opticocarotid cistern. Optic nerve, superior hypophyseal artery, and the supraclinoid segment of the internal carotid artery (ICA) is visible. (C) Thrombosed part of the aneurysm is visible after completed arachnoid dissection. Note the optic nerve (ON), optic chiasm (OC), ICA, and A1 segment of the anterior cerebral artery. (D) Fetal posterior communicating artery (PCoA) originating from ICA. (E) Hemosiderin is visible over the aneurysm dome. (F) Adherent anterior choroidal artery (AChA) over the aneurysm dome. Instrument tip is at the AChA. Note the lobular appearance of the aneurysm. (G) View of the completely obliterated aneurysm after multi-clip reconstruction. ON, ICA bifurcation, and untethered AChA is visible.

Conflict of Interest
None declared.

Funding
The authors have no personal, financial, or institutional interest in any of the drugs, materials, or devices described in this article.