

Case Report

Kimura's disease - an unusual case of neck swelling

Mridula D. Shenoy¹, Chitra Y. Bhat², Padma Shetty K.³, Jayaprakash Shetty K.⁴

¹Postgraduate, ³Professor, ⁴Professor and Head, Department of Pathology, ²Postgraduate, Department of Surgery, K.S. Hegde Medical Academy, Deralakatte, Mangalore, Karnataka, India.

*Corresponding Author: Mridula D. Shenoy, 5-4-180/6(3), 'Prabhadham', Kodialguthu West, Mangalore - 575003.

Mobile: +91 81058 66651, E-mail: dr.mridulashenoy@gmail.com

Received : 18-12-2015 Abstract :

Review Completed : 07-07-2016

Accepted : 14-07-2016

Background : Kimura's disease is an uncommon cause of lymphadenopathy in pediatric age group.

Keywords : Eosinophilia, Hyper IgG levels, Kimura, Lymphadenopathy

Case characteristics : Usually presents as a triad of lymphadenopathy, hyper eosinophilia and hyper IgG. Kimura's presenting as a neck swelling is rare. Intervention: Excised mass was sent for histopathology. Message: To reduce concerns of malignancy.

Access this article online

Quick Response Code



Introduction

Kimura's disease is an idiopathic, chronic inflammatory disease that usually affects young and middle aged Asian males¹. This benign condition is characterized by a triad of painless subcutaneous masses in the head and neck, eosinophilia and markedly elevated IgG levels. The lesions are usually in deep subcutaneous tissues, more often associated with regional lymphadenopathy and salivary gland involvement^{1, 2}. Other sites of involvement include oral cavity, axilla, limbs, groin and trunk³. Renal involvement usually extra membranous glomerulonephritis is found in upto 60% of patients and proteinuria in 12 to 16% of cases^{4, 5}. These lesions may sometimes clinically mimic a neoplasm including acute non-lymphocytic leukemia and Hodgkin's disease¹.

Case Report

A 2yr old female child came with complaints of swelling in front of the neck since 2 weeks. She had no history of pain over swelling, fever, difficulty in swallowing or breathing.

Left side level 4 lymph nodes were enlarged. Systemic examination was normal. Local examination showed a solitary, oval swelling in the suprasternal notch measuring 2x1cm. Edge of the swelling was well defined. The swelling was non-tender, immobile and firm in consistency.

Laboratory findings included Hb level of 9.7g/dl, total leukocyte count 9200/cu.mm, platelet 3, 88,000, ESR 20. The differential count showed neutrophils 37%, lymphocyte 54% and Eosinophils 09%. IgG levels were 1100ug/l. USG of the neck showed a well-defined hypo echoic lesion in suprasternal region and internal low level echoes with solid areas showing vascularity. Ipsilateral level 3 and 4 lymphadenopathy was seen. Impression was necrotic lymph node/cold abscess. CT of the same showed heterogeneously enhancing soft tissue density mass with central necrosis in left suprasternal region with loss of fat plane to sternocleidomastoid muscle merging with left lobe of thymus and few significant lymph nodes(bilateral) in level 1b,2,3 and ipsilateral 4 and 5. The impression was

likely a thymic cyst and differential diagnosis was necrotic lymph node.

An excision biopsy of the soft tissue mass was performed under General Anesthesia. 2 pale white tissue masses were sent for histopathological examination. No lymph nodes were excised.

Microscopic examination showed dense infiltration of skeletal muscle fibres and surrounding fat by sheets of eosinophils, neutrophils, plasma cells, lymphocytes, histiocytes and multinucleated giant cells among which were seen vascular proliferations lined by plump endothelial cells (figure 1) (Insert figure 1 here).

GMS and PAS stains to rule out parasites were non-contributory. The final diagnosis was given as Kimura's disease.

On follow up after 1 yr. the child seems normal.



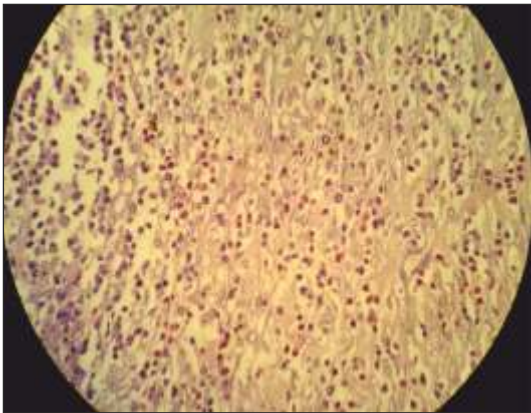

Micrograph showing Eosinophils infiltrating into skeletal muscle fibers (H&E stain, magnification 40x)

Discussion

Kimura's disease is recognized as a benign cause of painless localized lymphadenopathy. Most cases have been reported in the 2nd and 3rd decade of life. Pathologically, nodular lesions usually affect lymph nodes, though occasionally skin or salivary tissues are affected. Normal tissue architecture is usually preserved, but follicular hypertrophy of the lymphatic tissue with infiltration of lymphocytes, histiocytes and large number of Eosinophils is typical⁶. Vascularization of germinal centres is more common but it can also be necrotic with central

eosinophilia abscesses⁷.

The cause and pathogenesis of Kimura's disease is unclear, although allergic response, trauma and autoimmune response have been implicated as triggering factors⁸. It has been speculated that a viral or parasitic trigger may alter T cell immunoregulation or induce an IgE mediated type1 hypersensitivity resulting in the release of eosinophilotropic cytokines. Immunohistochemical studies performed on skin, lymph nodes and peripheral blood have shown marked proliferation of HLA-DR CD4 cells^{2,9} which in turn may precipitate the high serum IgG and marked eosinophilia⁹.

The differential diagnosis for Kimura's disease includes Eosinophilia granulomas, acute non-lymphocytic leukemia, Mikulicz's disease Hodgkin's disease, Angioimmunoblastic lymphadenopathy, and Follicular lymphoma and Angiolymphoid hyperplasia with eosinophilia (ALHE)³. The absence of Reed Sternberg cells helps to exclude Hodgkin's disease. Although atypical histiocytosis X can present with subcutaneous masses, diagnosis is made by finding the characteristic abnormal histiocytes and detecting CD1A marker. Differentiating Kimura's diseases from ALHE requires analysis of both clinical and histological features. Both diseases usually present with soft tissue masses in the head and neck region, but in ALHE, the lesions are mostly dermal or subcutaneous and not often in lymph node. ALHE is more typically seen in middle aged women and Kimura's in younger men¹⁰. Eosinophilia in peripheral blood is usually absent in ALHE and the IgG levels are normal⁸.

Conclusion

Kimura's disease needs to be strongly considered in any patient who present with a painless head or neck mass in association with marked eosinophilia and hyper immunoglobulinemia E. Pediatricians need to be aware of this disease as it may allow them to limit the number of laboratory tests ordered and reduce concern about the possibility of malignant disease. Regular follow up is recommended to rule out renal involvement.

References

1. Cecen E, Kacar- Doger F, Etensel B. An extremely rare cause of generalized lymphadenopathy in children: kimura's disease. *Turk J Pediatr.* 2010; 52: 534-537.
2. Biradar A, Patil A V, Kotenavar M S, Venkatachalaiah M. Kimura disease: A case report. *Indian J Surg.* 2013; 75(1): 430-431.
3. Abuel –Hajja M, Hurford M T. Kimura disease. *Arch Pathol Lab Med.* 2007; 131(4): 650-651.
4. Abhay H, Swapna S, Darshan T, Vishal J, Gautam P. Kimura's disease: A rare cause of local lymphadenopathy. *Int J Sci Stud.* 2014; 2(5): 122-125.
5. B.K Prasad, R Deviprasad. Kimura's disease: An unusual case of neck mass. *Indian J Otolaryngol. Head and neck Surg.* 2008; 60(4): 353-355.
6. M J Chusid, A L Rock, J R Sty, H W Oechler, D J Beste. Kimura's disease: An unusual cause of cervical tumor. *Arch Dis Child.* 1997; 77(2): 153-154.
7. V K Dik, B A Van der Wiel, W L E Varmel. Kimura's disease of the parotid glands and multiple cervical lymphadenopathy. *The Journal of Medicine.* 2010; 68(4): 175-177.
8. Briggs P L. Kimura disease is not angiolymphoid hyperplasia with eosinophilia: clinical and pathological correlation with literature review and definition of diagnostic criteria. *Am Bras Dermatol.* 2006 ;(2): 167-73.
9. Shetty A K, Beaty MW, McGuiert WF Jr, Woods C R, Givner L B. Kimura's disease: A diagnostic challenge. *Pediatrics.* 2002;110(3): e39
10. Kumar V, Salini, Haridas S. Kimura's disease: An uncommon cause of lymphadenopathy. *Indian J Med PaediatrOncol.* 2010; 31(3): 89–90.