

Thermographic Patterns for Real-time Intraoperative Monitoring of Testicular Reperfusion Following Surgical Testicular Detorsion

Patrón termográfico en tiempo real para el monitoreo de reperfusión testicular intraoperatorio en caso de torsión testicular

Nicolas Fernandez^{1,2} Armando Lorenzo¹ Anne-Sophie Blais¹ Clyde Matava³

¹Division of Urology, Department of Surgery, The Hospital for Sick Children (SickKids), University of Toronto, Toronto, Ontario, Canada

²Division of Urology, Department of Surgery, Hospital Universitario San Ignacio, Pontificia Universidad Javeriana, Bogotá, Colombia

³Department of Anesthesia, The Hospital for Sick Children (SickKids), University of Toronto, Toronto, Ontario, Canada

Address for correspondence: Nicolas Fernandez, MD, PhD, Division of Pediatric Urology, The Hospital for Sick Children, University of Toronto, 555 University Ave, Toronto, ON, M5G 1X8, Canada (e-mail: nicolas.fernandez@sickkids.ca; fernandez.j@javeriana.edu.co).

Urol Colomb 2018;27:294–298.

Abstract

A 5-year-old patient presents to the emergency department with testicular torsion. Intraoperative sequential infrared thermographic images were registered in real-time using a FLIR One (FLIR Systems, Inc., Wilsonville, OR, US) infrared camera. The temperatures of the scrotum and the testis prior to scrotal exploration were 43.6°C on the affected side, and 41.7°C on the contralateral side. The core temperature of the patient was 36.8°C. Immediately after the tunica vaginalis had been opened and the testis had been brought out through the incision, the temperature of the testicle was 31.5°C. After 30 seconds of being detorted, the temperature increased to 34.3°C. The use of intraoperative infrared thermographic imaging helps to detect discrete changes in testicular temperature, which suggests it may be useful to objectively assess reperfusion. Future studies will require more patients to correlate postoperative blood flow to the injured testis as well as volume changes after surgery to see if the intraoperative thermography findings can be used as a predictive tool for postoperative outcomes.

Keywords

- ▶ testicular torsion
- ▶ infrared ray
- ▶ reperfusion

Resumen

Paciente de 5 años de edad con historia de 8 horas de torsión testicular es llevado a cirugía. Se realiza registro imaginonológico termográfico seriado en tiempo real del momento en que se realiza la destorsión utilizando una cámara infrarroja FLIR One. La temperatura escrotal previa a la cirugía era de 43,6°C del lado afectado y 41,7°C del lado sano. La temperatura corporal del paciente era de 36,8°C. Inmediatamente el testículo fue extraído y previo a la destorsión, la temperatura era de 31,5°C. A los 30 segundos de

received
December 19, 2017
accepted
March 9, 2018
published online
May 29, 2018

DOI <https://doi.org/10.1055/s-0038-1656559>.
ISSN 0120-789X.
eISSN 2027-0119.

Copyright © 2018, Sociedad Colombiana de Urología. Publicado por Thieme Revinter Publicações Ltda., Rio de Janeiro, Brazil. Todos los derechos reservados.

License terms



Palabras clave

- ▶ torsión testicular
- ▶ rayo infrarrojo
- ▶ reperfusión

la destorsión la temperatura aumentó a 34,3°C. El uso de termografía intraoperatoria permite identificar cambios discretos que se correlacionan con aumento del flujo testicular. Estudios futuros se enfocarán en establecer variables predictorias de sobrevida del parenquima testicular al igual que definir variables intraoperatorias para definir manejos quirúrgicos como orquiectomía, preservación con flap de tunica vaginal entre otras.

Introduction

Testicular torsion (TT) is a urological emergency that requires prompt surgical exploration. It presents in 1 out of 4,000 males younger than 25 years old.¹ Preoperative testicular blood flow is assessed with Doppler ultrasound with a 63.6–100% sensitivity and 97–100% specificity.² It is well established that the survival rate of the testicular parenchyma increases when prompt detorsion is performed. Molecular mechanisms have shown that reperfusion after surgical detorsion has a negative impact on the testicular parenchyma.³ Current management continues to be surgical intervention with a subjective assessment of parenchymal reperfusion to decide whether or not the testicle is salvageable.⁴ Intraparenchymal monitoring of testicular pressures has also shown how complex the reperfusion process can be after detorsion and the development of a compartment syndrome.^{4–6} This intraoperative method is invasive and technically complex, which makes it not accessible and not reproducible in each and every case. To date, there is no objective method to assess testicular reperfusion that can be used for intraoperative decision making. In the present study, we present a case in which the use of infrared thermographic imaging assisted us in identifying the reperfusion of a testicle after an 8-hour torsion with no blood flow indicated by a preoperative Doppler ultrasound.

Case Presentation

A 5-year-old boy presented to the emergency department with an 8-hour history of acute onset of left testicular pain. Following the clinical assessment, there was a high suspicion of testicular torsion. An immediate Doppler ultrasonography revealed the absence of parenchymal flow to the left testicle (▶ Fig. 1). The patient was brought to the operating room for scrotal exploration under general anesthesia. The intraoperative findings confirmed the presence of testicular torsion with an ischemic testicle. Intraoperatively, sequential thermographic infrared images were taken using a FLIR One (FLIR Systems, Inc., Wilsonville, OR, US) infrared camera to register in real-time the temperatures of the scrotum and the testis. Prior to being prepped, the scrotal temperature on the unheated affected side was 43.6°C, and 41.7°C on the right side (▶ Fig. 2). The core temperature of the patient was 36.8°C. Immediately after the tunica vaginalis had been opened and the testis had been brought out through the

incision, the temperature of the testicle was 31.5°C. After 30 seconds of being detorted, an increase in temperature to 34.3°C was detected (▶ Fig. 2). The temperature of the testicle remained above 36.2°C after one minute of reperfusion. A tunica vaginalis flap was used after an incision had been made on the albuginea (▶ Fig. 2).

Discussion

The management of testicular torsion has remained unchanged for many decades. To date, the intraoperative decision to preserve or remove the testicle remains subjective.⁴ Our results present a novel technology that helps to make this decision more objective. It also adds information on how to interpret the reperfusion phenomenon intraoperatively using thermography. The delta variation in temperature ($\frac{\text{Torsed Temperature} - \text{Detorsed Temperature}}{\text{Final Temperature}}$) showed a delta of 0.77. Hypothetically, future studies can be used to reach a threshold delta to define which testicles have a better chance of being preserved. The use of infrared technology has been applied to help diagnose torsion prior to surgical exploration.^{1,7} Nonetheless, these prior studies have assessed a transdermal delta analysis of oxygen saturation but have not assessed intraoperative changes to estimate testicular perfusion. Our instrument uses a different technology that, through infrared imaging, captures the surface temperature

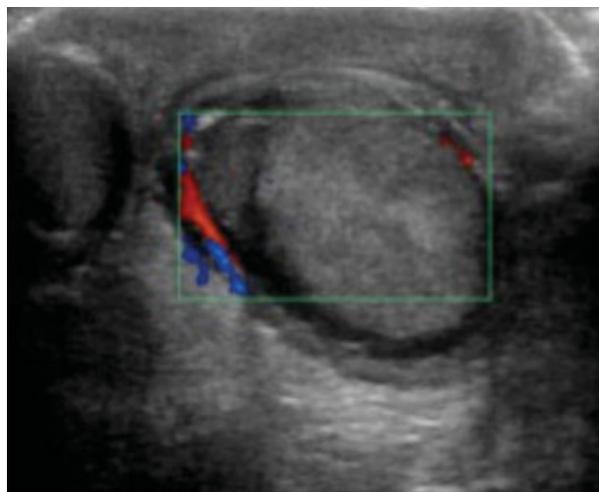

Fig. 1 Preoperative Color Doppler image of left testicle. No flow to the parenchyma.



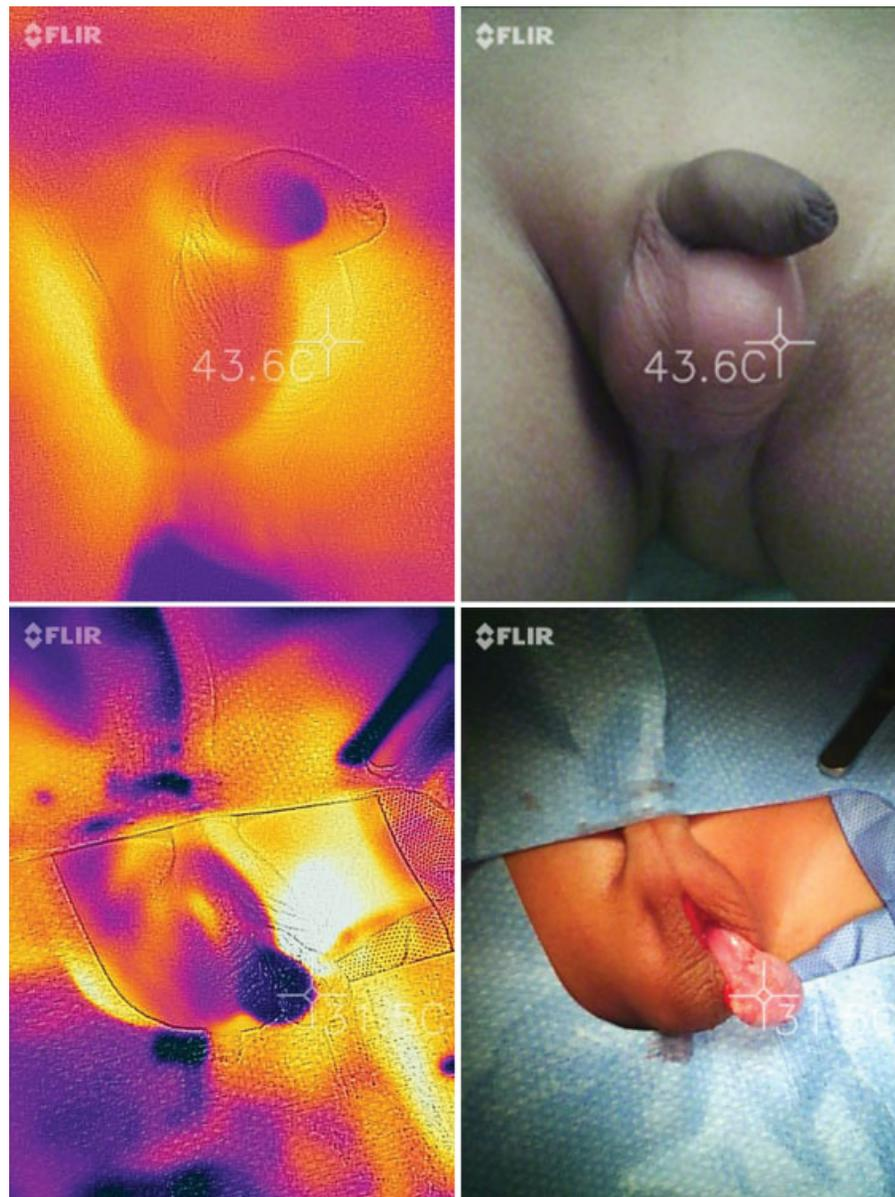

Fig. 2 Sequential images with infrared camera showing the changes in temperature throughout the scrotal exploration and testicular detorsion. (A) Image prior to prepping the patient with a temperature of 43.6°C on the left side and 41.7°C on the right hemiscrotum. (B) Immediately after the testis had been brought out through the incision, the temperature was 31.5°C. (C) Thirty seconds after detorsion, the temperature increased to 34.3°C. (D) One minute after reperfusion, the temperature remained above 36.2°C.

and reconstructs it as a digital image. Changes in tissue temperature have presented a good correlation with organ perfusion.^{8,9} For that reason and based on our case results, the use of real-time thermography using infrared imaging is a promising technology that should be used in future studies to correlate them with postoperative outcomes. In the future, a better decision to more objectively preserve a testicle combined with a decompressive operation and possible medical management to reduce the harm of reactive oxygen specimens may offer a new standard of treatment for patients with testicular torsion.

We acknowledge that the present study is a case report without a long-term follow-up. Nonetheless, it clearly

reflects the potential widespread benefit of using this technology as an intraoperative tool to decide whether or not an organ should be preserved, and to estimate the potential of recovery.

A limiting factor might be the effect that this surgical technique can have on the temperature of the tissue. For instance, prepping the patient reduces skin temperature due to the evaporation of the alcohol component of the prepping solution. Also, touching the tissue may leave thermal fingerprints of the surgeon on the tissue, causing false readings. For our case, we did take those factors into account, and this is why the preoperative thermal reading was made prior to prepping the patient, and the handling of the testicle was performed only

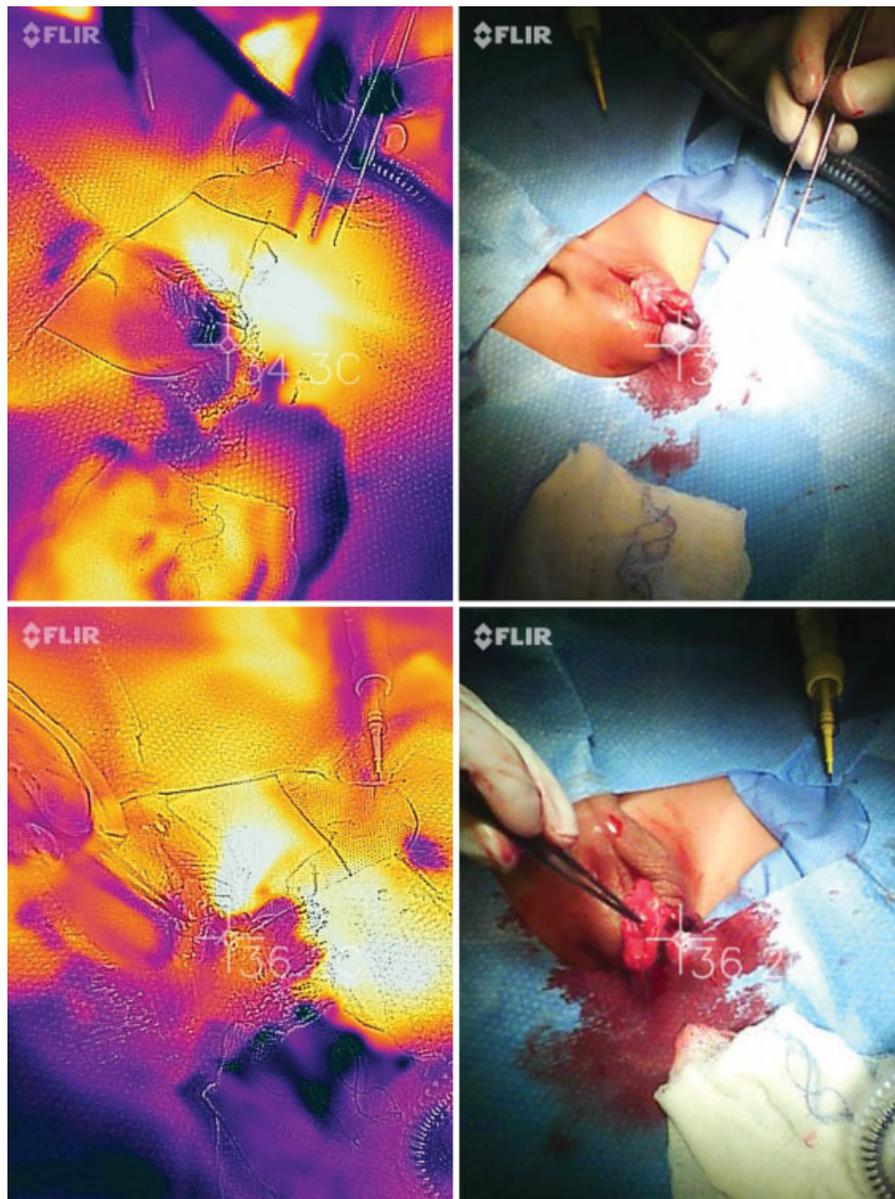

Fig. 2 (Continued)

with instruments. In fact, the temperature trend of the testicle confirms that it was not affected by the surgeon. Images not shown demonstrate that the temperature of the hand of the surgeon was below the readings we had on the testicle, which means that the temperature was not affected by the surgeon.

Conclusion

The use of intraoperative infrared imaging helps to detect discrete changes in testicular temperature, which suggests that it may be useful to objectively assess reperfusion. Future studies will require more patients to correlate postoperative blood flow to the injured testis as well as volume changes after surgery to see if intraoperative thermography findings can be used as a predictive tool for postoperative outcomes.

References

- Schlomer BJ, Keays MA, Grimsby GM, et al. Transscrotal Near Infrared Spectroscopy as a Diagnostic Test for Testis Torsion in Pediatric Acute Scrotum: A Prospective Comparison to Gold Standard Diagnostic Test Study. *J Urol* 2017;198(03):694–701. Doi: 10.1016/j.juro.2017.03.134 [Internet]
- Baker LA, Sigman D, Mathews RI, Benson J, Docimo SG. An analysis of clinical outcomes using color doppler testicular ultrasound for testicular torsion. *Pediatrics* 2000;105(3 Pt 1):604–607
- Shamsi-Gamchi N, Razi M, Behfar M. Testicular torsion and reperfusion: evidences for biochemical and molecular alterations. *Cell Stress Chaperones* 2018;23(03):429–439
- Figueroa V, Pippi Salle JL, Braga LHP, et al. Comparative analysis of detorsion alone versus detorsion and tunica albuginea decompression (fasciotomy) with tunica vaginalis flap coverage in the surgical management of prolonged testicular ischemia. *J Urol* 2012;188(4, Suppl)1417–1422. Doi: 10.1016/j.juro.2012.02.017

- 5 Kutikov A, Casale P, White MA, et al. Testicular compartment syndrome: a new approach to conceptualizing and managing testicular torsion. *Urology* 2008;72(04):786–789
- 6 Watson MJ, Bartkowski DP, Nelson NC. Intracompartmental pressure as a predictor of intratesticular blood flow: a rat model. *J Urol* 2015;193(06):2062–2067
- 7 Shadgan B, Fareghi M, Stothers L, Macnab A, Kajbafzadeh AM. Diagnosis of testicular torsion using near infrared spectroscopy: A novel diagnostic approach. *Can Urol Assoc J* 2014;8(3-4):E249–E252
- 8 Gorbach A, Simonton D, Hale DA, Swanson SJ, Kirk AD. Objective, real-time, intraoperative assessment of renal perfusion using infrared imaging. *Am J Transplant* 2003;3(08):988–993
- 9 Haluzan D, Davila S, Antabak A, et al. Thermal changes during healing of distal radius fractures-Preliminary findings. *Injury* 2015;46(Suppl 6):S103–S106