

Thickened Pituitary Stalk Associated with a Mass in the Sphenoidal Sinus: An Alarm to Suspect Hypophysitis by Immunoglobulin G4?

Rafael Loch Batista¹ Luciano Silva Ramos¹ Valter Angelo Cescato² Nina Rosa Castro Musolino²
Clarissa Groberio Borba² Gilberto Ochman Silva² Lilian Hupfeld Moreno¹
Malebranche Bernardo Carneiro Cunha Neto²

¹Neurosurgical Unit, Universidade de São Paulo, São Paulo, SP, Brazil

²Funcional Neurosurgery Unit, Universidade de São Paulo, São Paulo, SP, Brazil

Address for correspondence Rafael Loch Batista, MD, Neurosurgical Unit, USP, Alameda Joauiime Eugênio de Lima, 1058/102, Sao Paulo, Sao Paulo 01403002, Brazil
(e-mail: r-loch@uol.com.br; rafael.loch@hc.fm.usp.br).

Int Arch Otorhinolaryngol 2015;19:273–276.

Abstract

Introduction Hypophysitis is a chronic inflammation of the pituitary gland of complex and still incompletely defined pathogenesis. It belongs to the group of non-hormone-secreting sellar masses, sharing with them comparable clinical presentation and radiographic appearance.

Objectives Describe the case of immunoglobulin G4 (IgG4)-related hypophysitis presenting as a mass in the sphenoid sinus.

Resumed Report A 40-year-old Brazilian man had a diagnosis of central diabetes insipidus since 2001 associated with pituitary insufficiency. Pituitary magnetic resonance imaging revealed a centered pituitary stalk with focal nodular thickening and the presence of heterogeneous materials inside the sphenoid sinus. The patient was treated with testosterone replacement therapy. Laboratory results revealed increased IgG4 serum.

Conclusion IgG4-related hypophysitis should be considered in patients with pituitary insufficiency associated with sellar mass and/or thickened pituitary stalk. IgG4 serum measurement for early diagnosis of IgG4-related hypophysitis should be performed.

Keywords

- ▶ pituitary diseases
- ▶ hypopituitarism
- ▶ sphenoid sinus

Introduction

Hypophysitis is a chronic inflammation of the pituitary gland of complex and still incompletely defined pathogenesis. It belongs to the group of non-hormone-secreting sellar masses, sharing with them comparable clinical presentation and radiographic appearance. These similarities often make it difficult to establish a diagnosis with certainty before pituitary surgery and pathologic examination of the resected pituitary tissue.¹ Immunoglobulin G4 (IgG4)-related diseases, including IgG4-related hypophysitis, are recently characterized entities marked by elevated serum IgG4 levels and tissue

infiltration by IgG4-positive plasma cells.^{2,3} It was first diagnosed on clinical grounds in 2004⁴ and then by pathology in 2007.⁵ We reported a patient with IgG4-related hypophysitis and summarize the current relevant literature.

Review of Literature

Hypophysitis has been classified in several ways based on anatomic location of the pituitary involvement, cause, and histopathologic appearance (▶ **Table 1**).⁶

When surgery of the pituitary gland is performed, the pituitary pathology reveals two more common forms

received

October 3, 2014

accepted

November 24, 2014

published online

March 15, 2015

DOI <http://dx.doi.org/>

10.1055/s-0034-1397333.

ISSN 1809-9777.

Copyright © 2015 by Thieme Publicações
Ltda, Rio de Janeiro, Brazil

License terms



Table 1 Current classifications of hypophysitis

Based on the anatomic location of pituitary involvement
Adenohypophysitis
Infundibuloneurohypophysitis
Panhypophysitis
Based on the histologic appearance
Lymphocytic
Granulomatous
Xanthomatous
Necrotizing
Immunoglobulin G4 plasmacytic
Mixed forms (lymphogranulomatous, xanthogranulomatous)
Based on the cause
Primary (isolated or as part of a multiorgan systemic disease)
Secondary to:
Sellar diseases (germinoma, Rathke cleft cyst, craniopharyngioma, pituitary adenoma)
Systemic diseases (Wegener's granulomatosis, tuberculosis, sarcoidosis, syphilis) Injection of immunomodulatory drugs (CTLA-4 blocking antibody, interferon-alpha)

Abbreviation: CTLA-4, T-lymphocyte-associated protein-4.

Note: Adapted of Loporati et al.⁶

(lymphocytic and granulomatous) and three rarer variants (xanthomatous, necrotizing, and IgG4-producing plasma cells).⁶ IgG4-related hypophysitis was first reported in 2004 in a 66-year-old woman with multiple pseudotumors in the salivary glands, pancreas, and retroperitoneum,⁴ and then the entity was more extensively described in 2006 in a 70-year-old man with swelling of the salivary glands caused by a marked infiltration with lymphocytes and IgG4-positive plasma cells.⁷ Since the first IgG4-related hypophysitis case was described in 2004, more than 20 histogenetically proven cases have been reported, mostly from Japan.⁸⁻¹¹ All were accompanied by complications of pituitary insufficiency, but Hattori et al described the first case of IgG4-related hypophysitis without pituitary insufficiency.¹² Our patient had pituitary insufficiency.

This disease is typically part of a multifocal systemic disease recently called "IgG4-related autoimmune disease,"¹³ which emphasizes the contribution of IgG4 in establishing the diagnosis.⁶ IgG4, the least abundant of the four IgG antibodies, has long been associated with autoimmune and allergic diseases.¹⁴ IgG4 antibodies were ignored for diagnostic purposes until 2001, when Hamano et al linked them to autoimmune pancreatitis and made it possible to recognize that many diseases associated with autoimmune pancreatitis share similar pathologic features, thus defining the existence of a multifocal systemic disease.¹⁵ At the present time, the pathogenetic mechanism and underlying immunologic abnormalities remain unclear.¹⁶ A recent report identified autoimmune antibodies against GH (growth hormone) and

adrenocorticotrophic hormone in a patient with IgG4-related hypophysitis.¹⁷ Nonetheless, collecting further evident cases and analysis is required to characterize the pathophysiology of IgG4-related hypophysitis.¹²

Loporati et al suggested five criteria to diagnose IgG4-related hypophysitis: (1) pituitary histopathology, (2) magnetic resonance imaging (MRI) of the pituitary, (3) biopsy-proven involvement in other organs, (4) serology with increased serum IgG4, and (5) response to glucocorticoids.⁶ Loporati et al also proposed that the diagnosis of IgG4-related hypophysitis is established when any of the following is fulfilled: criterion 1 alone or criteria 2 + 3 or criteria 2 + 4 + 5 (►Table 2).⁶ According to the criteria, a pituitary biopsy is not essential; however, there have been eight cases diagnosed by pituitary biopsy. Our patient fulfilled two diagnostic criteria suggested by Loporati et al to be associated with mass in the sphenoidal sinus and complication of pituitary insufficiency.

Case Report

A 40-year-old man with diagnosis of central diabetes insipidus since 2001, using oral desmopressin 0.3 mg/d, complained of frontal headache, sexual impotence, and decrease in libido. Endocrine assessment in 2003 revealed low levels of testosterone and gonadotropins and decreased insulin-like growth factor 1 (IGF-1) serum (►Table 3). The patient was treated with replacement therapy of testosterone decanoate 250 mg injections every 21 days and sexual impotence and libido improved.

In 2005, MRI revealed a centered pituitary stalk with focal nodular thickening measuring 6 mm at the lower portion characterized by isointensity on T1-weighted images, hypointensity on T2-weighted images, and a heterogeneous intense

Table 2 Diagnostic criteria for IgG4-related hypophysitis

Criterion 1: Pituitary histopathology
Mononuclear infiltration of the pituitary gland, rich in lymphocytes and plasma cells, with more than 10 IgG4-positive cells per high-power field
Criterion 2: Pituitary MRI
Sellar mass and/or thickened pituitary stalk
Criterion 3: Biopsy-proven involvement in other organs
Association with IgG4-positive lesions in other organs
Criterion 4: Serology
Increased serum IgG4 (>140 mg/dL)
Criterion 5: Response to glucocorticoids
Shrinkage of the pituitary mass and symptom improvement with steroids
Diagnosis of IgG4-related hypophysitis is established when any of the following is fulfilled:
Criterion 1 OR
Criteria 2 and 3 OR
Criteria 2, 4, and 5

Abbreviations: IgG4, immunoglobulin G4; MRI, magnetic resonance imaging. Note: Adapted from Loporati et al.⁶

Table 3 Endocrine assessment

Hormones	Year		Reference range
	2003	2013	
Cortisol	19.9	12.4	5–25 µg/dL
IGF-1	154	83	128–327 ng/mL
GH	<0.1	<0.1	Up to 4.4 ng/mL
TSH	1.2	1.73	0.27–4.2 µU/mL
Free T4	0.9	0.94	0.9–1.70 ng/dL
Prolactin	4.6	5.1	4–15.2 ng/mL
FSH	5.2	<0.6	1.5–12.4 IU/L
LH	3.3	<0.1	1.7–8.6 IU/L
Total testosterone	246	87	249–836 ng/dL

Abbreviations: FSH, follicle-stimulating hormone; GH, growth hormone; IGF-1, insulin-like growth factor-1; LH, luteinizing hormone; TSH, thyroid-stimulating hormone.

enhancement after gadolinium administration. Heterogeneous materials inside the sphenoidal sinus were also present (►Fig. 1).

MRIs from 2008, 2010, and 2011 showed no changes on the images.

In 2012, based on the clinical and radiologic findings, a diagnosis of autoimmune hypophysitis with associated sinusitis was suspected. We observed unreactive levels of autoimmune antibodies, including anti-Sjögren syndrome antigen A (anti SS-A/Ro) and antigen B (anti SS-B/La) antibodies, ANA (antinuclear antibody) anti-Sm, rheumatoid factor, thyroglobulin, thyroperoxidase, and parietal cell. Adenosine deaminase, angiotensin I-converting enzyme, and tumor markers were negative. In 2013, there was elevation of gonadotropins, IGF-1, and total testosterone levels (►Table 3). Laboratory results revealed the following: serum IgG, 1,644 mg/dL (reference range 952 to 1,538 mg/dL), and serum IgG4, 2,040 mg/dL (reference range 84 to 888 mg/dL). IgG4 was titrated in two different analyses. The patient's test results strongly favored a diagnosis of IgG4-related hypophysitis.

Discussion

IgG4 serum levels are typically elevated in IgG4-related hypophysitis, similar to our patient, but they can decrease

after glucocorticoid therapy initiation and in later disease stages. The involvement of the sphenoidal sinus is yet another manifestation of the multifocal IgG4-related autoimmune disease.⁶ Our patient showed a concomitant involvement of both pituitary and sphenoidal tissues, showing that hypophysitis by IgG4 should be in the differential diagnosis of masses in the sphenoid sinus.

The typical therapy for IgG4-related hypophysitis is undefined; however, glucocorticoids are recommended as a first-line therapy against IgG4-related disease.¹⁰ On the basis of treatment of autoimmune pancreatitis, an initial oral prednisolone dose of 0.6 mg/kg for 2 to 4 weeks is suggested, tapered by 5 mg every 1 to 2 weeks for 2 to 3 months to determine a maintenance dose (2.5 to 5 mg/d), which should be discontinued within 3 years.^{10,13}

Final Comments

IgG4-related hypophysitis should be considered in patients with pituitary insufficiency associated with sellar mass and/or thickened pituitary stalk. The presence of a mass in the sphenoidal sinus together with the thickening of the pituitary stalk could also suggest IgG4 hypophysitis. Furthermore, IgG4 serum measurement for early diagnosis of IgG4-related hypophysitis should be performed. Finally, a

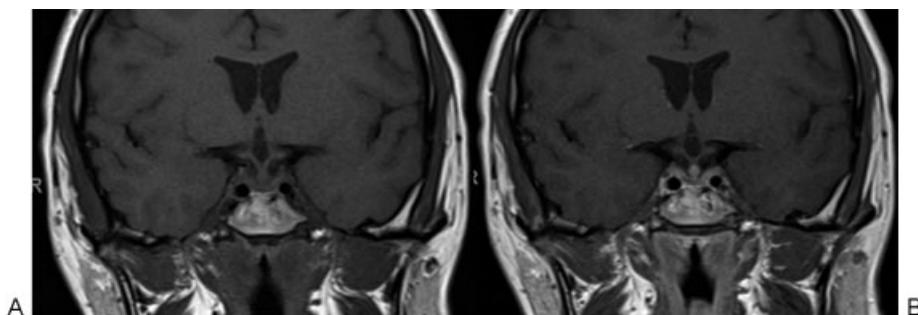

Fig. 1 Magnetic resonance imaging showing thickening of the stalk and presence of heterogeneous materials inside sphenoid sinus. (A) T1-weighted coronal image without gadolinium. (B) T1-weighted coronal image with gadolinium.

correct diagnosis is critical because it can spare the patient from a major surgery for a disease that responds well to glucocorticoids.

Acknowledgments

We thank Stefan Menon, director of ONE-I agency, for help with the images.

Declaration of Interest

Authors declare that there is no conflict of interest that could be perceived as prejudicing the impartiality of the research reported.

References

- Howlett TA, Levy MJ, Robertson IJ. How reliably can autoimmune hypophysitis be diagnosed without pituitary biopsy. *Clin Endocrinol (Oxf)* 2010;73(1):18–21
- Stone JH, Zen Y, Deshpande V. IgG4-related disease. *N Engl J Med* 2012;366(6):539–551
- Okazaki K, Umehara H. Are classification criteria for IgG4-RD now possible? The concept of IgG4-related disease and proposal of comprehensive diagnostic criteria in Japan. *Int J Rheumatol* 2012; 2012:357071
- van der Vliet HJ, Perenboom RM. Multiple pseudotumors in IgG4-associated multifocal systemic fibrosis. *Ann Intern Med* 2004; 141(11):896–897
- Wong S, Lam WY, Wong WK, Lee KC. Hypophysitis presented as inflammatory pseudotumor in immunoglobulin G4-related systemic disease. *Hum Pathol* 2007;38(11):1720–1723
- Leporati P, Landek-Salgado MA, Lupi I, Chiovato L, Caturegli P. IgG4-related hypophysitis: a new addition to the hypophysitis spectrum. *J Clin Endocrinol Metab* 2011;96(7):1971–1980
- Yamamoto M, Takahashi H, Ohara M, et al. A case of Mikulicz's disease (IgG4-related plasmacytic disease) complicated by autoimmune hypophysitis. *Scand J Rheumatol* 2006;35(5):410–411
- Tanabe T, Tsushima K, Yasuo M, et al. IgG4-associated multifocal systemic fibrosis complicating sclerosing sialadenitis, hypophysitis, and retroperitoneal fibrosis, but lacking pancreatic involvement. *Intern Med* 2006;45(21):1243–1247
- Isaka Y, Yoshioka K, Nishio M, et al. A case of IgG4-related multifocal fibrosclerosis complicated by central diabetes insipidus. *Endocr J* 2008;55(4):723–728
- Shimatsu A, Oki Y, Fujisawa I, Sano T. Pituitary and stalk lesions (infundibulo-hypophysitis) associated with immunoglobulin G4-related systemic disease: an emerging clinical entity. *Endocr J* 2009; 56(9):1033–1041
- Kotera N, Isogawa A, Uchida L, et al. [Case report: IgG4-related hypophysitis presenting with secondary adrenal insufficiency and central diabetes insipidus in a type 1 diabetes patient]. *Nippon Naika Gakkai Zasshi* 2011;100(4):1044–1047
- Hattori Y, Tahara S, Ishii Y, et al. A case of IgG4-related hypophysitis without pituitary insufficiency. *J Clin Endocrinol Metab* 2013; 98(5):1808–1811
- Kamisawa T, Funata N, Hayashi Y, et al. A new clinicopathological entity of IgG4-related autoimmune disease. *J Gastroenterol* 2003; 38(10):982–984
- Kotani T, Kato E, Hirai K, Kuma K, Ohtaki S. Immunoglobulin G subclasses of anti-thyroid peroxidase autoantibodies in human autoimmune thyroid diseases. *Endocrinol Jpn* 1986;33(4):505–510
- Hamano H, Kawa S, Horiuchi A, et al. High serum IgG4 concentrations in patients with sclerosing pancreatitis. *N Engl J Med* 2001;344(10):732–738
- Umehara H, Okazaki K, Masaki Y, et al; Research Program for Intractable Disease by Ministry of Health, Labor and Welfare (MHLW) Japan G4 team. A novel clinical entity, IgG4-related disease (IgG4RD): general concept and details. *Mod Rheumatol* 2012;22(1): 1–14
- Landek-Salgado MA, Leporati P, Lupi I, Geis A, Caturegli P. Growth hormone and proopiomelanocortin are targeted by autoantibodies in a patient with biopsy-proven IgG4-related hypophysitis. *Pituitary* 2012;15(3):412–419