

Microcystic reticular schwannoma of the colon

Peripheral nerve sheath tumors (PNST) form the third commonest group of mesenchymal tumors within the gastrointestinal tract. They occur with a frequency of approximately 5%, which compares with 50% for gastrointestinal stromal tumors (GIST) and 30% for smooth-muscle neoplasms [1]. In 2008, Liegl et al. described 10 cases of microcystic reticular schwannoma as a distinct variant with predilection for visceral sites [2]. Herein, we present two additional tumors that were detected upon screening colonoscopy in asymptomatic patients.

Tumor A occurred within the sigmoid colon of a 70-year-old woman. The lesion, which measured 0.7 cm at largest diameter, presented as a well circumscribed, yet nonencapsulated submucosal growth with deep muscular extension; it was removed by surgical resection (● Fig. 1 a, b). Tumor B, which measured 1.3 cm at largest diameter, presented as a pedunculated lesion within the sigmoid colon of a 70-year-old man and was removed by snare polypectomy. This lesion was mainly located in the submucosa but extended into the mucosa causing entrapment of non-neoplastic crypts (● Fig. 2 a, b).

Upon histology, a characteristic reticular microcystic growth pattern with intersecting strands of spindle cells arranged around islands of myxoid or collagenous/hyalinized stroma was observed in both tumors. Tumor A, however, had additional areas indistinguishable from conventional schwannoma. Both tumors showed strong nuclear and cytoplasmic immunoreactivity for S-100 protein (● Fig. 2 c), but were negative for smooth muscle actin, desmin, CD34, and CD117 (KIT).

Microcystic reticular schwannoma represents a newly recognized benign variant of PNST predominantly affecting the gastrointestinal tract, which has to be differentiated from other mesenchymal tumors, such as GIST or smooth-muscle neoplasms [3]. Including our two cases, 15 tumors have been reported to date [1,2,4], six of which arose from the colorectum, three from the small bowel, and one from the stomach, respectively. Polypoid lesions are sufficiently treated by endoscopic resection, whereas local surgical excision is the treatment of choice for intramural tumors.

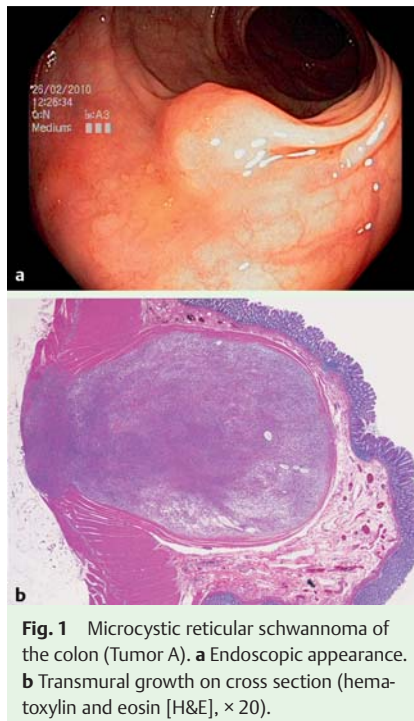

Fig. 1 Microcystic reticular schwannoma of the colon (Tumor A). **a** Endoscopic appearance. **b** Transmural growth on cross section (hematoxylin and eosin [H&E], × 20).

Competing interests: None

Endoscopy_UCTN_Code_CCL_1AD_2AC

J. Kienemund¹, B. Liegl¹, F. Siebert², M. Jagoditsch³, E. Spuller¹, C. Langner¹

¹ Institute of Pathology, Medical University of Graz, Graz, Austria

² Department of Internal Medicine, Hospital of Barmherzige Brüder, St. Veit/Glan, Austria

³ Department of Surgery, Hospital of Barmherzige Brüder, St. Veit/Glan, Austria

References

- 1 Agaimy A, Märkl B, Kitz J et al. Peripheral nerve sheath tumors of the gastrointestinal tract: a multicenter study of 58 patients including MF1-associated gastric schwannoma and unusual morphologic variants. *Virchows Arch* 2010; 456: 411–422
- 2 Liegl B, Bennet MW, Fletcher CDM. Microcystic/reticular schwannoma: a distinct variant with predilection for visceral locations. *Am J Surg Pathol* 2008; 32: 1080–1087
- 3 Abraham SC. Distinguishing gastrointestinal stromal tumors from their mimics: an update. *Adv Anat Pathol* 2007; 14: 178–188
- 4 Lee SM, Goldblum J, Kyoung-Mee K. Microcystic/reticular schwannoma in the colon. *Pathology* 2009; 41: 595–596

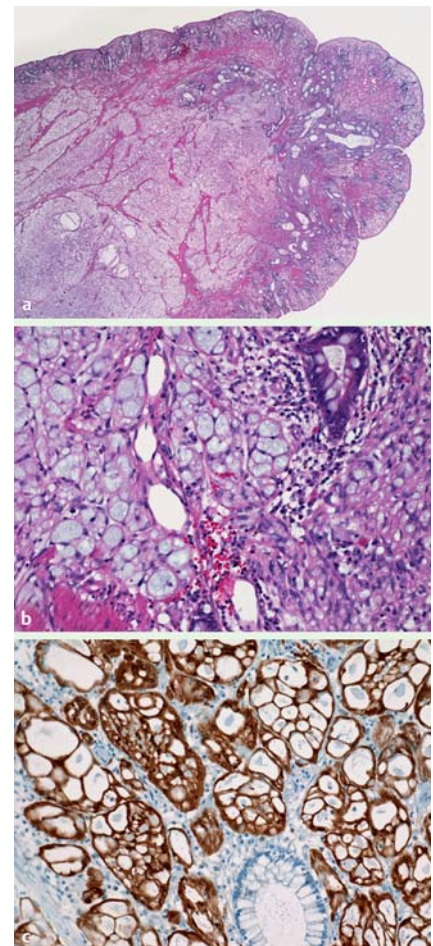

Fig. 2 The tip of a pedunculated polyp of the colon (Tumor B). **a** There is both sub- and intramucosal proliferation of the mesenchymal tumor (H&E × 100). **b** Characteristic microcystic reticular morphology on high magnification (H&E × 400). **c** Diffuse immunoreactivity of neoplastic cells for S-100 protein (× 400).

Bibliography

DOI 10.1055/s-0030-1255606

Endoscopy 2010; 42: E247

© Georg Thieme Verlag KG Stuttgart · New York · ISSN 0013-726X

Corresponding author

C. Langner, MD

Institute of Pathology/Medical University of Graz
Auenbruggerplatz 25
A-8036 Graz
Austria

Fax: +43-316-3853432

cord.langner@medunigraz.at