Available online at [www.sciencedirect.com](http://www.sciencedirect.com)

SciVerse ScienceDirect

journal homepage: [www.elsevier.com/locate/ijnt](http://www.elsevier.com/locate/ijnt)

## Case Report

# Inflicted head injury in a child masquerading as child abuse

Amit Agrawal\*

Professor of Neurosurgery, Department of Neurosurgery, MM Institute of Medical Sciences & Research, Maharishi Markandeshwar University, Mullana, Ambala 133203, Haryana, India

### ARTICLE INFO

#### Article history:

Received 23 November 2012

Accepted 29 November 2012

Available online 5 December 2012

#### Keywords:

Non-accidental head injuries

Head injury

Inflicted head injury

Child abuse

### ABSTRACT

In low- and middle-income countries childhood injuries and violence becoming a significant and growing cause of child death and disability and in spite of its significance, the issue of childhood injuries and violence has been only minimally addressed. We present an unusual case of head injury in a child where the child was hit by her fellow colleague, and the lesions were masquerading the injuries of child abuse. Although it was difficult to find out the exact motive, probably it was an act of non-deliberate injury. However an early onset of delinquency can increase the risk of later serious, violent, and chronic offending, hence further research is needed specifically on juvenile violence.

Copyright © 2012, Neurotrauma Society of India. All rights reserved.

## 1. Introduction

In low- and middle-income countries childhood injuries and violence becoming a significant and growing cause of child death and disability and in spite of its significance, the issue of childhood injuries and violence has been only minimally addressed.<sup>1</sup> We present an unusual case of head injury in a child where the child was hit by her fellow colleague, and the lesions were masquerading the injuries of child abuse.

## 2. Case report

A four year female child was brought to the casualty by her grandparents with the history of head injury (initially the details of incident including mode of injury were not known). She was unconscious since she was found at the

scene of incident. She had multiple episodes of vomiting and 2 episodes of generalized tonic-clonic seizures. On examination her general and systemic examination was unremarkable. Neurologically she was unconscious (Glasgow coma scale – 7/15, E1V1M5). She was moving all four limbs equally and there was no facial asymmetry. Pupils were bilateral equal and reacting to light. Fundus was normal. There was no evidence of retinal hemorrhages. Local examination revealed scalp swelling involving both parietal and temporal regions, bilateral black and bluish discoloration over both the mastoids (Battle's sign-left more than right) (Fig. 1). Computerized tomography (CT scan) brain showed biparietal linear, undisplaced fracture running in the coronal plane (almost in midpart of the head) with thin acute interhemispheric subdural hematoma (Fig. 2). The child recovered with conservative management. In view of multiple and unusual injuries, a diagnosis of child abuse was

\* Tel.: +91 7206423180 (mobile).

E-mail addresses: [dramitagrawal@gmail.com](mailto:dramitagrawal@gmail.com), [dramit\\_in@yahoo.com](mailto:dramit_in@yahoo.com).

0973-0508/\$ – see front matter Copyright © 2012, Neurotrauma Society of India. All rights reserved.

<http://dx.doi.org/10.1016/j.ijnt.2012.11.011>



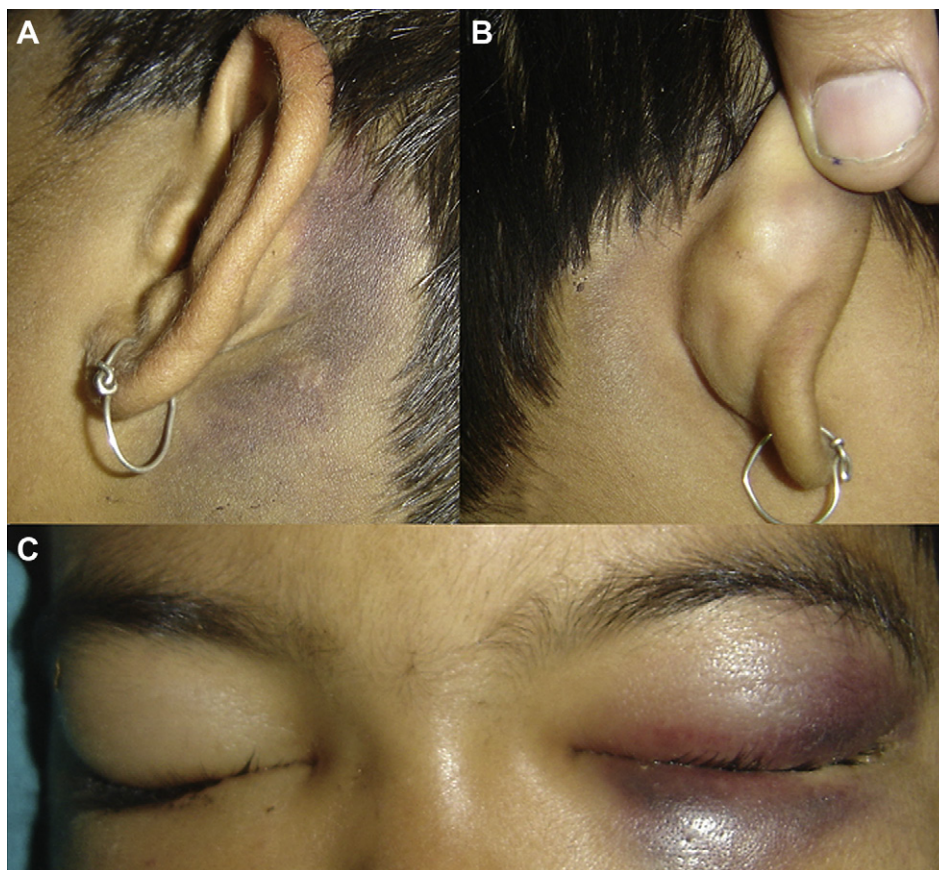

**Fig. 1 – Clinical photograph showing bluish discoloration over the mastoid processes (A and B) and bilateral black eye (C).**

suspected. However when the child regained consciousness (after three weeks of injury), she admitted that she was hit by her fellow colleague.

### 3. Discussion

Inflicted head injuries in younger children can account for a substantial portion of serious injuries leading to pediatric hospital admissions.<sup>2,3</sup> It has been widely explained in the literature that short falls (<4 feet) do not cause serious injuries in children (except epidural hematoma, which commonly occurs after short falls)<sup>4-6</sup> also the simple skull fractures are commoner than complex skull fractures in accidental falls.<sup>5,7</sup> More serious injuries like acute subdural hematomas and subarachnoid hemorrhages are seldom seen.<sup>5,7</sup> When there is presence of severe head injury and a constellation of findings including subdural hematoma, subarachnoid hemorrhage, retinal hemorrhages, and associated cutaneous, skeletal, and visceral injuries with no history or with a history of short falls than a diagnosis of inflicted head injury than accidental injury is to be suspected.<sup>2,5,7-9</sup> Although, the most common mechanisms of accidental head injury (a linear or translational impaction force) produce a linear skull fracture, extradural hematoma, localized subdural hematoma, or cortical contusion and falls from heights can produce higher impact forces

that can produce depressed or comminuted skull fracture, subarachnoid hemorrhage, or cortical contusions.<sup>10</sup> In our patient initially the history was not clear, the child sustained severe head injury and atypical location of the fracture line (to produce symmetrical biparietal coronal fracture either the child should fall vertically or to be hit by some object) made us to suspect the diagnosis of either child abuse or inflicted head injury. However the absence of other systemic injuries and absence of retinal hemorrhages was not favoring the diagnosis of child abuse as in literature it has been described that the finding of retinal hemorrhage is nearly diagnostic of child abuse.<sup>2,11</sup> Although Battle's sign is a classical clinical sign that has been held to be synonymous with fracture of the basal skull, rarely it can present in patients without head injury.<sup>12</sup> In present case presence of Battle's sign without fracture of the temporal bone can be explained by the fact that trickled blood from fractured biparietal bones and scalp hematoma would had lead to the bluish discoloration over the mastoids. Assault by a child resulting in a significant head injury was surprising. Although in literature, the topic of epidemiology of juvenile violence is discussed in only few studies,<sup>13</sup> it is recognized as a major public health problem with far reaching consequences not only on the child and the family but also on society.<sup>14</sup> Although it was difficult to find out the exact motive, probably it was an act of non-deliberate injury. However an early onset of delinquency (prior to age 13 years) can increase



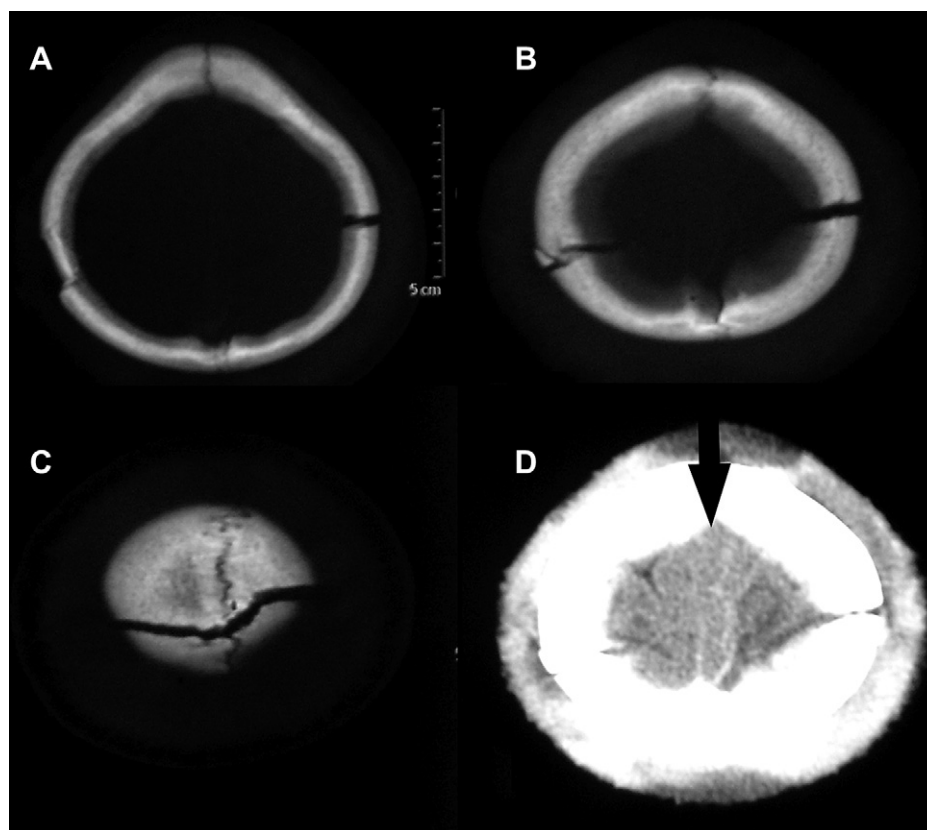

**Fig. 2 – CT scan brain with bone window showing non-displaced, linear, biparietal skull fracture (A–C) with thin acute interhemispheric subdural hematoma (arrow in D).**

the risk of later serious, violent, and chronic offending,<sup>15</sup> hence require further research specifically on juvenile violence.<sup>13</sup>

### Conflicts of interest

The author has none to declare.

### REFERENCES

- Mock C, Peden M, Hyder AA, Butchart A, Krug E. Child injuries and violence: the new challenge for child health. *Bull World Health Organ.* 2008;86(6):420.
- Reece RM, Sege R. Childhood head injuries accidental or inflicted? *Arch Pediatr Adolesc Med.* 2000;154:11–15.
- Bruce DA, Zimmerman RA. Shaken impact syndrome. *Pediatr Ann.* 1989;18:482–484, 486–489, 492–494.
- Barlow B, Neimirske M, Gandhi RP, Leblanc W. Ten years of experience with falls from a height in children. *J Pediatr Surg.* 1983;18:509–511.
- Chadwick DL, Chin S, Salerno C, Lansverk J, Kitchen L. Deaths from falls in childhood: how far is fatal? *J Trauma.* 1991;31:1353–1355.
- Musemeche CA, Barthel M, Cosentino C, Reynolds M. Pediatric falls from heights. *J Trauma.* 1991;31:1347–1349.
- Duhaime AC, Alario AJ, Lewander WJ, et al. Head injury in very young children: mechanisms, injury types, and ophthalmologic findings in 100 hospitalized patients younger than 2 years of age. *Pediatrics.* 1992;90(2 Pt 1):179–185.
- Hymel KP, Rumack CM, Hay TC, Strain JD, Jenny C. Comparison of intracranial computed tomographic (CT) findings in pediatric abusive and accidental head trauma. *Pediatr Radiol.* 1997;27:743–747.
- Zimmerman RA, Bilaniuk LT, Bruce D, Schut L, Uzzell B, Goldberg HI. Interhemispheric acute subdural hematoma: a computed tomographic manifestation of child abuse by shaking. *Neuroradiology.* 1978;16:39–40.
- Chan KH, Yue CP, Mann KS. The risk of intracranial complications in pediatric head injury. Results of multivariate analysis. *Childs Nerv Syst.* 1990;6:27–29.
- Bechtel K, Stoessel K, Leventhal JM, et al. Characteristics that distinguish accidental from abusive injury in hospitalized young children with head trauma. *Pediatrics.* 2004;114(1):165–168.
- Ackland GL, O’Beirne J, Platts AR, Ward SC. False-positive presentation of Battle’s sign during hepatic encephalopathy. *Neurocrit Care.* 2008;9(2):253–255.
- Farrington DP, Loeber R. Epidemiology of juvenile violence. *Child Adolesc Psychiatr Clin N Am.* 2000;9(4):733–748.
- O’Shaughnessy RJ. Clinical aspects of forensic assessment of juvenile offenders. *Psychiatr Clin North Am.* 1992;15(3):721–735.
- Loeber R, Farrington DP. Young children who commit crime: epidemiology, developmental origins, risk factors, early interventions, and policy implications. *Dev Psychopathol.* 2000;12(4):737–762.